

## The reversed-flow medio-distal fasciocutaneous island thigh flap: anatomic basis and clinical applications

F.T. Ballmer<sup>1</sup> and A.C. Masquelet<sup>2</sup>

<sup>1</sup> Department of Orthopaedic Surgery, University of Berne, Inselspital, CH-3010 Berne, Switzerland

<sup>2</sup> Service de Chirurgie Orthopédique et Réparatrice, Hôpital Avicenne, 125, route de Stalingrad, F-93000 Bobigny, France

**Summary:** A new fasciocutaneous reversed-flow island flap of the thigh is presented which is independent of the presence of perfused blood vessels below the level of the knee joint-line. The pedicle, which is supplied by the proximal genicular anastomotic network, consists of the osteoarticular branch (OAB) and concomitant veins of the descending genicular artery. Based on cadaver dissections the OAB arose in 23/30 specimens (77%) together with the saphenous artery (SA). In 2/30 specimens (7%) the OAB originated directly from the superficial femoral artery and in 1/30 specimens (3%) the OAB was absent. The OAB gave off one to three cutaneous branches to the overlying skin in 26/30 specimens (87%). We were able to elevate a flap on the osteoarticular branch alone in 57%. Additional length could be added to the pedicle in 33% by including the most proximal part of the saphenous artery together with its first cutaneous branch. Thus, in 90% of the dissections a reversed-flow island flap could be raised which reached the proximal half of the

leg, the knee and the most distal part of the thigh. We report our early clinical experience.

### **Le lambeau fascio-cutané médio-distal de la cuisse à flux inversé. Bases anatomiques et applications cliniques**

**Résumé :** Un nouveau lambeau fascio-cutané en îlot de la cuisse à flux inversé est présenté, dont la caractéristique est d'être indépendant de la présence de vaisseaux sanguins perfusés au-dessous du niveau de l'interligne articulaire du genou. Le pédicule est constitué par le réseau anastomotique proximal du genou centré sur le rameau ostéo-articulaire (ROA) de l'artère descendante du genou (ADG) et ses veines satellites. Ce ROA a été étudié sur des dissections cadavériques, il naissait 23 fois sur 30 (77%) d'un tronc commun avec l'artère saphène (AS), dans 2 cas sur 30 (7%) il naissait directement de l'artère fémorale superficielle, et dans 1 cas sur 30 (3%) il était absent. Le ROA abandonnait 1 à 3 branches cutanées aux téguments adjacents sur 26 des 30 spécimens (87%). Il fut possible de lever un lambeau centré sur le ROA seul dans 57% des cas. Il est possible d'allonger le pédicule en

incluant la partie la plus proximale de l'artère saphène et sa première branche cutanée dans 33 % des cas. En recourant ou non à cet artifice, sur 90% des dissections, il aurait été possible de lever un lambeau en îlot à flux inversé qui aurait atteint la partie proximale de la jambe, le genou et la partie la plus distale de la cuisse. Nos premiers cas cliniques sont présentés.

**Key words:** Fascio-cutaneous flap — Lower limb — Descending genicular artery — Osteoarticular branch

Soft tissue coverage of defects around the knee remains a reconstructive challenge. Muscular or fasciocutaneous flaps from the calf are not always available, particularly if there has been previous trauma, utilization, or in through-knee and especially below-knee amputations. Various procedures for these difficult situations, including the distally based vastus lateralis muscle flap [13], the vastus medialis muscle as a rotation flap [2] or as advancement flap [15], the popliteo-posterior thigh fasciocutaneous island flap [12], the lower posterolateral thigh flap [9], cross-leg flaps [3] and free flaps [7] have been described to accomplish this end. Other options are the reversed-flow saphenous

island flap [16], the saphenous postero-medial cutaneous island thigh flap and the saphenous superomedial cutaneous island leg flap [5], the medial septocutaneous island thigh flap [4], the sartorius myocutaneous island flap [14], the reversed flow saphenous island flap based on the medial inferior genicular a. [17], and the adipofascial flap based on the saphenous a. [10]. Inspired by a previous report by Hertel and Masquelet [6], describing a reversed-flow medial knee osteoperiosteal flap, we present an anatomic study and clinical experience of a new skin flap for closure of soft tissue defects around the knee and proximal half of the leg. This flap is a fasciocutaneous island flap and is harvested from the medial aspect of the lower half of the thigh. It is supplied by reversed-flow in the osteoarticular branch of the descending genicular a., thus being independent of the presence of perfused blood vessels below the level of the knee joint-line.

## Material and methods

The anatomic study was carried out on 15 fresh cadavers (30 dissections) of both sexes, and the ages ranged from the fifth to the ninth decade. Both legs were injected with colored neoprene latex via the femoral a., and dissections were carried out after 2 days. Technical details of the dissection are described in the section. "Flap design and operative procedure". The vascular anatomy of the descending genicular a. (DGA) was studied with emphasis on the different combinations of its branches (the osteoarticular branch (OAB), the saphenous a. (SA) and the muscular branch (MB)). Special attention was given to the presence of cutaneous branches arising from the OAB and to anastomoses of the latter with the arterial anastomotic circle of the knee. The genicular anastomoses are formed by the medial and lateral superior genicular, medial and lateral inferior genicular, middle genicular, anterior and posterior tibial recurrent, descending branch of the lateral circumflex femoral and circumflex fibular aa. [8, 18].

The following data were recorded:

a) the distances between the medial joint-line of the knee and the origins of the DGA, OAB, SA and MB,

b) the diameter at their origin of the DGA, OAB, SA and MB,

c) the length of the DGA before its division,

d) the number and diameter at their origins of the cutaneous branches of the OAB,

e) the distance between the medial joint-line of the knee and the origin of the cutaneous branches of the OAB,

f) the pedicle lengths of two different vascular patterns (ie OAB alone and OAB + SA).

Clinical experience includes two patients with soft tissue defects around the knee.

## Results

### Anatomic study

#### Descending genicular a. (DGA)

The distal superficial femoral a. (SFA) or the proximal popliteal a. gave off three vascular axes: the OAB, the SA and the MB, each accompanied by two venae comitantes. When two or three of the above mentioned arteries arose from a common trunk, the latter was called the DGA [6]. In 27/30 specimens (90%) a DGA was found. The DGA arose from the SFA at an average of 14 cm (range 18.5 – 11.5 cm) above the medial joint line. Its average diameter at its origin measured 2.0 mm (range 1.5 – 2.6 mm). Within 1.6 cm of its origin (range 0.2 – 3.5 cm) it divided into its branches. The combinations of vessels forming the DGA and their frequency are listed in Table 1.

#### Osteoarticular branch (OAB)

The OAB arose in 23/30 specimens (77%) together with the SA (OAB + SA + MB and OAB + SA). In 2/30 specimens (7%) the OAB originated directly from the SFA. In 1/30 (3%) the OAB was absent. The OAB arose at an average of 12 cm (range 10 – 18 cm) above the medial joint-line. Its mean diameter at its point of origin was 1.3 mm (range 0.6 – 2.0 mm). The OAB ran in a distal direction on the posterior surface of the medial intermuscular septum alongside the adductor magnus tendon. In 16/30

**Table 1.** Combinations of vessels forming the descending genicular a. (DGA) and their frequency (OAB = osteoarticular branch, SA = saphenous a., MB = muscular branch)

|               |             |
|---------------|-------------|
| OAB + SA + MB | 11/30 (37%) |
| OAB + SA      | 12/30 (40%) |
| OAB + MB      | 4/30 (13%)  |
| No DGA        | 3/30 (10%)  |

**Table 2.** Numbers of cutaneous branches arising from the OAB per dissected specimen (<sup>a</sup> including one specimen lacking an OAB)

| No. of cutaneous branches | No. of specimens        |
|---------------------------|-------------------------|
| 3                         | 2/30 (7%)               |
| 2                         | 9/30 (30%)              |
| 1                         | 15/30 (50%)             |
| 0                         | 4/30 (13%) <sup>a</sup> |

specimens (53%) the OAB divided into a medial and a lateral branch after having reached the medial femoral condyle, and in the remaining cases it divided more proximally. The terminal vessels of the lateral branch, spreading over the medial femoral condyle, constantly anastomosed with the genicular anastomoses, ie the medial superior genicular a. and, in many cases, through a well-developed anterior anastomosis with the lateral superior genicular a. The medial branch of the OAB ran distally in front of the medial collateral ligament, crossing the joint line and anastomosing with the inferior genicular anastomoses, primarily with the medial inferior genicular a. The OAB gave off one to three cutaneous branches to the overlying skin in 26/30 specimens (87%). For numbers of cutaneous branches per dissected specimen see Table 2. The mean diameter of the cutaneous branches at their origin was 0.6 mm (range 0.2 – 0.9 mm). They arose between 3 and 14 cm above the medial joint-line. The cutaneous branches bifurcated into ascending and descending branches, which formed a vascular arcade with the next ascending branch.

#### Saphenous a. (SA)

The origin of the SA was at an average of 12.5 cm (range 9.5 – 19 cm) above the medial joint-line. Its mean diameter at its source was 1.2 mm (range 0.7 – 1.8 mm).

When originating in the adductor canal, it pierced the aponeurotic roof and came to lie in the loose fascial space bounded by the sartorius m. superficially, the adductor magnus tendon posteriorly, and the vastus medialis m. anterolaterally. It ran distally in this space, finally passing between the sartorius and gracilis mm. to reach the medial side of the leg. The SA gave constantly branches to the overlying skin and to the sartorius m.

#### *Muscular branch (MB)*

The MB was not part of the pedicle of the flap but data are listed because of its anatomic proximity. It arose at an average of 12 cm (range 7 – 18.5 cm) above the medial joint-line and entered the vastus medialis m. after an average distance of 0.5 cm. Its mean diameter at the origin was 1.4 mm (range 0.6 – 2.5 mm). Additional muscular branches to the vastus medialis m. may originate from the DGA, OAB or SFA.

#### *Venous drainage*

In general, the venae comitantes of the three arterial axes joined to form the descending genicular v. which unified with the superficial femoral v. The venae comitantes occasionally drained as two or three separate branches directly into the femoral v.

#### *Patterns and lengths of the pedicles*

Several factors determined the patterns and lengths of the pedicle: the localization of the origin of a reliable cutaneous branch from the OAB and the presence of a common trunk formed by the OAB and SA, as well as the very rare possibility of absence of the OAB.

A. The OAB was present and gave off a reliable cutaneous branch near its origin (Fig. 1). This pattern was encountered in 17/30 specimens (57%). With this pattern the presence of a common trunk (i.e. OAB + SA) is irrelevant, and the procedure is straightforward. After ligation of the OAB and its venae comitantes proximal to its cutaneous branch, a reversed-flow fasciocutaneous island flap could be raised tracing the vascular axis distally. This flap could be rotated on a



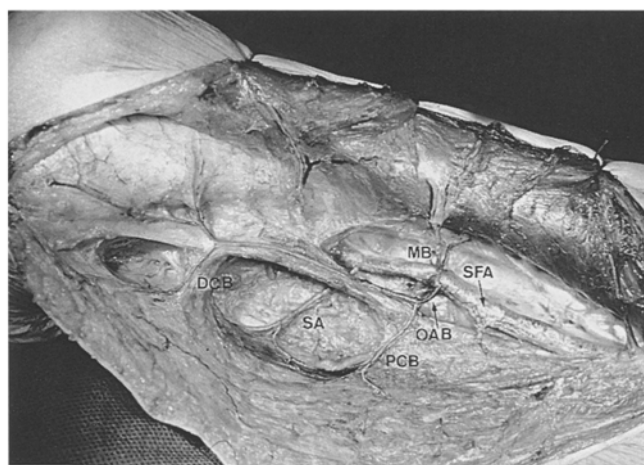

**Fig. 1** Medial view of right medio-distal thigh (on the right, proximal thigh; on the left, knee joint and proximal calf): The osteoarticular branch (OAB) gives off a good proximal (PCB) and distal cutaneous branch (DCB). A reversed-flow island flap can be raised after ligation of the OAB proximal to the proximal cutaneous branch. The saphenous a. (SA) and muscular branch (MB) arise directly from the superficial femoral a. (SFA)



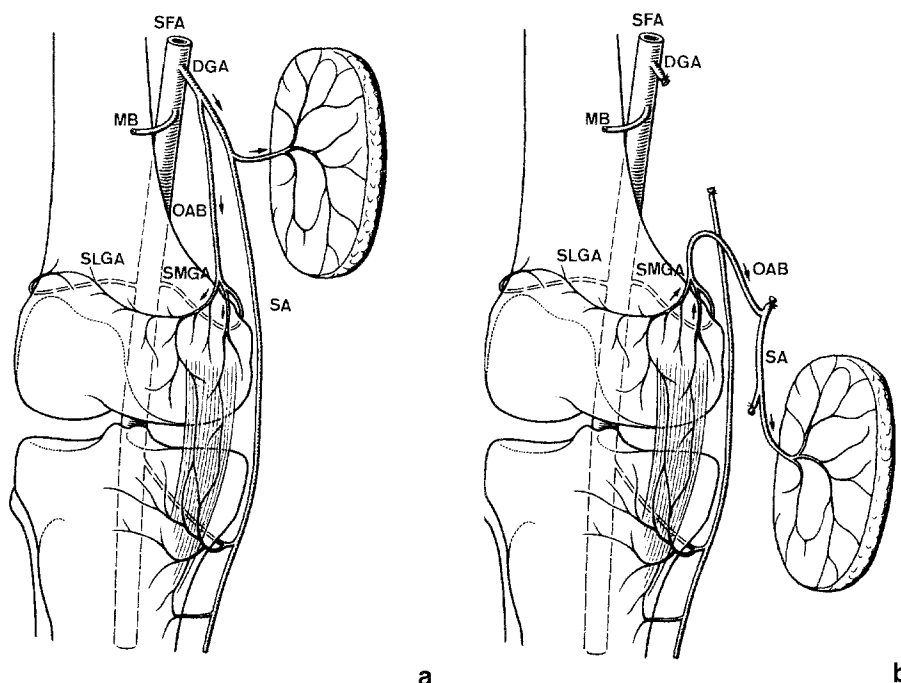

**Fig. 2a, b**

**a** The OAB gives off no cutaneous branch but arises from a common trunk (i.e. DGA) with the SA which constantly gives off cutaneous branches. Note the anastomoses of the OAB with the superomedial (SMGA) and superolateral genicular aa. (SLGA). **b** A reversed-flow island flap based on the OAB can be raised after ligation of the common trunk (i.e. DGA) and of the SA distal to its cutaneous branch. This pattern lengthens the pedicle.

pivotal point in the area of the internal femoral condyle, where the vessels anastomosed constantly with the genicular anastomoses. Both the arterial supply and the venous drainage were retrograde in this situation. The mean pedicle length was 14 cm (range 10 – 15.5 cm).

B. The OAB was present and gave off a distal cutaneous branch, or the cutaneous branch was absent (Fig. 2a), but the OAB arose from a common trunk (i.e. DGA) with the SA. The latter gave off constant cutaneous branches proximal to

the joint-line [4, 5]. This pattern was found in 10/30 specimens (33%). Note that the origin of a cutaneous branch from the OAB was regarded as distal when originating in the distal half of the distance between the origin of the OAB and the joint-line. The SA and its venae comitantes were ligated proximal to the junction with the OAB (i.e. DGA) and distal to the origin of the cutaneous branch (from the SA). A reversed-flow island flap could then be raised based on the OAB and SA with the constant cutaneous

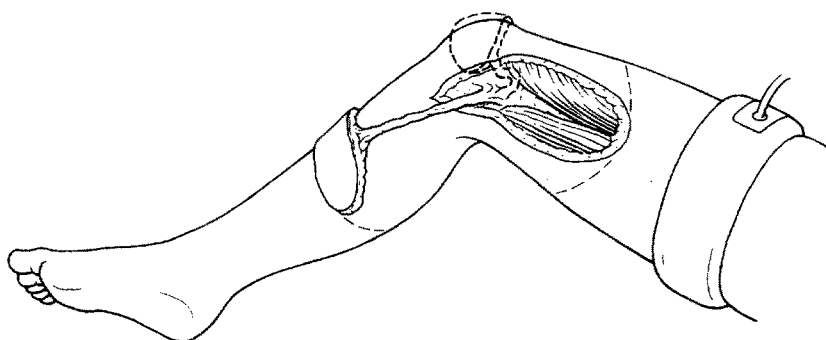

**Fig. 3**

Arc of rotation: the proximal half of the leg, the knee and the most distal part of the thigh can be reached

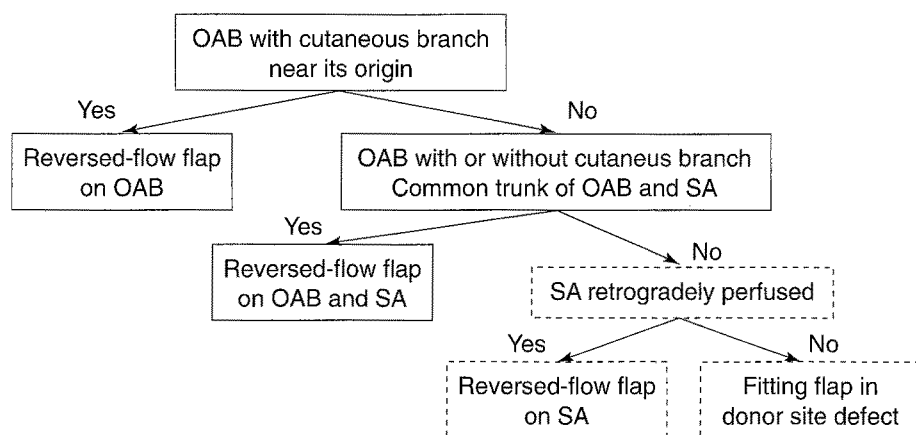

**Fig. 5**

Algorithm of intraoperative decision-making

branch of the latter (Fig. 2b). The arterial flow and venous drainage were retrograde in the OAB, and orthograde in the SA and in its cutaneous branch. Choosing the pivotal point again in the region of the internal femoral condyle, the arterial supply and venous drainage were the same as described above. The mean pedicle length was 17 cm (range 13.5 – 18 cm). Note that the mean pedicle length was 3 cm greater in this pattern, as the length of the SA from its origin to its cutaneous branch was added to the length of the OAB. With patterns A and B the proximal half of the leg could easily be reached by adding a flap size of at least 15 x 5 cm. Furthermore, the arc of rotation of the flap allowed coverage of defects around the knee and the most distal part of the thigh (Fig. 3).

C. The OAB was present and gave off a distal cutaneous branch, or the cutaneous branch was absent but the OAB formed no common trunk with the SA. The possible presence of a common trunk formed by the OAB and MB was not helpful for adding extra length to the pedicle due to the anatomic course and shortness of the MB. Finally, very rarely the OAB was absent. One of the aforementioned patterns was found in 3/30 specimens (10%), and a flap could not be raised as described in section A or B. If a retrograde circulation of the saphenous a., fed by perforating branches of the posterior tibial a. and the medial inferior genicular a., was present, it was possible to switch to a reversed-flow saphenous island flap as a salvage procedure (Fig. 4) [4, 5, 16, 17].

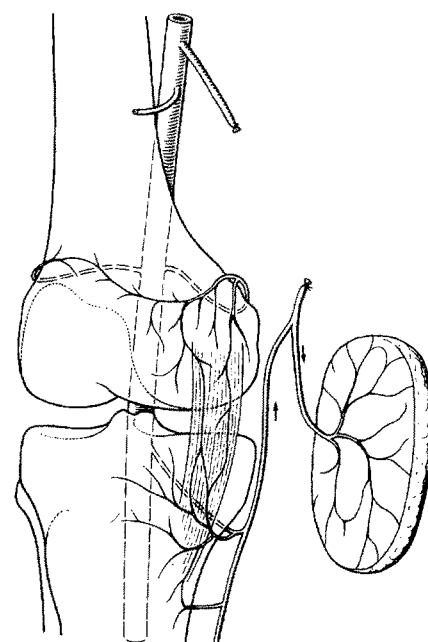

**Fig. 4**

Reversed-flow saphenous island flap as alternative which is only possible if the saphenous a. is retrogradely perfused

The algorithm of intraoperative decision-making is summarized in Fig. 5.

#### Flap design and operative procedure

The patient is supine with a wedge under the opposite buttock to expose the medial aspect of the thigh. Before applying the tourniquet, the flap is outlined over the lower medial aspect of the thigh. The pivotal point is located approximately over the palpable insertion of the adductor magnus tendon. Elevation of the flap should include the aponeurosis of the vastus medialis m. and is carried out from the anterior incision, identifying any and all cutaneous branches and their origin. Careful elevation of the vastus medialis m. in a distal to proximal direction exposes the OAB, which lies just posterior to the medial intermuscular septum. Following the OAB proximally to its origin, the pattern of the DGA can be determined. Depending on the anatomy and the desired length of the pedicle, one of the above-described possible pedicle types chosen. It is very important to protect the venae comitantes by leaving an adjacent strip of the medial intermuscular septum. After complete dissection of the pedicle, the skin layer is raised by com-



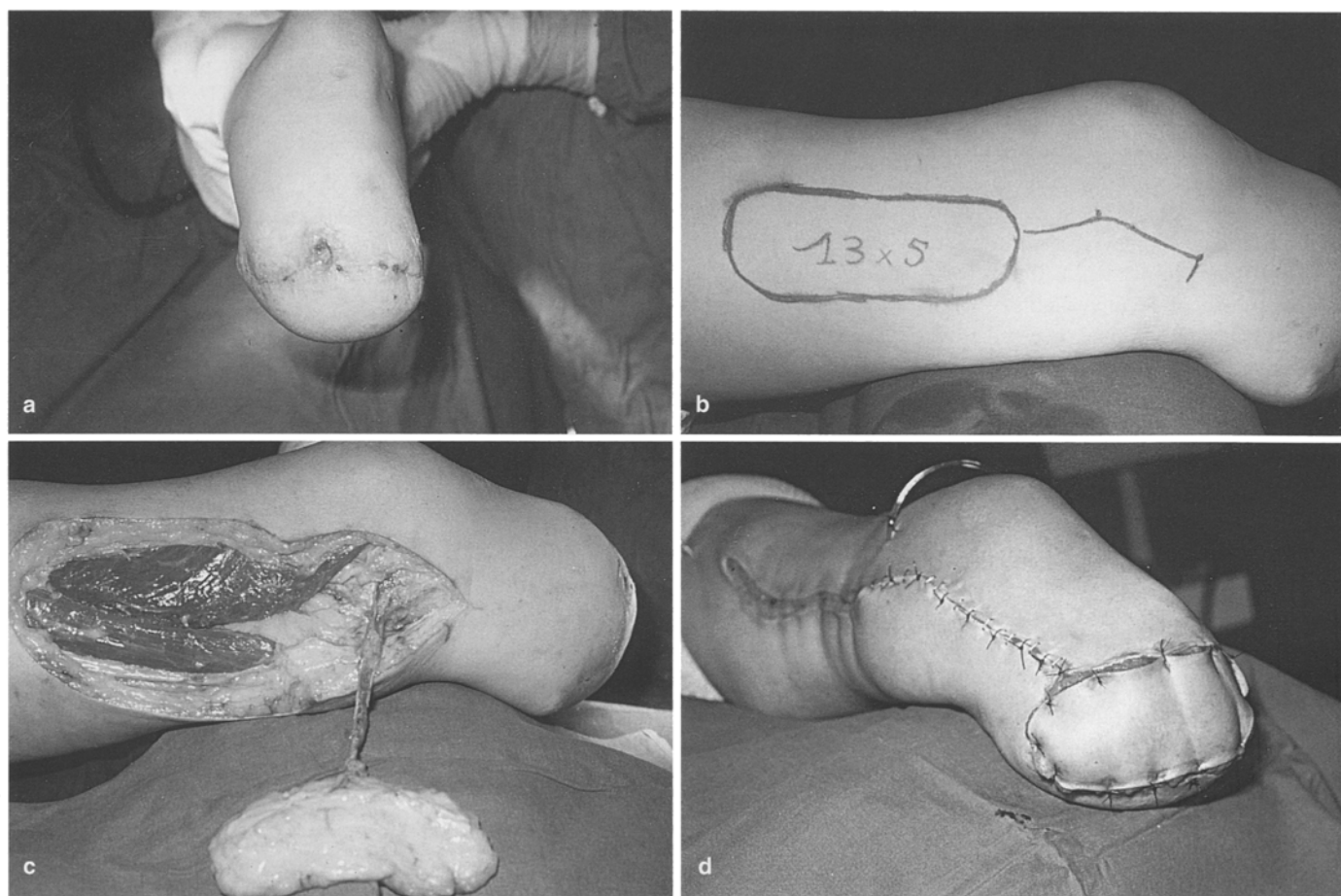

**Fig. 6a-d**

**a** Left below-knee amputation stump with a chronic pressure sore of the scar. **b** Outline of a 13 x 5 cm island flap on the medial thigh. **c** After elevation of the fasciocutaneous flap the anastomoses of the OAB with the vascular network on the medial femoral condyle are visible. **d** After generous excision of the scar the stump was covered and the donor side defect primarily closed

pleting the incision of the dorsal half. The donor defect is closed directly, if the skin layer does not exceed 6-7 cm in width. The length and the flexibility of the pedicle allow rotation of the flap in various planes to perfectly fit in a defect.

#### *Clinical applications*

##### *Case 1*

A chronic pressure sore of the scar in a patient with a traumatic below-knee amputation was present (Fig. 6a). A 13 x 5 cm reversed-flow fasciocutaneous island flap from the medio-distal thigh (Fig. 6b) was elevated, and the pedicle, consisting of the OAB and concomitant veins, was dissected distally to the anastomoses in the area of the medial femo-

ral condyle (Fig. 6c). Generous excision of the unstable scar and vulnerable skin of the stump was performed (Fig. 6d). The defect of the stump was covered by rotating the flap in the frontal and axial planes. The donor site defect was closed directly. The transferred flap was well perfused. The postoperative course was uneventful, with complete flap survival.

##### *Case 2*

This patient had a patellar fracture which was approached through a longitudinal incision for open reduction and internal fixation. Postoperatively, skin necrosis developed with eventual exposure of the patella and the implants. After debridement the prepatellar defect was covered with the flap described in this article.

#### **Discussion**

Reversed-flow island flaps can be transferred from a proximal to a distal part of the extremity. Harvested from the thigh, they are thus useful to cover defects around the knee and the proximal half of the leg. To the best of our knowledge, the saphenous island flap by Torii [16], based on the original description by Acland [1], the saphenous posteromedial cutaneous island thigh flap and the saphenous superomedial cutaneous island leg flap [5], the medial septocutaneous island thigh flap [4], the sartorius myocutaneous island flap [14], the reversed-flow saphenous island flap based on the medial inferior genicular a. [17], and the adipofascial flap of the lower leg based on the saphenous a. [10] are the only reversed-flow

fasciocutaneous island flaps of this anatomic region. All these flaps are supplied by a retrograde circulation through anastomoses of the saphenous a. with the perforating branches of the posterior tibial and medial inferior genicular aa. After previous trauma these perforators may be damaged or even absent, as in through-knee amputation. Therefore these flaps may all be unavailable.

In this article another reversed-flow fasciocutaneous island thigh flap is added to the armamentarium of the reconstructive surgeon. In contrast, this flap is supplied by reversed-flow in the osteoarticular branch of the descending genicular a. As the osteoarticular branch anastomoses with the proximal genicular anastomotic network, ie mainly the medial superior genicular a., the presence of perfused blood vessels below the level of the knee joint-line is not a prerequisite. The slender and relatively long vascular pedicle allows rotation of the flap in different planes to perfectly fit in the defect.

Most of our anatomic data on the arteries forming the DGA are in good correspondence with the literature [4, 6]. Only the incidence of an independent origin of these vessels from the femoral a. was found to be slightly higher by Bertelli [4]. The frequency of cutaneous branches originating from the OAB in our dissections is consistent with the data published by Martin [11], who found in 31/36 specimens (86%) cutaneous branches from the OAB. Therefore it is theoretically possible to raise a flap on the OAB alone in more than 80% of cases. But to raise the longest possible pedicle we have chosen a vascular axis formed by the OAB and SA in 33% of our specimens. In 10% of our dissections it was not possible to raise a flap based on the OAB, or OAB and SA. Provided that the saphenous a. is retrogradely perfused by the perforating branches of the posterior tibial and medial inferior genicular aa., a reversed-flow saphenous island flap may be elevated under these circumstances (Fig. 4) [4, 5, 16, 17]. However, it must be remembered that the flap presented in this study and based on the OAB or OAB and SA is not dependent on perfused blood vessels below the level of the joint-line of the knee.

Other methods for closure of defects around the knee, if flaps below the knee are unavailable, have been described. The distally based vastus lateralis muscle flap [13] is bulky and delayed skin grafting due to superficial muscular necrosis has been observed by the authors. The vastus medialis m. as a rotation flap [2] covers only defects in the upper part of the knee and the vastus medialis myocutaneous/myocutaneous-tendinous advancement flap [15] is useful only for small defects. If muscle flaps are used one should consider the degree of functional loss. The popliteo-posterior island [12] and posterolateral thigh flaps [9] are similar fasciocutaneous flaps, but require the lateral or prone position, which may be a disadvantage in anterior soft tissue defects. Free tissue transfer [7] is complicated, less economical and requires microsurgical expertise. The cross-leg flap [3] is a multi-stage procedure and the lower extremities are immobilized in an uncomfortable position over an extended time.

## Conclusion

We believe that the reversed-flow fasciocutaneous island flap raised on the OAB, or on the OAB and SA, has some advantages and will be a valuable addition to the armamentarium of procedures for coverage of soft-tissue defects around the knee and proximal half of the leg, when muscular or fasciocutaneous flaps from the calf are not otherwise available.

**Acknowledgments** This work was supported by a grant from the Swiss Orthopaedic Society (SGO), by the Department of Orthopaedic Surgery, Inselspital, University of Berne (Switzerland) and by the Laboratory of Anatomy, René Descartes University, Paris (France).

## References

1. Acland RD, Schusterman M, Godina M, Eder E, Taylor GI, Carlisle I (1981) The saphenous neurovascular free flap. *Plast Reconstr Surg* 67: 763-774
2. Arnold PG, Prunes-Carrillo F (1981) Vastus medialis muscle flap for functional closure of the exposed knee Joint. *Plast Reconstr Surg* 68: 69-72
3. Barclay TL, Sharpe DT, Chisholm EM (1983) Cross-leg fasciocutaneous flaps. *Plast Reconstr Surg* 72: 843-846
4. Bertelli JA (1992) The medial septumcutaneous island thigh flap (25.10.91). *Surg Radiol Anat* 14: 191-192
5. Bertelli JA (1992) The saphenous postero-medial cutaneous island thigh flap and the saphenous supero-medial cutaneous island leg flap (25.10.91). *Surg Radiol Anat* 14: 187-189
6. Hertel R, Masquelet AC (1989) The reversed-flow medial knee osteoperiosteal flap for skeletal reconstruction of the leg. Description and anatomical basis. *Surg Radiol Anat* 11:257-262
7. Kasabian AK, Colen SR, Shaw WW, Pachter HL (1991) The role of microvascular free flaps in salvaging below-knee amputation stumps: A Review of 22 Cases. *J Trauma* 31: 495-501
8. Kirschner MH, Menck J, Hofmann GO (1996) Anatomic bases of a vascularized allogenic knee joint transplantation: arterial blood supply of the human knee joint. *Surg Radiol Anat* 18: 263-269
9. Laitung JKG (1989) The lower posterolateral thigh flap. *Br J Plast Surg* 42: 133-139
10. Lin SD, Lai CS, Chiu YT, Lin TM, Chou CK (1996) Adipofascial flap of the lower leg based on the saphenous artery. *Br J Plast Surg* 49: 390-395
11. Martin D, Bitonti-Grillo C, De Biscop J, Schott H, Mondie JM, Baudet J, Peri G (1991) Mandibular reconstruction using a free vascularised osteocutaneous flap from the internal condyle of the femur. *Br J Plast Surg* 42: 397-402
12. Maruyama Y, Iwahira Y (1989) Popliteo-posterior thigh fasciocutaneous island flap for closure around the knee. *Br J Plast Surg* 42: 140-143
13. Swartz WM, Ramasastry SS, McGill JR, Noonan JD (1987) Distally Based Vastus Lateralis Muscle Flap for Coverage of Wounds About the Knee. *Plast Reconstr Surg* 80: 255-263
14. Tang ML, Liu XY, Ren JW, Zhang DC, Li RS, Wen YM, Ge BF (1993) The sartorius myocutaneous island flap. *Surg Radiol Anat* 15: 259-263
15. Tobin GR (1985) Vastus Medialis Myocutaneous and myocutaneous-tendinous composite flaps. *Plast Reconstr Surg* 75: 677-684
16. Torii S, Hayashi Y, Hasegawa M, Sugiura S (1989) Reversed-flow saphenous island flap in the patient with below-knee amputation. *Br J Plast Surg* 42: 517-520
17. Tsai CC, Lin SD, Lai CS, Chou CK, Lin TM (1995) Reconstruction of the upper Leg and knee with a reversed flow saphenous island flap based on the medial inferior genicular artery. *Ann Plast Surg* 35: 480-484
18. Williams PL, Warwick R, Dyson M, Bannister LH (1989) Gray's anatomy. Churchill Livingstone, Edinburgh London Melbourne New York

Received February 23, 1998 / Accepted in final form July 7, 1998