SYMPOSIUM: FEMOROACETABULAR IMPINGEMENT: CURRENT STATUS OF DIAGNOSIS

AND TREATMENT

The Concept of Femoroacetabular Impingement

Current Status and Future Perspectives

Michael Leunig MD, Paul E. Beaulé MD, Reinhold Ganz MD

Published online: 10 December 2008

© The Association of Bone and Joint Surgeons 2008

Abstract Femoroacetabular impingement (FAI) is a recently proposed mechanism causing abnormal contact stresses and potential joint damage around the hip. In the majority of cases, a bony deformity or spatial malorientation of the femoral head or head/neck junction, acetabulum, or both cause FAI. Supraphysiologic motion or high impact might cause FAI even with very mild bony alterations. FAI became of interest to the medical field when (1) evidence began to emerge suggesting that FAI may initiate osteoarthritis of the hip and when (2) adolescents and active adults with groin pain and imaging evidence of FAI were successfully treated addressing the causes of FAI. With an increased recognition and acceptance of FAI as a damage mechanism of the hip, defined standards of assessment and treatment need to be developed and established to provide high accuracy and precision in diagnosis. Early recognition of FAI followed by subsequent behavioral modification

Each author certifies that he or she has no commercial associations (eg, consultancies, stock ownership, equity interest, patent/licensing arrangements, etc) that might pose a conflict of interest in connection with the submitted article.

M. Leunig (⊠)

Hip Service, Schulthess Clinic, Lengghalde 2, 8008 Zurich,

Switzerland

e-mail: Michael.leunig@kws.ch

M. Leunig

University of Berne, Bern, Switzerland

R. Ganz

Department of Orthopaedic Surgery Inselspital, University of Berne, Bern, Switzerland

P. E. Beaulé

Adult Reconstruction, Ottawa Hospital, University of Ottawa, Ottawa, Canada



(profession, sports, etc) or even surgery may reduce the rate of OA due to FAI.

Introduction

Femoroacetabular impingement (FAI) is not a disease per se but rather a pathomechanical process by which the human hip can fail. A variety of abnormalities of the bony acetabulum and/or femur combined with terminal and/or rigorous hip motion can lead to repetitive collisions that damage the soft tissue structures (labrum and/or cartilage) at the acetabular rim. Today, evidence has emerged suggesting that (1) FAI may instigate osteoarthritis (OA) of the hip and (2) adolescents and active adults with groin pain might be successfully treated by addressing FAI.

More than a century ago, hip damage due to a femoroacetabular conflict (impingement) was anecdotally reported in orthopaedic textbooks and publications as sequelae of childhood disease, mainly slipped capital femoral epiphysis (SCFE) [7, 24, 50]. The first Swiss impingement experience and the roots of the current FAI concept date back to the early 1990s with the recognition of impingement occurring after femoral neck fractures malunited in retrotorsion [17]. But it was not until the development of open surgical dislocation of the hip allowed direct observations [18] that the concept of FAI was introduced as a mechanical cause of OA. The originality and distinction of the FAI concept by Ganz et al. [20] compared to previous work by Solomon and Schnitzler [47], Harris [22], Murray [42], and Stulberg et al. [48], referring OA secondary to grossly visible deformities (acetabular dysplasia, femoral pistol grip, or head tilt), is that subtle, often unrecognized developmental alterations and spatial malorientation of the hip in the absence of overt childhood disease might instigate OA [19].

In FAI articular damage initially occurs by either point or regional loading of the femoral neck against the acetabular rim (Fig. 1A-B). The site of hip damage is similar to the acetabular rim damage in hip dysplasia; however, the failure mechanisms are almost the opposite. In hip dysplasia, the unstable femoral head migrates and subluxates in regions of the least coverage of the femoral head (Fig. 2A-B) while in FAI, the femoral head remains wellcentered, but the free arc of hip motion is limited by either an acetabulum that is functionally excessive (deep or maloriented causing "pincer" FAI) or a malshaped proximal femur (insufficient head/neck offset, nonspherical head causing "cam" FAI), or a combination of the two (Fig. 2 C-D). The damage patterns of pincer and cam FAI differ substantially when one of these two types exists as an isolated deformity, with pincer FAI being more localized at the labrum and cam FAI taking place at the cartilage with outside-in abrasion and/or delamination. Extremes of hip motion [9] and variations in the tissue quality of the labral/chondral junction might contribute to an enhanced vulnerability at the anterosuperior rim [38]; however, the main damage mechanism is FAI caused by the bony

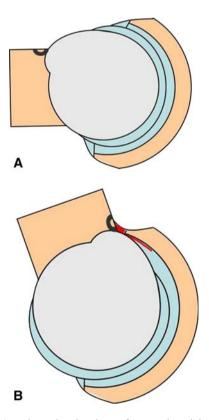

Fig. 1A–B A schematic drawing of a socket joint simulates combined FAI in (**A**) extension and (**B**) flexion. Pincer FAI (acetabular overcoverage) leads to deformation and fatiguing primarily at the labrum (red labrum) with visible indentation groove at the femoral neck. Cam FAI (femoral head asphericity) leads to shear forces primarily at the adjacent cartilage with disconnection from the subchondral bone (red line within cartilage).

abnormalities. Central parts of the joint and the femoral head are only involved in the development of more advanced hip degeneration (OA) or in pincer FAI.

This brief overview will describe the etiology of FAI, its diagnosis, and its treatment.

Etiology of FAI

Although childhood diseases such as Perthes disease, SCFE, hip dysplasia, and bladder extrophy are associated with an increased incidence in pincer- and cam-type FAI [19], the etiology of most FAI-causing abnormalities has not been identified. Acetabular protrusion leading to global pincer FAI might be caused by metabolic or inflammatory disease, although for some no such explanation can be postulated. For acetabular retroversion (focal pincer FAI), representing a posterior opening of the acetabulum [29, 30] rather than a deficiency of the posterior acetabular wall [21], the etiology is even less understood. For most cam FAI, the etiology of the proximal femoral malformation or malorientation is also unclear. While sequelae of childhood disease, in particular SCFE, were initially considered and still are etiological factors, the majority of patients with cam FAI do not show orientational growth plate abnormalities, which suggests a different developmental etiology [34, 46]. Physeal stresses (trauma, rigorous sports, etc) during development (extrinsic factors) and genetics (intrinsic factors) represent potential sources for the development of proximal femoral abnormalities. Finally, there are a substantial number of posttraumatic (acetabular dysplasia [12], femoral retrotorsion [17]) and iatrogenic deformities (femoral varus osteotomy, retroversion after pelvic osteotomy such as a Salter [11]) of the hip joint leading to FAI. Without appreciating the etiology of malformations leading to FAI, preventive measures will hardly become effective.

Diagnosis of FAI

Clinical

During the last decade, clinical tests and imaging methods facilitating the identification of morphologies at risk of causing FAI have been established. While symptoms of FAI-induced hip damage are quite variable, groin pain and a limited terminal hip motion are the clinical key symptoms and signs [4, 6, 13]. Various outcome instruments such as the nonarthritic hip score, WOMAC, or the hip outcome score have recently been either developed [8] or validated [37, 45] for their potential use in following the outcome of prearthritic hip disorders such as FAI. Owing to



Fig. 2A-D (A) Acetabular dysplasia with a short and steep acetabular roof and a femoral head that has become unstable, migrating laterally (arrow) out of the acetabular socket. (B) The technique of MR arthrography depicts the intraarticular damage to the labrum with adjacent ganglion formation (arrow) caused by secondary joint incongruity and overload. (C) Femoroacetabular impingement (cam-type) (arrow) with a centered femoral head. (D) Shown is a cam FAI-induced acetabular rim fracture (arrow) and cartilage damage under a resulting intraosseous ganglion formation.

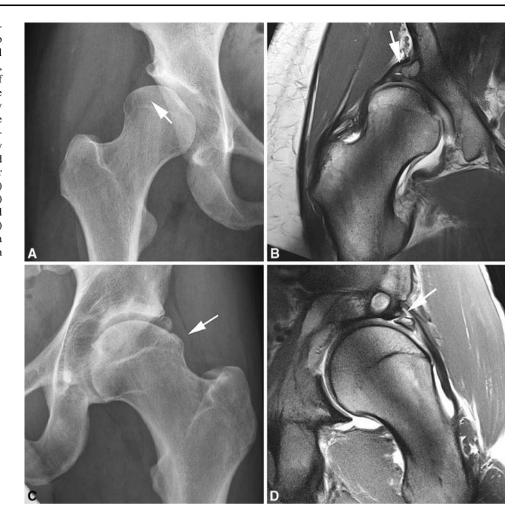

their ceiling effects, instruments used for assessing advanced OA such as the Merle d'Aubigne [39], Harris hip score [23], WOMAC [5], and many others (often designed for an older age group undergoing total hip replacement) do not capture the limitations of this young and active group of patients, often with high athletic levels and demands.

Radiographic/MR

Bony abnormalities causing FAI are sufficiently well-depicted on correctly imaged radiographs in two planes [40]. For evaluating acetabular version, an appropriate anteroposterior pelvic radiograph is needed since an AP of a hip alone does not allow the viewing of bony landmarks required to control for pelvic position (rotation and/or tilt). While the typical pistol grip deformity is usually visible on an AP pelvis view, the majority of nonspherical extensions of the head are located more anterior and are better visible with a cross-table lateral or a Dunn view [40]. Nonetheless, there are anterosuperiorly located sectorial abnormalities

that escape detection on conventional radiographs. Although computerized tomography has a high resolution for bony abnormalities and allows 3-D reconstruction of FAI [3], we believe it should be used cautiously for diagnosis as it requires a rather high dose of radiation. That said, the treatment of FAI by computer navigation might still require CT image acquisition. In contrast, high resolution MR arthrography of one hip with radial sequences has become an important imaging tool, in particular of labral abnormalities [2, 27, 31, 36, 43]. Low-resolution pelvic MR, the absence of gadolinium, or radial sequences alone do not provide any valuable information. Future developments introducing 3-Tesla scanners and dGEMRIC [10] have been proposed to add to the imaging quality of MR, in particular for cartilage lesions or capsular adhesions.

Treatment of FAI

Identifying the appropriate timing for surgical intervention in treating hip disease secondary to FAI is still evolving



and although physiotherapy and/or antiinflammatory therapy remain the first line of treatment of musculoskeletal injuries, its benefits in FAI are questionable. More importantly, delay in the surgical correction of symptomatic patients with these bony abnormalities may lead to disease progression to the point where joint preservation is no longer indicated. Therefore we believe clinically and radiographically diagnosed FAI requires correction of the underlying bony abnormality and that is possible by surgery only. Open hip dislocation has become the primary approach to FAI, with good to excellent short- to mid-term results around 70% to 80% [1, 4, 13, 28, 41, 49]. With an improved appreciation of FAI-causing morphologies, less invasive approaches such as arthroscopy have emerged [44]. Today, complex bony abnormalities including extraarticular impingement, major deformities, and global pincer FAI still seem to be more precisely treated by open techniques. The open technique additionally allows femoral osteotomies at the level of the head/neck (Fig. 3A–B) [35], base of the neck, or intertrochanteric region when these seem appropriate. Severe acetabular retroversion with

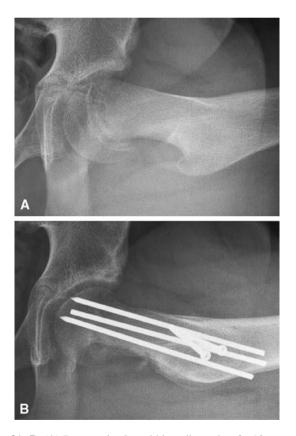

Fig. 3A–B (A) Preoperative lateral hip radiographs of a 13-year-old girl with a moderate acute-on-chronic SCFE of her left hip. Surgical treatment was by open hip dislocation, subcapital realignment and internal fixation (three fully threaded 3-mm K-wires for subcapital stabilization, two 3.5-mm screws for the greater trochanter). (**B**) One year later, the patient was asymptomatic with united subcapital osteotomy as evident from the lateral hip radiograph.

intact cartilage might even require an acetabular reorientation, a decision that needs to be based on the position of the posterior wall in relation to the center of rotation of the femoral head and on the quality of the cartilage in the superomedial area of the acetabulum. In contrast, minor structural deformities and cam FAI becomes a domain of all arthroscopic (Fig. 4A–C) or arthroscopically assisted mini open techniques. Mini open techniques without visualizing the cartilaginous surfaces are surely limited as the surgeon can obtain no information about the cartilage conditions.

Several recent studies confirm that treating labral abnormalities while neglecting the underlying bony pathology (FAI) is a major cause of treatment failures [25, 32]. This is due to the fact that most, if not all, labral abnormalities occur in the presence of structural deformities [31, 51]. Currently, the indications for labral refixation are still evolving but it currently appears that resecting the labrum from its bony attachment is to be avoided whenever possible [13]. To expose the acetabular rim for trimming bony overgrowth as well as providing an intact acetabular cartilage interface, the labrum should be taken down as a part of the approach and should be reattached. Considering its physiological role [14-16], the reattachment of the intact portion of the labrum [26] appears logical since an absent labrum might, similar to meniscectomy of the knee, lead to OA. Successful refixation requires a labral substance of sufficient quality and bony procedures to correct the FAI performed with high precision [13], and presumably allowing the labrum to regain its physiological function (sealing, pressure distribution). As labral refixation can only restore labral physiology if a procedure to restore offset has been correctly performed, poor results from labral refixation might result from suboptimal impingement treatment. Today the technique of labral refixation with arthroscopy is still difficult and laborious which is likely to be overcome with technical and instrument advancements.

Discussion

This paper summarizes the current status and future perspectives of femoroacetabular impingement (FAI) as a novel pathomechanical concept. With the increased clinical interest in FAI, the number of scientific publications on FAI has increased between 1999 and 2007 almost exponentially (Fig. 5). Some of the publications addressed the etiology, clinical and radiographic assessment, and even the treatment of FAI, but a substantial number of papers are reviews on FAI. While some information exists on OA secondary to grossly visible deformities (acetabular dysplasia, femoral pistol grip, or head tilt) [22, 42, 47, 48],



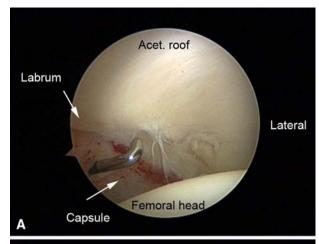

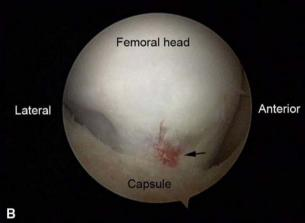

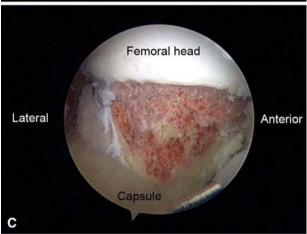

Fig. 4A–C Intraoperative photographs (hip arthroscopy) of a 34-year-old woman suffering from FAI due to mild femoral cam deformity and hypermobility. (**A**) The chondral/labral junction shows a small tear and fraying at the junction between labrum and cartilage and synovitis at the capsule and labrum as viewed from an anterior portal. (**B**) Performing peripheral hip arthroscopy, an insufficient femoral offset is present with a small area of central cartilage damage (arrow) treated by (**C**) femoral osteochondroplasty.

there is almost no information on the natural course of more subtle femoral or acetabular deformities as present in FAI disease. Currently, cross-sectional cohort studies are

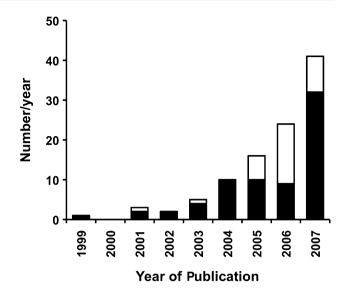

Fig. 5 The number of publications on FAI is almost exponentially increasing during the recent years. Note, however, the high number of review articles (white bars).

ongoing to determine the prevalence and familial clustering of FAI in the Swiss population (supported by the SNF National Research Program 53 grants 405340–104778 and 405340–117207). A followup study should reveal the association between the FAI morphotypes and joint degeneration and as such provide information on the natural course of FAI disease.

So far, the disease concept has been proposed mainly based on clinical findings reported from surgical hip dislocation, while mechanistic studies, in particular animal studies, supporting this disease concept are lacking. According to Koch's postulates on the pathogenesis of infectious diseases [33], experimentally created FAI morphologies (cam or pincer) should lead to similar acetabular rim damage observed in patients suffering from FAI. In addition to experimental and mechanistic research there is a need for the further effort in the development of clinical (clinical test devices, scores, etc) and radiographic (conventional radiographs, MR with dGEMRIC or 3 Tesla technology, etc) outcome instruments to allow the assessment of the natural course of FAI disease, as well as the impact of nonsurgical and surgical treatment (open and arthroscopic). Only with these investments, new information determining the significance of FAI disease and its potential treatment or even prophylaxis will become possible.

References

 Beaule PE, Le Duff MJ, Zaragoza E. Quality of life following femoral head-neck osteochondroplasty for femoroacetabular impingement. J Bone Joint Surg Am. 2007;89:773–779.



- Beaule PE, Zaragoza E, Copelan N. Magnetic resonance imaging with gadolinium arthrography to assess acetabular cartilage delamination. A report of four cases. J Bone Joint Surg Am. 2004;86:2294–2298.
- 3. Beaule PE, Zaragoza E, Motamedi K, Copelan N, Dorey FJ. Three-dimensional computed tomography of the hip in the assessment of femoroacetabular impingement. *J Orthop Res.* 2005;23:1286–1292.
- Beck M, Leunig M, Parvizi J, Boutier V, Wyss D, Ganz R. Anterior femoroacetabular impingement: part II. Midterm results of surgical treatment. Clin Orthop Relat Res. 2004;418:67–73.
- Bellamy N, Buchanan WW, Goldsmith CH, Campbell J, Stitt LW. Validation study of WOMAC: a health status instrument for measuring clinically important patient relevant outcomes to antirheumatic drug therapy in patients with osteoarthritis of the hip or knee. *J Rheumatol*. 1988;15:1833–1840.
- Burnett RS, Della Rocca GJ, Prather H, Curry M, Maloney WJ, Clohisy JC. Clinical presentation of patients with tears of the acetabular labrum. *J Bone Joint Surg Am.* 2006;88:1448–1457.
- 7. Carlioz H, Pous JG, Rey JC. Upper femoral epiphysiolysis [in French]. *Rev Chir Orthop Repar Appar Mot.* 1968;54:387–491.
- Christensen CP, Althausen PL, Mittleman MA, Lee JA, McCarthy JC. The nonarthritic hip score: reliable and validated. Clin Orthop Relat Res. 2003;406:75–83.
- Crawford MJ, Dy CJ, Alexander JW, Thompson M, Schroder SJ, Vega CE, Patel RV, Miller AR, McCarthy JC, Lowe WR, Noble PC. The 2007 Frank Stinchfield Award. The biomechanics of the hip labrum and the stability of the hip. *Clin Orthop Relat Res*. 2007;465:16–22.
- Cunningham T, Jessel R, Zurakowski D, Millis MB, Kim YJ. Delayed gadolinium-enhanced magnetic resonance imaging of cartilage to predict early failure of Bernese periacetabular osteotomy for hip dysplasia. J Bone Joint Surg Am. 2006;88:1540–1548.
- Dora C, Mascard E, Mladenov K, Seringe R. Retroversion of the acetabular dome after Salter and triple pelvic osteotomy for congenital dislocation of the hip. *J Pediatr Orthop B*. 2002;11:34–40.
- Dora C, Zurbach J, Hersche O, Ganz R. Pathomorphologic characteristics of posttraumatic acetabular dysplasia. *J Orthop Trauma*. 2000;14:483–489.
- Espinosa N, Rothenfluh DA, Beck M, Ganz R, Leunig M. Treatment of femoro-acetabular impingement: preliminary results of labral refixation. *J Bone Joint Surg Am.* 2006;88:925–935.
- Ferguson SJ, Bryant JT, Ganz R, Ito K. The acetabular labrum seal: a poroelastic finite element model. *Clin Biomech Bristol*, *Avon.* 2000;15:463–468.
- Ferguson SJ, Bryant JT, Ganz R, Ito K. The influence of the acetabular labrum on hip joint cartilage consolidation: a poroelastic finite element model. *J Biomech.* 2000;33:953–960.
- Ferguson SJ, Bryant JT, Ganz R, Ito K. An in vitro investigation of the acetabular labral seal in hip joint mechanics. *J Biomech*. 2003;36:171–178.
- Ganz R, Bamert P, Hausner P, Isler B, Vrevc F. Cervico-acetabular impingement after femoral neck fracture [in German]. *Unfallchirurg*. 1991;94:172–175.
- Ganz R, Gill TJ, Gautier E, Ganz K, Krugel N, Berlemann U. Surgical dislocation of the adult hip a technique with full access to the femoral head and acetabulum without the risk of avascular necrosis. J Bone Joint Surg Br. 2001;83:1119–1124.
- Ganz R, Leunig M, Leunig-Ganz K, Harris WH. The etiology of osteoarthritis of the hip: an integrated mechanical concept. *Clin Orthop Relat Res.* 2008;466:264–272.
- Ganz R, Parvizi J, Beck M, Leunig M, Notzli H, Siebenrock KA. Femoroacetabular impingement: a cause for osteoarthritis of the hip. Clin Orthop Relat Res. 2003;417:112–120.

- Giori NJ, Trousdale RT. Acetabular retroversion is associated with osteoarthritis of the hip. Clin Orthop Relat Res. 2003;417:263–269.
- 22. Harris WH. Etiology of osteoarthritis of the hip. Clin Orthop Relat Res. 1986;213:20–33.
- Harris WH, Krushell RJ, Galante JO. Results of cementless revisions of total hip arthroplasties using the Harris-Galante prosthesis. Clin Orthop Relat Res. 1988;235:120–126.
- 24. Herndon CH, Heymann CH, Bell DM. Treatment of slipped capital femoral epiphysis by epiphysiodesis and osteoplasty of the femoral neck. *J Bone Joint Surg Am.* 1963;45:999–1012.
- Heyworth BE, Shindle MK, Voos JE, Rudzki JR, Kelly BT. Radiologic and intraoperative findings in revision hip arthroscopy. Arthroscopy. 2007;23:1295–1302.
- Ito K, Leunig M, Ganz R. Histopathologic features of the acetabular labrum in femoroacetabular impingement. Clin Orthop Relat Res. 2004;429:262–271.
- 27. Ito K, Minka MA II, Leunig M, Werlen S, Ganz R. Femoro-acetabular impingement and the cam-effect. A MRI-based quantitative anatomical study of the femoral head-neck offset. *J Bone Joint Surg Br.* 2001;83:171–176.
- Jager M, Wild A, Westhoff B, Krauspe R. Femoroacetabular impingement caused by a femoral osseous head-neck bump deformity: clinical, radiological, and experimental results. *J Or*thop Sci. 2004;9:256–263.
- Jamali AA, Mladenov K, Meyer DC, Martinez A, Beck M, Ganz R, Leunig M. Anteroposterior pelvic radiographs to assess acetabular retroversion: high validity of the "cross-over-sign". J Orthop Res. 2007;25:758–765.
- Kalberer F, Sierra RJ, Madan SS, Ganz R, Leunig M. Ischial spine projection into the pelvis: a new sign for acetabular retroversion. *Clin Orthop Relat Res.* 2008;466:677–683.
- Kassarjian A, Yoon LS, Belzile E, Connolly SA, Millis MB, Palmer WE. Triad of MR arthrographic findings in patients with cam-type femoroacetabular impingement. *Radiology*. 2005;236: 588–592.
- Kim KC, Hwang DS, Lee CH, Kwon ST. Influence of femoroacetabular impingement on results of hip arthroscopy in patients with early osteoarthritis. *Clin Orthop Relat Res.* 2007;456:128– 132.
- 33. Koch R. Mitt Kaiser Gesundh. 1884;2:1-88.
- Leunig M, Beck M, Woo A, Dora C, Kerboull M, Ganz R. Acetabular rim degeneration: a constant finding in the aged hip. Clin Orthop Relat Res. 2003;413:201–207.
- Leunig M, Slongo T, Ganz R. Subcapital realignment in slipped capital femoral epiphysis: surgical hip dislocation and trimming of the stable trochanter to protect the perfusion of the epiphysis. *Instr Course Lect.* 2008;57:499–507.
- Leunig M, Werlen S, Ungersbock A, Ito K, Ganz R. Evaluation of the acetabular labrum by MR arthrography. *J Bone Joint Surg Br.* 1997;79:230–234.
- Martin RL, Kelly BT, Philippon MJ. Evidence of validity for the hip outcome score. Arthroscopy. 2006;22:1304–1311.
- McCarthy JC, Noble PC, Schuck MR, Wright J, Lee J. The Otto E. Aufranc Award: The role of labral lesions to development of early degenerative hip disease. *Clin Orthop Relat Res.* 2001; 393:25–37.
- Merle d'Aubigné R, Postel M. Functional results of hip arthroplasty with acrylic prosthesis. *J Bone Joint Surg Am.* 1954;36: 451–475.
- Meyer DC, Beck M, Ellis T, Ganz R, Leunig M. Comparison of six radiographic projections to assess femoral head/neck asphericity. Clin Orthop Relat Res. 2006;445:181–185.
- 41. Murphy S, Tannast M, Kim YJ, Buly R, Millis MB. Debridement of the adult hip for femoroacetabular impingement: indications



- and preliminary clinical results. Clin Orthop Relat Res. 2004;429:178–181.
- 42. Murray RO. The aetiology of primary osteoarthritis of the hip. *Br J Radiol.* 1965;38:810–824.
- Pfirrmann CW, Mengiardi B, Dora C, Kalberer F, Zanetti M, Hodler J. Cam and pincer femoroacetabular impingement: characteristic MR arthrographic findings in 50 patients. *Radiology*. 2006;240:778–785.
- Philippon MJ, Stubbs AJ, Schenker ML, Maxwell RB, Ganz R, Leunig M. Arthroscopic management of femoroacetabular impingement: osteoplasty technique and literature review. Am J Sports Med. 2007;35:1571–1580.
- 45. Rothenfluh DA, Reedwisch D, Müller U, Ganz R, Tennant A, Leunig M. Construct validity of a 12-item WOMAC for assessment of femoro-acetabular impingement and osteoarthritis of the hip. *Osteoarthritis Cartilage*. 2008;16:1032–1038.
- 46. Siebenrock KA, Wahab KH, Werlen S, Kalhor M, Leunig M, Ganz R. Abnormal extension of the femoral head epiphysis as a

- cause of cam impingement. Clin Orthop Relat Res. 2004;418: 54–60.
- Solomon L, Schitzler CM. Pathogenetic types of coxarthrosis and implications for treatment. Arch Orthop Trauma Surg. 1983;101:259–261.
- 48. Stulberg SD, Cordell LD, Harris WH, Ramsey PL, MacEwen GD. Unrecognized childhood hip disease: a major cause of idiopathic osteoarthritis of the hip. Paper presented at: The hip: Proceedings of the third open scientific meeting of the hip society, 1975.
- Tanzer M, Noiseux N. Osseous abnormalities and early osteoarthritis: the role of hip impingement. *Clin Orthop Relat Res*. 2004;429:170–177.
- Vulpius O, Stöffel A. Orthopädische Operationslehre. Stuttgart, Germany: F. Enke; 1913.
- 51. Wenger DE, Kendell KR, Miner MR, Trousdale RT. Acetabular labral tears rarely occur in the absence of bony abnormalities. *Clin Orthop Relat Res.* 2004;426:145–150.

