

Questioning the Value of Fluorodeoxyglucose Positron Emission Tomography for Residual Lesions After Chemotherapy for Metastatic Seminoma: Results of an International Global Germ Cell Cancer Group Registry

Richard Cathomas, Dirk Klingbiel, Brandon Bernard, Anja Lorch, Xavier Garcia del Muro, Franco Morelli, Ugo De Giorgi, Mikhail Fedyanin, Christoph Oing, Hege Sagstuen Haugnes, Marcus Hentrich, Christian Fankhauser, Silke Gillesen, and Jörg Beyer

Author affiliations and support information (if applicable) appear at the end of this article.

Published at jco.org on October 4, 2018.

Written on behalf of the Global Germ Cell Cancer Group. Affiliations of further contributors are listed in the Appendix (online only).

Corresponding author: Richard Cathomas, MD, Division of Oncology/Hematology, Kantonsspital Graubünden, CH-7000 Chur, Switzerland; e-mail: richard.cathomas@ksgr.ch.

© 2018 by American Society of Clinical Oncology

0732-183X/18/3634w-3381w/\$20.00

ABSTRACT

Purpose

Residual lesions after chemotherapy are frequent in metastatic seminoma. Watchful waiting is recommended for lesions < 3 cm as well as for fluorodeoxyglucose (FDG) positron emission tomography (PET)–negative lesions ≥ 3 cm. Information on the optimal management of PET-positive residual lesions ≥ 3 cm is lacking.

Patients and Methods

We retrospectively identified 90 patients with metastatic seminoma with PET-positive residual lesions after chemotherapy. Patients with elevated α -fetoprotein or nonseminomatous histology were excluded. We analyzed the post-PET management and its impact on relapse and survival and calculated the positive predictive value (PPV) for PET.

Results

Median follow-up time was 29 months (interquartile range [IQR], 10 to 62 months). Median diameter of the largest residual mass was 4.9 cm (range, 1.1 to 14 cm), with masses located in the retroperitoneum (77%), pelvis (16%), mediastinum (17%), and/or lung (3%). Median time from the last day of chemotherapy to PET was 6.9 weeks (IQR, 4.4 to 9.9 weeks). Post-PET management included repeated imaging in 51 patients (57%), resection in 26 patients (29%), biopsy in nine patients (10%) and radiotherapy in four patients (4%). Histology of the resected specimen was necrosis in 21 patients (81%) and vital seminoma in five patients (19%). No biopsy revealed vital seminoma. Relapse or progression occurred in 15 patients (17%) after a median of 3.7 months (IQR, 2.5 to 4.9 months) and was found in 11 (22%) of 51 patients on repeated imaging, in two (8%) of 26 patients after resection, and in two (22%) of nine patients after biopsy. All but one patient who experienced relapse were successfully treated with salvage therapy. The PPV for FDG-PET was 23%.

Conclusion

FDG-PET has a low PPV for vital tumor in residual lesions after chemotherapy in patients with metastatic seminoma. This cautions against clinical decisions based on PET positivity alone.

J Clin Oncol 36:3381-3387. © 2018 by American Society of Clinical Oncology

INTRODUCTION

More than 50% of all germ cell tumors are seminomas, and the majority of patients present with localized stage I disease at diagnosis. However, 20% to 30% of patients with seminoma will develop metastatic disease^{1,2} and be successfully treated with three to four cycles of cisplatin-based combination chemotherapy.^{3,4} Residual masses

after chemotherapy are frequent and can be found in up to 80% of men with advanced-stage disease.⁵⁻⁷ There is an ongoing controversy regarding the optimal postchemotherapy management of residual masses > 3 cm in diameter. In contrast to nonseminomatous germ cell tumors (nonseminomas), postchemotherapy residual masses in seminomas almost exclusively contain necrosis, especially if they are smaller than 3 cm. Positron emission tomography (PET) scans are

ASSOCIATED CONTENT



Appendix
DOI: <https://doi.org/10.1200/JCO.18.00210>



Data Supplements
DOI: <https://doi.org/10.1200/JCO.18.00210>

DOI: <https://doi.org/10.1200/JCO.18.00210>

not recommended for these patients. In patients with residual masses of ≥ 3 cm, viable cancer is occasionally found⁷⁻⁹ and may be identified by [¹⁸F]fluorodeoxy-D-glucose (FDG) PET scanning. The first prospective study investigating the use of PET in this situation demonstrated a negative predictive value of up to 96% and a positive predictive value (PPV) of 100%, but subsequent studies showed that the PPV was only 42%.^{10,11}

Currently, there is no undisputed strategy regarding how to manage patients with seminoma with PET-positive lesions after chemotherapy. Therefore, we decided to perform a retrospective data collection to analyze treatment patterns and outcomes of such patients.

PATIENTS AND METHODS

Centers collaborating within the Global Germ Cell Cancer Group were contacted to share data of patients with metastatic seminoma and PET-positive residual lesions after chemotherapy. Detailed information was collected anonymously using structured questionnaires, and the planned data analysis was predefined in a priori written protocol (Data Supplement). Approval of the local ethical committees was obtained before data collection.

The following items were included: patient characteristics at the time of starting chemotherapy for metastatic disease; chemotherapy regimen as well as any additional treatment modalities and the best response to it; time from last day of chemotherapy to first PET scan; detailed PET results as determined by the local investigator, including standardized uptake value (SUV) and visual interpretation of equivocal versus definite positivity; post-PET management decisions (repeated imaging *v* resection *v* biopsy *v* radiotherapy); outcome according to the post-PET management decisions (relapse, histology of resected specimen, or biopsy); and treatment of relapse and outcome. Relapse was defined as a significant increase in human chorionic gonadotropin (hCG) tumor marker or unequivocal progression in size of residual lesions or appearance of new lesions. Data were anonymized locally, transferred, and entered into a joint database hosted by the Swiss Working Group for Clinical Cancer Research in Bern, Switzerland.

Patients

The following inclusion criteria were applied: male sex, age 18 years or older, histologically confirmed pure seminoma, serum α -fetoprotein $< 2 \times$ the upper limit of normal at any time; curative-intent chemotherapy for stage IIB, IIC, or III disease; and residual masses with increased FDG uptake on PET imaging (according to local investigator) after completion of chemotherapy.

Patients were excluded if they had nonseminomatous histology or any other histology apart from seminoma, progressive disease at the time of first PET assessment (increasing hCG or unequivocal progression on imaging), or other malignant diseases. Patients with responses (partial response with $\geq 30\%$ size reduction and hCG negative) or with stable disease (tumor reduction $< 30\%$, no growth $\geq 20\%$, and hCG negative) as best response after chemotherapy were eligible. Patients with a response but persistently elevated lactate dehydrogenase were classified as having marker-positive partial remissions. Disease stage was reported according to the International Union Against Cancer classification.¹² For allocation into risk categories, the prognostic classification of the International Germ Cell Cancer Consensus Group was used.¹³

Statistical Analysis

The primary objectives were the management and outcomes (relapse or histologic finding of vital seminoma) of patients with a positive PET scan and the association between outcome and potential prognostic

factors. Secondary objectives were the time from the end of chemotherapy to the first PET scan, the histologies of resection specimens and biopsies, the treatment and outcomes of patients with relapses, and the calculation of the PPV of PET.

Follow-up was calculated from the day of the first PET to the date of last contact. Positive PET scans were rated as true positive if either viable tumor was detected histologically or relapse was diagnosed clinically during follow-up as defined by significantly increasing hCG tumor marker level or unequivocal progression on imaging; all other positive PET scans were rated as false positive. Continuous data were summarized using medians and ranges, categorical data were summarized using frequency counts and percentages, and time-to-event end points were determined using the Kaplan-Meier method using median and interquartile range (IQR). Fisher's exact test was used to check univariable associations between variables.

RESULTS

Data from 95 patients with metastatic seminoma and PET-positive postchemotherapy residual masses detected between March 2003 and September 2016 in 18 different centers or groups from nine different countries were identified. Five patients were excluded as a result of ineligibility, including PET negativity in three patients and clinically progressive disease at date of first PET in two patients. Therefore, 90 patients with a median follow-up time of 29 months (IQR, 10 to 62 months) were considered eligible according to protocol and included in the analysis (Fig 1).

Patient Characteristics

Detailed patient characteristics are listed in Table 1. The median size of the largest PET-positive residual mass was 4.9 cm (range, 1.1 to 14 cm). Only eight patients (9%) had a residual mass of < 3 cm. The clinical setting before PET was first-line treatment in 87 (97%) of 90 patients, including 80 patients with primary metastatic disease, three patients with relapses after adjuvant carboplatin, two patients with relapses on active surveillance, and one patient each with disease progression after adjuvant radiotherapy or after radiotherapy for stage IIB disease. In three patients (3%), the clinical setting was salvage treatment after prior chemotherapy of metastatic disease (one patient each with stage IIB, IIC, and III disease). Chemotherapy consisted of standard bleomycin, etoposide, and cisplatin (BEP) for three courses in 44 patients (49%); more intensive treatment with BEP for four courses in 21 patients (23%); BEP for three courses plus one course of etoposide and cisplatin in five patients (6%); standard etoposide and cisplatin for four courses in eight patients (9%); and other miscellaneous platinum-based combination regimens in 12 patients (13%).

Primary Management and Outcome

The management of PET-positive patients is shown in Figure 1. The majority of patients (51 of 90 patients; 57%) were observed with repeated imaging (including PET, computed tomography [CT], or ultrasound), and 11 (22%) of these 51 patients experienced a relapse. In 26 (29%) of 90 patients, the management consisted of surgical resection; two (8%) of these 26 patients experienced a relapse. Nine (10%) of 90 patients had a biopsy, and two (22%) of these nine patients experienced a relapse.

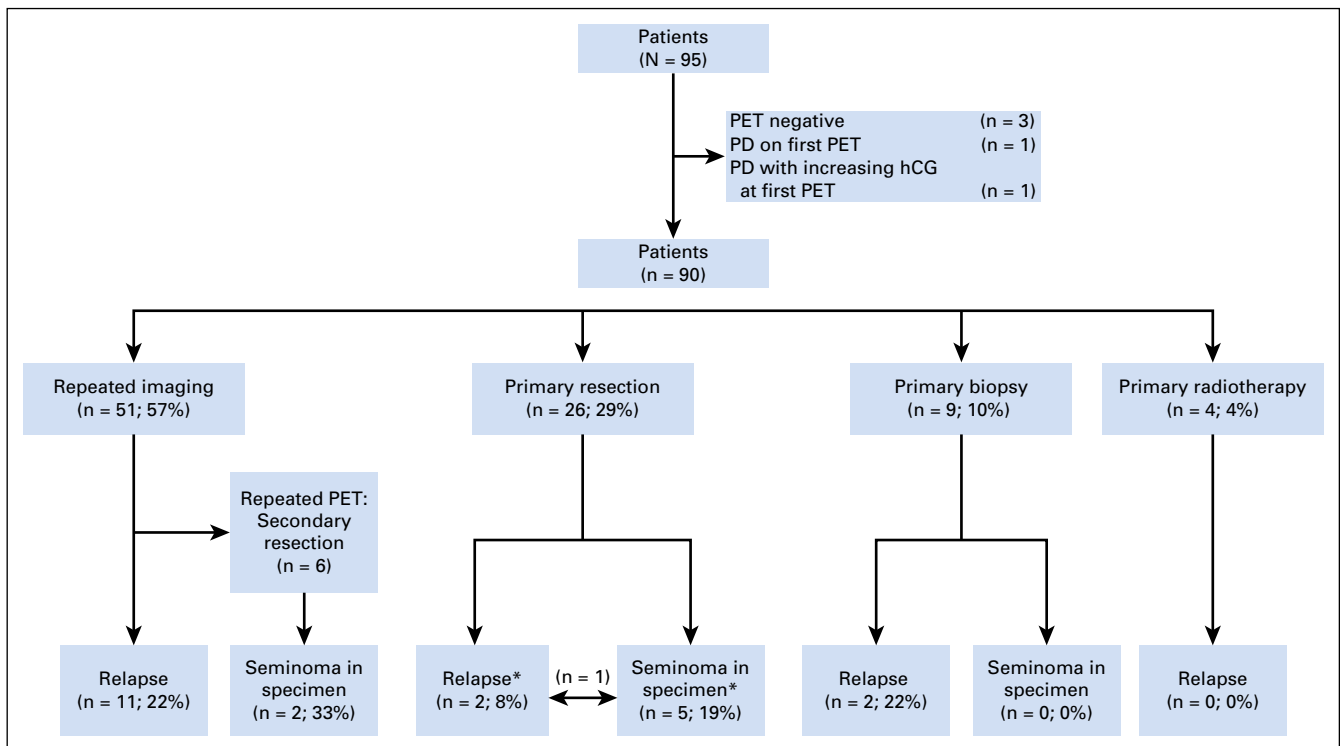

Fig 1. Overview of patients. (*) One patient with seminoma in the resected specimen had a later relapse and is included in both boxes. hCG, human chorionic gonadotropin; PD, progressive disease; PET, positron emission tomography.

Radiotherapy was performed in four (4%) of 90 patients, in whom no relapses occurred.

Repeated Imaging

Among the 51 patients with repeated imaging, overall 39 patients (76%) had a subsequent PET. The median time to next PET scan was 2.9 months. In six (15%) of 39 patients, the PET scan

became negative, and no relapses occurred in those six patients. Overall, 33 (85%) of 39 patients had a positive PET scan on repeated imaging. Resections were performed in six (18%) of these 33 patients, among whom two patients had seminoma in the resected specimens and no further relapses were observed. The remaining 27 patients (82%) were observed with repeated imaging, and seven of these patients (26%) experienced relapse. Therefore, even in the case of repeated positive PET scans, no relapse or vital seminoma was

Table 1. Patient Characteristics

Characteristic	All Patients (N = 90)	Patients Who Underwent Observation (n = 51)	Patients Who Underwent Resection (n = 26)
Median age, years (range)	41 (19-69)	40 (19-69)	43 (25-53)
Primary tumor, No. (%)			
Gonadal	67 (75)	36 (71)	20 (77)
Retroperitoneal	10 (11)	8 (16)	5 (19)
Mediastinal	12 (13)	7 (14)	1 (4)
IGCCCG risk group, No. (%)			
Good	80 (91)	46 (94)	23 (88)
Intermediate	8 (9)	3 (6)	3 (12)
Elevated LDH at diagnosis, No. (%)	64 (71)	37 (73)	21 (81)
Elevated hCG at diagnosis, No. (%)	54 (60)	33 (65)	14 (54)
Median size of largest residual mass, cm (range)	4.9 (1.1-14)	4.6 (1.1-13.1)	5.0 (2.3-14)
Site of residual mass, No. (%)			
Retroperitoneum	69 (77)	36 (71)	24 (92)
Pelvis	14 (16)	6 (12)	7 (27)
Mediastinum	15 (17)	11 (22)	1 (4)
Lung	3 (3)	2 (4)	0
Median time from last day of chemotherapy to first PET scan, weeks (IQR)	6.9 (4.4-9.9)	7.3 (5.0-10.6)	6.0 (3.9-8.4)

Abbreviations: hCG, human chorionic gonadotropin; IGCCCG, International Germ Cell Cancer Collaborative Group; IQR, interquartile range; LDH, lactate dehydrogenase; PET, positron emission tomography.

found in 24 (73%) of 33 patients. Another 12 (24%) of 51 patients had CT scans, of whom four patients (33%) experienced progression.

Surgical Resection

In total, 32 (36%) of 90 patients underwent resection of a PET-positive residual lesion; 26 (81%) of 32 patients underwent immediate resection after the first positive PET, and six (19%) of 32 patients underwent resection after a subsequent PET that demonstrated continued positivity. The majority of resections (29 of 32 resections; 91%) were performed in patients with masses in the retroperitoneum and/or pelvis, and only three resections were for masses in the mediastinum. Vital seminoma was found in five (19%) of 26 patients with immediate resection of PET-positive lesions and in two (33%) of six patients with a second positive PET scan. In 25 (78%) of 32 patients who underwent resection, only necrosis was found. One of the resected patients received two cycles of adjuvant cisplatin and etoposide chemotherapy, and two patients were treated with postoperative adjuvant radiotherapy to the resection site. Viable seminoma was found in the retroperitoneum or pelvis but not in the mediastinum. Two patients suffered a relapse at the resection site after immediate surgery of PET-positive lesions despite reported complete resections (one after resection of necrosis and one after resection of vital seminoma). Local investigators reported serious postoperative complications in six (19%) of 32 patients, including chylous ascites, pulmonary embolism, bilateral jugular deep vein thrombosis, retroperitoneal hematoma, adhesion with intestinal pseudo-obstruction, and retrograde ejaculation.

Biopsy

Biopsies for histologic assessment were obtained using core needle biopsies or open techniques (eg, mediastinoscopy). None of the nine biopsies from PET-positive residual masses revealed seminoma on histologic work-up. The following histologic results were found: sarcoidosis ($n = 2$), necrosis ($n = 2$), fibrosis ($n = 1$), abscess ($n = 1$), reactive lymphoid tissue ($n = 1$), desmoid tumor ($n = 1$), and schwannoma ($n = 1$). Two relapses occurred at biopsy sites. One relapse was identified after 67 days in a patient in whom the initial postchemotherapy biopsy had shown necrosis. The other relapse occurred in a PET-negative retroperitoneal residual mass 28 days after a biopsy had shown schwannoma at a PET-positive presacral lesion.

Radiotherapy

Only four patients had immediate radiotherapy of a residual PET-positive lesion without further diagnostic procedures. One patient had received high-dose chemotherapy and autologous stem-cell transplantation for relapsed seminoma and demonstrated a PET-positive residual lesion in the right iliac/inguinal area. The other three patients had retroperitoneal disease after BEP, including two patients with marker-negative PET-positive partial remissions and one patient with marker-negative PET-positive stable disease. None of the irradiated patients experienced a relapse.

Risk Factors for Relapse or Presence of Vital Seminoma and Outcome of Relapse

The risk of relapse or presence of vital seminoma in the resection specimen according to different clinical variables was

investigated in univariable analyses (Data Supplement), but no factor achieved statistical significance. Visual interpretation of FDG activity and response to prior chemotherapy revealed a trend ($P = .06$). To further elucidate the impact of visual PET interpretation, we analyzed the relapse rate for each primary management according to visual PET interpretation demonstrating no major imbalance between the groups (Data Supplement). Actual SUV results were available for 73 (81%) of 90 patients; patients with relapse had higher SUV values than patients without relapse (median SUV, 4.2 v 3.6, respectively; $P = .02$), but no cutoff value with an improved PPV could be defined.

Table 2 provides a summary of all 15 patients who experienced relapse. Relapses occurred within a maximum of 129 days after initial PET or resection or biopsy. Two of five patients with marker-positive partial remissions and four of eight patients with stable disease experienced a relapse or had vital seminoma in the resected specimen. Of note, relapses occurred at the site of residual masses in all patients; in three patients, additional metastatic sites were found. One patient died during salvage treatment from progressive disease, but all other patients were successfully treated with salvage therapy using conventional-dose chemotherapy in two patients and high-dose chemotherapy followed by autologous stem-cell transplantation in 12 (80%) of 15 patients.

At the time of last follow-up, 56 (62%) of 90 patients were reported to be in complete remission, 32 (36%) of 90 patients had residual but inactive disease, one patient was lost to follow-up, and one patient had died of progressive disease.

PPV of PET

The PPV of PET was calculated for all patients as well as for the following subgroups: equivocal or definite PET positivity on visual interpretation; PET performed within 6 weeks after last day of chemotherapy or later; SUV cutoff value of 4; and size of residual lesion cutoff of 3 cm. The results are listed in Table 3. The PPV for the entire patient population is low at 23%. None of the subgroups revealed meaningful improvement of PPV, with values of 29% for patients with definite PET positivity, 19% if PET was performed later than 6 weeks after the end of chemotherapy, 32% in case of SUV of ≥ 4 , and 22% if the residual lesion was ≥ 3 cm.

DISCUSSION

This report summarizes the results of the analysis of the largest cohort of patients with metastatic seminoma with PET-positive residual masses after chemotherapy. In contrast to previous smaller series with only a few PET-positive patients included (ranging from eight to 33 patients), our data could not confirm a favorable PPV of PET in this setting.^{10,11,14,15} We calculated a PPV of only 23% for a group of patients that consisted mainly of the target population with residual masses > 3 cm. Subgroup analyses using more stringent additional criteria, including unequivocal PET positivity, elevated SUV of ≥ 4 , PET scanning later than 6 weeks after the end of chemotherapy, and residual mass size of ≥ 3 cm, did not substantially improve the PPV; these analyses resulted in PPVs of only 29%, 32%, 19%, and 22%, respectively.

Table 2. Overview of All Patients Who Experienced Relapse

UPN	Immediate Postchemotherapy Management	Overall Best Response to First-Line Treatment	Size and Location of Residual Disease	Maximum SUV	Time to Relapse (weeks)	Diagnosis of relapse	Method of relapse	Location of Relapse	Management and Outcome	FU Since End of Salvage Treatment (months)
775	Resection (necrosis)	SD	14 cm, retroperit	2.9	17, after resection	CT	CT	Retroperit and new distant site	TIP + HDCT Outcome: CR	74
825	Resection (< 10% vital)	PRm positive (LDH)	4.2 cm, retroperit and pelvis	4.8	8, after resection	CT	CT	Retroperit and pelvis	TIP Outcome: CR	4
742	Biopsy (necrosis)	PRm negative	11 cm, retroperit	7.0	10, after biopsy	hCG increase	hCG increase	Retroperit and new lung	HDCT × 3 Outcome: death on PD	NA
773	Biopsy (schwannoma)	SD	4.8 cm, retroperit	4.1	4, after biopsy	hCG increase	hCG increase	Retroperit	1 × PEI + 3 × HDCT Outcome: CR	56
730	FU imaging	PRm negative	10.7 cm, retroperit	3.8	18, after first PET	PET	PET	Retroperit	4 × TIP Outcome: CR	53
737	FU imaging	PRm negative	6 cm, retroperit	NA	8, after first PET	PET	PET	Retroperit	1 × TI + 3 × HDCT; resection: necrosis Outcome: CR	34
745	FU imaging	PRm negative	2.2 cm, pelvis	NA	9, after first PET	CT	CT	Pelvis	3 × HDCT + RT Outcome: CR	12
772	FU imaging	PRm negative	3.5 cm, retroperit, lung, and mediastinum	4.2	13, after first PET	PET	PET	Retroperit, lung, and mediastinum	1 × PEI + 3 × HDCT; resection: necrosis Outcome: CR	17
800	FU imaging	PRm negative	7 cm, retroperit	8.4	3, after first PET	CT	CT	Retroperit	3 × PEI Outcome: residual but inactive	35
803	FU imaging	PRm negative	4.5 cm, retroperit	3.4	14, after first PET	PET	PET	Retroperit	TI-CE HDCT Outcome: residual but inactive	33
804	FU imaging	PRm negative	3 cm, retroperit, pelvis, and lung	9.2	5, after first PET	PET	PET	Lung	TI-CE HDCT Outcome: residual but inactive	25
805	FU imaging	PRm negative	3.5 cm, pelvis	3.3	17, after first PET	PET	PET	Pelvis	TI-CE HDCT Outcome: CR	31
806	FU imaging	PRm negative	12 cm, retroperit	9.0	7, after first PET	CT	CT	Retroperit	TI-CE HDCT Outcome: residual but inactive	21
807	FU imaging	PRm positive (LDH)	3.2 cm, mediastinal, supraclavicular	7.0	5, after first PET	CT	CT	Mediastinum and supraclavicular	TI-CE HDCT; resection: necrosis Outcome: CR	10
826	FU imaging	PRm negative	2.2 cm, retroperit	4.0	12, after first PET	PET	PET	Retroperit and new bone	TI-CE HDCT + RT Outcome: CR	54

Abbreviations: CR, complete remission; CT, computed tomography; FU, follow-up; hCG, human chorionic gonadotropin; HDCT, high-dose chemotherapy; LDH, lactate dehydrogenase; NA, not applicable; PD, progressive disease; PEI, cisplatin, etoposide, and ifosfamide; PET, positron emission tomography; PRm, partial remission marker; retroperit, retroperitoneal; RT, radiotherapy; SD, stable disease; SUV, standardized uptake value; TI-CE, paclitaxel, ifosfamide, carboplatin, and etoposide; TI, paclitaxel and ifosfamide; TIP, paclitaxel, ifosfamide, and cisplatin; UPN, unique patient number.

Table 3. PPV for All Patients and for Predefined Subgroups

Patient Group	No. of Patients	Viable Tumor Detection Method (No.)		Result, No. (%)		PPV (%)
		Histology	FU	True Positive	False Positive	
All patients	90	7	14	21 (23)	69 (77)	23
PET equivocal	28	2	1	3 (11)	25 (89)	11
PET definite	62	5	13	18 (29)	44 (71)	29
PET ≤ 6 weeks	37	4	7	11 (29)	26 (71)	29
PET > 6 weeks	53	3	7	10 (19)	43 (81)	19
PET SUV ≥ 4	34	3	8	11 (32)	23 (68)	32
PET SUV < 4	39	4	4	8 (21)	31 (79)	21
Lesion < 3 cm	8	1	2	3 (38)	5 (62)	38
Lesion ≥ 3 cm	82	6	12	18 (22)	64 (78)	22

Abbreviations: FU, follow-up; PET, positron emission tomography; PPV, positive predictive value; SUV, standard uptake value.

The high rate of false-positive PET scans can be explained by the histologic findings. Among 41 patients with further evaluation of positive scans by either biopsy or resection, vital seminoma was only found in seven (17%) of 41 patients. Necrosis was the most frequent finding, but other histologies such as sarcoidosis, fibrosis, inflammation, and benign tumors were also associated with false-positive FDG activity.

Relapses were detected in 17% of patients, all at the site of residual disease and all within 4 months after the end of chemotherapy. Importantly, all patients with relapse except one were treated successfully with salvage treatment using conventional-dose or high-dose chemotherapy. This suggests that intensified or prolonged follow-up of PET-positive patients with seminoma or repeated PET scanning is unnecessary because patients with residual vital seminoma will eventually be identified by regular follow-up schedules.

Patients undergoing surgical resections of PET-positive residual masses had a low relapse rate of only 8% as compared with 22% in case of follow-up using repeated imaging. This corresponds to an absolute risk reduction of 14% and a relative risk reduction of 64%. On the basis of these figures, the number needed to resect to prevent one relapse would be eight. Resections of large post-chemotherapy masses in seminoma are challenging, however, and often associated with severe complications.¹⁶ Moreover, the fact that necrosis was the only histologic finding in approximately 80% of resected patients confirms that PET is an inappropriate tool to reliably predict viable seminoma after chemotherapy or to identify patients who might benefit from additional postchemotherapy treatments. In the near future, novel serum biomarkers such as microRNA might help to identify patients with vital residual tumor.¹⁷

None of four PET-positive patients experienced relapse after additional radiotherapy. However, because no histologic information is available in those patients, the impact of additional radiotherapy cannot be assessed. The use of additional radiotherapy is nevertheless discouraged in patients with PET-positive residual lesions because the likelihood of overtreatment is high^{18,19} and late toxicities after treatment with both chemotherapy and radiotherapy are known to be markedly increased.^{20,21}

An unexpected finding of our analysis is the fact that patients who presented initially with large seminoma masses may have been exposed to overtreatment; although only 9% of patients were classified as intermediate risk according to the International Germ Cell Cancer Consensus Group classification, a total of 29% of patients received four cycles of a cisplatin-based three-drug combination. Hence, one of five patients may have received a fourth cycle possibly based on the impression of large tumor masses and/or elevated lactate dehydrogenase, which is not recommended by current guidelines.

This report has all the limitations inherent in a retrospective study and is only hypothesis generating. The data are susceptible to selection bias and may not be representative for all patients with seminoma; for example, among eight patients with residual lesions < 3 cm, the rate of viable seminoma or relapse was unexpectedly high. Moreover, because we did not centrally reassess the original PET scans, we had to rely on assessments by local investigators, which might have introduced interobserver bias. The facts that technical improvements in PET scanning and reporting had occurred during the study period and that current state-of-the-art SUV measurements are not available for all patients in this series are other drawbacks.

Although our report represents the largest analysis in this patient population, the total number of patients is still small. Without prospective randomized studies, no definite recommendations as to the optimal management of patients with seminoma with residual masses after chemotherapy can be made. Because the probability of vital seminoma is reported to be low in most series, there is consensus among experts that PET should not be used in residual lesions measuring < 3 cm in the largest diameter.³ Such patients can be observed according to published guidelines,^{3,4} with imaging (magnetic resonance imaging or CT) after 6 and 12 months and annually thereafter up to 5 years. For residual lesions ≥ 3 cm, we recommend to perform PET not earlier than 6 weeks after completion of chemotherapy. In view of the high negative predictive value of 96%,¹¹ PET-negative patients can be observed according to the aforementioned schedule. In case of a positive PET scan after chemotherapy, we propose to closely monitor patients with repeated imaging (CT or magnetic resonance imaging), tumor marker measurements, and clinical assessment after 2 and 4 months and every 4 months thereafter in the first year, every 6 months in the second year, and then annually up to 5 years. On the basis of the results of the current analysis, biopsies of residual lesions are discouraged. Surgical resection of PET-positive residual lesions may be considered on an individual basis on the basis of size, location, resectability, and patient preference. For patients with unequivocal progression, salvage chemotherapy is recommended and will result in a high rate of cure.

Despite its limitations, the results of this retrospective study challenge the clinical relevance of positive PET scans in patients with metastatic seminoma and residual masses after chemotherapy and caution against additional treatments on the basis of PET positivity alone. Given their rarity and complexity, such patients should be referred to centers with expertise in managing germ cell tumors.

AUTHORS' DISCLOSURES OF POTENTIAL CONFLICTS OF INTEREST

Disclosures provided by the authors are available with this article at jco.org.

AUTHOR CONTRIBUTIONS

Conception and design: Richard Cathomas, Dirk Klingbiel, Jörg Beyer

Provision of study material or patients: Richard Cathomas, Xavier Garcia del Muro, Hege Sagstuen Haugnes, Marcus Hentrich, Christian Fankhauser, Jörg Beyer

Collection and assembly of data: Richard Cathomas, Dirk Klingbiel, Brandon Bernard, Anja Lorch, Xavier Garcia del Muro, Franco Morelli, Ugo De Giorgi, Mikhail Fedyanin, Christoph Oing, Hege Sagstuen Haugnes, Christian Fankhauser, Jörg Beyer

Data analysis and interpretation: Richard Cathomas, Dirk Klingbiel, Xavier Garcia del Muro, Christoph Oing, Hege Sagstuen Haugnes, Marcus Hentrich, Silke Gillesen, Jörg Beyer

Manuscript writing: All authors

Final approval of manuscript: All authors

Accountable for all aspects of the work: All authors

REFERENCES

- Powles TB, Bhardwa J, Shamash J, et al: The changing presentation of germ cell tumours of the testis between 1983 and 2002. *BJU Int* 95: 1197-1200, 2005
- Tandstad T, Smaaland R, Solberg A, et al: Management of seminomatous testicular cancer: A binational prospective population-based study from the Swedish Norwegian testicular cancer study group. *J Clin Oncol* 29:719-725, 2011
- Beyer J, Albers P, Altena R, et al: Maintaining success, reducing treatment burden, focusing on survivorship: Highlights from the third European consensus conference on diagnosis and treatment of germ-cell cancer. *Ann Oncol* 24:878-888, 2013
- Motzer RJ, Jonasch E, Agarwal N, et al: Testicular cancer, version 2.2015. *J Natl Compr Canc Netw* 13:772-799, 2015
- Horwich A, Paluchowska B, Norman A, et al: Residual mass following chemotherapy of seminoma. *Ann Oncol* 8:37-40, 1997
- Ravi R, Ong J, Oliver RT, et al: The management of residual masses after chemotherapy in metastatic seminoma. *BJU Int* 83:649-653, 1999
- Fléchon A, Bompas E, Biron P, et al: Management of post-chemotherapy residual masses in advanced seminoma. *J Urol* 168:1975-1979, 2002
- Albers P, Weissbach L, Krege S, et al: Prediction of necrosis after chemotherapy of advanced germ cell tumors: Results of a prospective multicenter trial of the German Testicular Cancer Study Group. *J Urol* 171:1835-1838, 2004
- Herr HW, Sheinfeld J, Puc HS, et al: Surgery for a post-chemotherapy residual mass in seminoma. *J Urol* 157:860-862, 1997
- De Santis M, Becherer A, Bokemeyer C, et al: 2-¹⁸Fluoro-deoxy-D-glucose positron emission tomography is a reliable predictor for viable tumor in postchemotherapy seminoma: An update of the prospective multicentric SEMPET trial. *J Clin Oncol* 22:1034-1039, 2004
- Bachner M, Loriot Y, Gross-Goupil M, et al: 2-¹⁸Fluoro-deoxy-D-glucose positron emission tomography (FDG-PET) for postchemotherapy seminoma residual lesions: A retrospective validation of the SEMPET trial. *Ann Oncol* 23:59-64, 2012
- Sobin LH, Gospodarowicz MK, Wittekind C, et al: TNM Classification of Malignant Tumours (ed 7). Hoboken, NJ, Wiley-Blackwell, 2010
- International Germ Cell Cancer Collaborative Group: International Germ Cell Consensus Classification: A prognostic factor-based staging system for metastatic germ cell cancer. *J Clin Oncol* 15:594-603, 1997
- Müller J, Schrader AJ, Jentzmik F, et al: [Assessment of residual tumours after systemic treatment of metastatic seminoma: ¹⁸F-2-fluoro-2-deoxy-D-glucose positron emission tomography—meta-analysis of diagnostic value]. *Urologe A* 50: 322-327, 2011
- Treglia G, Sadghi R, Annunziata S et al: Diagnostic performance of fluorine-18-fluorodeoxyglucose positron emission tomography in the postchemotherapy management of patients with seminoma: Systematic review and meta-analysis. *Biomed Res Int* 2014: 852681, 2014
- Decoene J, Winter C, Albers P: False-positive fluorodeoxyglucose positron emission tomography results after chemotherapy in patients with metastatic seminoma. *Urol Oncol* 33:23.e15-23.e21, 2015
- Dieckmann KP, Radtke A, Spiekermann M, et al: Serum levels of microRNA miR-371a-3p: A sensitive and specific new biomarker for germ cell tumors. *Eur Urol* 71:213-220, 2017
- Duchesne GM, Stenning SP, Aass N, et al: Radiotherapy after chemotherapy for metastatic seminoma: A diminishing role. *Eur J Cancer* 33: 829-835, 1997
- Choo R, Quevedo F, Choo CS, et al: Can radiotherapy be a viable salvage treatment option for the relapsed seminoma confined to the infradiaphragm region recurring after primary chemotherapy for bulky stage II seminoma? *Can Urol Assoc J* 4:E137-E140, 2010
- van den Belt-Dusebout AW, de Wit R, Gietema JA, et al: Treatment-specific risks of second malignancies and cardiovascular disease in 5-year survivors of testicular cancer. *J Clin Oncol* 25:4370-4378, 2007
- Haugnes HS, Bosl GJ, Boer H, et al: Long-term and late effects of germ cell testicular cancer treatment and implications for follow-up. *J Clin Oncol* 30: 3752-3763, 2012

Affiliations

Richard Cathomas, Kantonsspital Graubünden, Chur; **Dirk Klingbiel**, Swiss Group for Clinical Cancer Research Coordinating Center; **Silke Gillesen**, University of Bern; **Jörg Beyer**, Inselspital, Bern University Hospital, University of Bern, Bern; **Christian Fankhauser**, University of Zürich, Zürich; **Silke Gillesen**, Kantonsspital St Gallen, St Gallen, Switzerland; **Brandon Bernard**, Dana-Farber Cancer Institute, Boston, MA; **Anja Lorch**, University of Düsseldorf, Düsseldorf; **Christoph Oing**, University Medical Center Hamburg-Eppendorf, Hamburg; **Marcus Hentrich**, Rotkreuzklinikum München, München, Germany; **Xavier Garcia del Muro**, Institute Catalan of Oncology, Bellvitge Biomedical Research Institute, University of Barcelona, Barcelona, Spain; **Franco Morelli**, Ospedale Casa Sollievo della Sofferenza, San Giovanni Rotondo; **Ugo De Giorgi**, Istituto Scientifico Romagnolo per lo Studio e la Cura dei Tumori, Istituto di Ricovero e Cura a Carattere Scientifico, Meldola, Italy; **Mikhail Fedyanin**, N.N. Blokhin National Medical Research Center of Oncology, Moscow, Russia; and **Hege Sagstuen Haugnes**, University Hospital of North Norway and Universitetet i Tromsø—The Arctic University, Tromsø, Norway.

Support

Supported by Krebsliga Graubünden (Cancer League Graubünden, Chur, Switzerland).

Prior Presentation

Presented in part at the 53rd Annual Meeting of the American Society of Clinical Oncology, Chicago, IL, June 2-6 2017.

AUTHORS' DISCLOSURES OF POTENTIAL CONFLICTS OF INTEREST

Questioning the Value of Fluorodeoxyglucose Positron Emission Tomography for Residual Lesions After Chemotherapy for Metastatic Seminoma: Results of an International Global Germ Cell Cancer Group Registry

The following represents disclosure information provided by authors of this manuscript. All relationships are considered compensated. Relationships are self-held unless noted. I = Immediate Family Member, Inst = My Institution. Relationships may not relate to the subject matter of this manuscript. For more information about ASCO's conflict of interest policy, please refer to www.asco.org/rwc or ascopubs.org/jco/site/iffc.

Richard Cathomas

Consulting or Advisory Role: Astellas Pharma, Bristol-Myers Squibb, Pfizer, Roche (Inst), MSD Oncology, Novartis (Inst), Janssen-Cilag, Amgen, Bayer (Inst), Sanofi (Inst)

Dirk Klingbiel

Travel, Accommodations, Expenses: Roche

Brandon Bernard

No relationship to disclose

Anja Lorch

Honoraria: Astellas Scientific and Medical Affairs, Ipsen

Consulting or Advisory Role: Bristol-Myers Squibb, Novartis, AstraZeneca, Roche

Travel, Accommodations, Expenses: Novartis, Ipsen

Xavier Garcia del Muro

Consulting or Advisory Role: Pfizer, Bristol-Myers Squibb, Ipsen, Roche, Eli Lilly, PharmaMar

Speakers' Bureau: Pfizer

Travel, Accommodations, Expenses: Pfizer, Bristol-Myers Squibb

Franco Morelli

Speakers' Bureau: AstraZeneca/MedImmune, Bristol-Myers Squibb, Sanofi, Pfizer

Travel, Accommodations, Expenses: Pfizer

Ugo De Giorgi

Consulting or Advisory Role: Pfizer, Janssen, Astellas Pharma, Sanofi, Bristol-Myers Squibb, Bayer, Ipsen

Mikhail Fedyanin

No relationship to disclose

Christoph Oing

Honoraria: Ipsen

Travel, Accommodations, Expenses: Ipsen

Hege Sagstuen Haugnes

No relationship to disclose

Marcus Hentrich

Consulting or Advisory Role: Amgen, Roche, Janssen-Cilag, Bristol-Myers Squibb, Sanofi, Celgene, AbbVie, Hexal

Speakers' Bureau: Amgen, Janssen-Cilag, Sanofi, Takeda

Travel, Accommodations, Expenses: Amgen, Celgene, Janssen-Cilag, Novartis, Sanofi

Christian Fankhauser

No relationship to disclose

Silke Gillessen

Consulting or Advisory Role: Astellas Pharma (Inst), Curevac (Inst), Novartis (Inst), Active Biotech (Inst), Bristol-Myers Squibb (Inst), Ferring (Inst), MaxiVAX, Advanced Accelerator Applications (Inst), Roche (Inst), Advanced Accelerator Applications (Inst), Active Biotech (Inst), Bristol-Myers Squibb (Inst), Janssen (Inst), Innocrin Pharma (Inst), Sanofi (Inst), Bayer (Inst), Orion Pharma (Inst), Clovis Oncology (Inst)

Patents, Royalties, Other Intellectual Property: Method for biomarker (WO 3752009138392 A1)

Other Relationship: ESSA, Nektar, ProteoMediX, Astellas Medivation

Jörg Beyer

Honoraria: Roche, Janssen Oncology, AstraZeneca

Appendix

The following individuals have also contributed patient data: Gaetano Aurilio, Department of Medical Oncology, Istituto Europeo di Oncologia, Milano, Italy; Umberto Basso, Department of Medical Oncology, Istituto Oncologico Veneto, Istituto di Ricovero e Cura a Carattere Scientifico, Padova, Italy; Margarida Brito, Medical Oncology Department Instituto Português de Oncologia de Lisboa, Lisbon, Portugal; Gabriella Cohn-Cedermark, Department of Oncology-Pathology, Karolinska Institutet and Karolinska University Hospital, Stockholm, Sweden; Gedske Daugaard, Department of Oncology, Copenhagen University Hospital, Rigshospitalet, Copenhagen, Denmark; Giuseppe Fornarini, Department of Medical Oncology, Istituto di Ricovero e Cura a Carattere Scientifico, Azienda Ospedaliera Universitaria San Martino-IST, Genova, Italy; Francesca Maines, Department of Medical Oncology, Santa Chiara Hospital, Trento, Italy; Frank Mayer, Department of Medical Oncology, University Tübingen, Tübingen, Germany; and Daniel Maria Meyer, Department of Hemato-Oncology, Landeskrankenhaus Hochsteiermark, Leoben, Austria.