ORIGINAL ARTICLE

Hypodense regions in unenhanced CT identify nonviable myocardium: validation versus ¹⁸F-FDG PET

Tobias A. Fuchs · Jelena R. Ghadri · Julia Stehli · Catherine Gebhard · Egle Kazakauskaite · Bernd Klaeser · Oliver Gaemperli · Michael Fiechter · Philipp A. Kaufmann

Received: 4 May 2012 / Accepted: 31 July 2012 / Published online: 28 August 2012 © Springer-Verlag 2012

Abstract

Purpose The aim of the present study was to evaluate the accuracy of hypodense regions in non-contrast-enhanced cardiac computed tomography (unenhanced CT) to identify nonviable myocardial scar tissue.

Methods Hypodense areas were visually identified in unenhanced CT of 80 patients in the left ventricular anterior, apical, septal, lateral and inferior myocardium and CT density was measured in Hounsfield units (HU). Findings were compared to ¹⁸F-fluorodeoxyglucose uptake by positron emission tomography (FDG PET), which served as the standard of reference to distinguish scar (<50 % FDG uptake) from viable tissue (\geq 50 % uptake).

Results Visually detected hypodense regions demonstrated a sensitivity, specificity, positive predictive value (PPV) and negative predictive value (NPV) of 74, 97, 84 and 94 %, respectively. A receiver-operating characteristic (ROC) curve analysis revealed a cutoff value of mean HU at <28.8 for predicting scar tissue with an area under the curve of 0.93 yielding a sensitivity, specificity, PPV and NPV of 94, 90, 67 and 99 %, respectively.

Tobias A. Fuchs and Jelena R. Ghadri contributed equally to this work as first coauthors.

Michael Fiechter and Philipp A. Kaufmann contributed equally to this work as senior coauthors.

T. A. Fuchs · J. R. Ghadri · J. Stehli · C. Gebhard ·
E. Kazakauskaite · B. Klaeser · O. Gaemperli · M. Fiechter ·
P. A. Kaufinann
Department of Radiology, Cardiac Imaging,
University Hospital Zurich,
Ramistrasse 100, NUK C 42,
8091 Zurich, Switzerland

M. Fiechter · P. A. Kaufmann (⊠) Zurich Center for Integrative Human Physiology (ZIHP), University of Zurich, Zurich, Switzerland e-mail: pak@usz.ch *Conclusion* Hypodense regions in unenhanced cardiac CT scans allow accurate identification of nonviable myocardial scar tissue.

Keywords Non-contrast coronary computed tomography (NCCT) · Viability · Positron emission tomography (PET) · Myocardial infarction · Computed tomography (CT)

Introduction

Non-contrast-enhanced cardiac computed tomography (unenhanced CT) is increasingly being used for attenuation correction of cardiac nuclear scans as it has been shown to improve image quality as well as diagnostic [1] and prognostic accuracy [2] of single photon emission computed tomography (SPECT) myocardial perfusion imaging (MPI) for the evaluation of coronary artery disease (CAD).

The use of unenhanced CT is likely to increase in the near future not only due to the joint recommendation by the Society of Nuclear Medicine and the American Society of Nuclear Cardiology [3], but also facilitated by the increasing availability of integrated SPECT/CT scanners. Similarly, the use of unenhanced CT for cardiac risk assessment by coronary calcium scoring is rapidly growing [4].

Unenhanced CT scans offer added diagnostic information on top of attenuation correction and coronary calcium scoring [4, 5] such as evaluation of pulmonary artery dimensions reflecting pulmonary hypertension [6], clinically relevant incidental findings [7, 8], left ventricular (LV) mass and volume [9] and epicardial fat volume as a predictor of cardiac events [10].

A recent study has suggested a relation between hypodense myocardial areas in unenhanced CT and fixed perfusion defects on ^{99m}Tc-sestamibi SPECT [11]. However, ^{99m}Tc-sestamibi SPECT is less accurate than ¹⁸F-fluorodeoxyglucose positron emission tomography (FDG PET) for detecting

hypoperfused but viable myocardium with the potential for functional recovery after revascularization [12, 13]. Furthermore, in the latter study irreversible perfusion defects were assessed visually rather than quantitatively, which is a major limitation due to the high variability of visual assessment [12].

Therefore, the aim of the present study was to explore the accuracy of hypodense LV areas in unenhanced CT for identifying nonviable myocardial scar tissue using FDG PET as the gold standard.

Materials and methods

Study population

The study population consisted of 80 consecutive patients with angiographically proven CAD, who were referred for viability evaluation by FDG PET. All patients included in the present study routinely underwent low-dose unenhanced CT scanning for calcium scoring and/or attenuation correction of nuclear cardiac scanning. The need for written informed consent was waived by the Institutional Review Board (Local Ethics Committee) due to the retrospective nature of this study with solely clinical data collection.

FDG PET image acquisition and analysis

The patients were advised to fast for at least 6 h before the PET examination. After a standardized oral glucose load, 250 MBq

Table 1Patient characteristics (n=80)

Characteristic	Value	
Age, years (mean ± SD)	64.5±12.4	
Male	74 (93 %)	
BMI, kg/m ² (mean \pm SD)	26.7±4.4	
EF (%)	26.7±11.6	
Cardiovascular risk factors		
Hypertension	43 (54 %)	
Dyslipidaemia	49 (61 %)	
Smoking	48 (60 %)	
Positive family history	17 (21 %)	
Diabetes	21 (26 %)	
History of CAD		
Myocardial infarction	60 (75 %)	
PCI	56 (70 %)	
CABG	25 (31 %)	

SD standard deviation, BMI body mass index, EF ejection fraction, CAD coronary artery disease, PCI percutaneous coronary intervention, CABG coronary artery bypass grafting

 Table 2
 Regional mean LV myocardial HU prediction of scar using a threshold of 50 % FDG uptake

Region	FDG scar		FDG viable		p value	
	HU	п	HU	n		
Anterior	10±31	4	41±11	76	0.03	
Apical	-9 ± 19	29	39±10	51	< 0.001	
Septal	3±32	17	39±13	63	< 0.001	
Lateral	2±27	6	40 ± 11	74	< 0.001	
Inferior	6±38	16	42±10	64	< 0.001	
Mean	-2 ± 28	72	40±11	328	< 0.001	

of FDG were injected as previously reported [14, 15] according to the recommendations of the American Society of Nuclear Cardiology [16]. One hour later images were acquired on a Discovery (LS/RX) PET/CT scanner (GE Healthcare, Milwaukee, WI, USA). CT attenuation maps were used for attenuation correction as previously described [17, 18]. Reconstructions of acquired images were performed by using attenuation weighted ordered subset expectation maximization iterative reconstruction (2 iterations and 8 subsets).

FDG uptake polar maps were derived by using CardIQ Physio software package (GE Healthcare, AW 4.4 or 4.6). Regional FDG uptake in per cent of maximal uptake was assessed in a polar plot representing five regions, i.e. anterior, apical, septal, lateral and inferior LV wall. Nonviable tissue was defined as regions with less than 50 % FDG uptake [19]. In order to account for differences in the definition of the FDG uptake threshold to predict viability we have provided the results for different thresholds, i.e. 30, 40, 50 and 60 %.

Unenhanced CT acquisition and analysis

Unenhanced CT scans covering the whole heart were performed using prospective ECG-triggered sequential images as previously reported in detail [5]. Briefly, CT scans were obtained on a LightSpeed VCT scanner (General Electric Medical Systems, Milwaukee, WI, USA) or high-definition

Table 3 Visual regional prediction of scar using a threshold of 50 % FDG uptake

Region	Sensitivity	Specificity	PPV	NPV
Anterior	50 % (15–85)	97 % (91–99)	50 % (15–85)	97 % (91–99)
Apical	90 % (74–96)	98 % (90–100)	96 % (82–100)	94 % (85–99)
Septal	71 % (47–87)	94 % (85–98)	75 % (51–90)	92 % (83–97)
Lateral	67 % (30–90)	96 % (89–99)	57 % (25–84)	97 % (91–99)
Inferior	56 % (33–77)	100 % (94–100)	100 % (70–100)	90 % (81–95)

Values in parentheses indicate 95 % confidence interval *PPV* positive predictive value, *NPV* negative predictive value

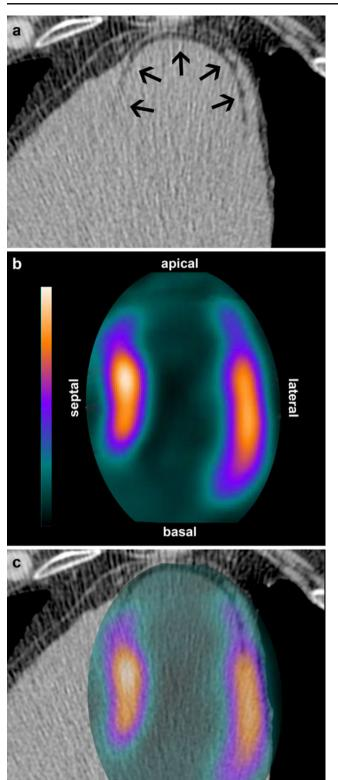

Fig. 1 Horizontal axis view of unenhanced CT (**a**) and FDG PET (**b**) demonstrating a thin subendocardial apical hypodense region of LV myocardium (*black arrows*) in unenhanced CT (**a**) and a nonviable apical defect in FDG PET (**b**). Fusion of FDG PET and non-contrast CT demonstrates a good correlation of apical nonviable defect in FDG and hypodense LV myocardial region (**c**)

CT scanner (Discovery HD 750, GE Healthcare) during inspiration breath-hold using the following parameters: detector coverage 40 mm, slice thickness 2.5 mm, rotation time 0.35 s, tube voltage of 120 kV and tube current of 200 mA. CT images were reconstructed with 5.0 mm section thickness by using a reconstruction algorithm with a 512×512 matrix. These reconstructed images were transferred to a dedicated workstation (AW 4.4 or AW 4.6 GE Healthcare) for further analysis. Using multiplanar reconstructions of axial horizontal images, long- and short-axis views were used to evaluate 5 LV regions, i.e. anterior, apical, septal, lateral and inferior LV wall from base to apex as described for FDG analysis to ensure meaningful comparison of the two techniques. Hypodense regions of the LV myocardium were visually identified and mean Hounsfield units (HU) of normal and hypodense areas were measured in anterior, apical, septal, lateral and inferior wall of LV myocardium. A standard region of interest (ROI) of 1 cm² was used for LV myocardium. For areas with small hypoattenuation, a smaller ROI was used as previously described by Gupta et al. [11].

Two blinded independent nuclear cardiologists assessed interobserver variability using Spearman's correlation and Bland-Altman's analysis in 100 regions from a subset of 20 patients who were randomly selected.

Statistical analysis

The statistical software package SPSS 20.0 (SPSS, Chicago, IL, USA) was used for analysis. Quantitative variables were

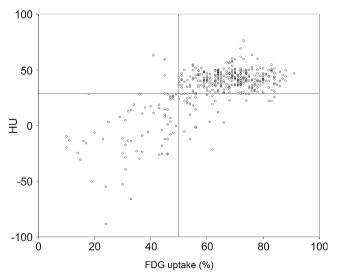

Fig. 2 Scatter plot showing distribution of HU and FDG uptake among 400 myocardial regions. The horizontal line at 28.8 HU denotes the cutoff derived from ROC analysis, and the vertical line at 50 % uptake denotes the standard of reference for FDG PET. Note that the majority of dots are located in the lower left or upper right corner, e.g. true-positive (n=68) or true-negative (n=294)

FDG threshold	Sensitivity	Specificity	PPV	NPV
< 30 %	93 % (70–99)	87 % (84–90)	22 % (14–34)	100 % (98–100)
< 40 %	86 % (72–94)	91 % (88–94)	51 % (39–63)	99 % (97-100)
< 50 %	74 % (62–83)	97 % (94–99)	84 % (73–92)	94 % (91–97)
< 60 %	42 % (34–50)	98 % (96–99)	94 % (85–98)	75 % (71–80)

Table 4 Global accuracy of visual analysis in unenhanced CT to predict myocardial scar using different FDG thresholds

Values in parentheses indicate 95 % confidence interval

PPV positive predictive value, NPV negative predictive value

expressed as mean \pm standard deviation (SD) and categorical variables as frequencies or percentages. The diagnostic performance of hypodense regions as well as the cutoff threshold values of HU for optional identification of nonviable scar tissue was assessed with a receiver-operating characteristic (ROC) curve analysis. Sensitivity, specificity, positive predictive value (PPV), negative predictive value (NPV) and the area under the curve (AUC) of hypodense regions compared to the reference standard were calculated.

Differences between groups were assessed, using the chisquare test for categorical variables and Mann–Whitney U test for continuous variables. A p value <0.05 was considered statistically significant.

Results

Patient characteristics

All 80 patients had angiographically documented CAD, 60 (75 %) had a history of myocardial infarction (MI), 56 (70 %) a history of percutaneous coronary intervention (PCI) and 25 (31 %) had undergone coronary artery bybass graft surgery (CABG). Patient characteristics are given in Table 1.

FDG PET and unenhanced CT analysis

A total of 5×80 regions were successfully analysed. FDG uptake was <50% in 72 regions of 48 patients. Mean HU of LV myocardium in regions with FDG uptake <50% vs $\geq 50\%$ were -2 ± 28 HU vs 40 ± 11 HU (p<0.001). Details

are shown in Tables 2 and 3. The mean HU was comparable (p = NS) in patients with conservative treatment $(-1.9 \pm 17.9, n=19)$, PCI only $(-2.7 \pm 25.6, n=36)$ and revascularization by CABG or CABG plus PCI $(0.6 \pm 37.8, n=25)$.

Visual analysis of unenhanced CT identified 63 hypodense regions in 45 patients resulting in a sensitivity of 74 % [confidence interval (CI) 62–83 %], specificity of 97 % (CI 94–99 %), PPV of 84 % (CI 73–92 %) and NPV of 94 % (CI 91–97 %) to detect nonviable LV myocardium using a threshold of 50 % (Fig. 1).

The ROC analysis of the quantitative analysis revealed a cutoff value of <28.8 HU for detecting nonviable tissue (<50 % FDG uptake) with an AUC of 0.93. Using the threshold of 28.8 HU, unenhanced CT identified 102 nonviable regions in 56 patients (Fig. 2), yielding a sensitivity of 94 % (CI 86–98 %), specificity of 90 % (CI 86–93 %), PPV of 67 % (CI 57–76 %) and NPV of 99 % (CI 97–100 %), respectively. The respective values for all FDG uptake thresholds depicting scar (i.e. <30, <40, <50 and <60 %) are summarized in Tables 4 and 5 and illustrated in Fig. 3.

Interobserver variability of CT density measurements was obtained in a subgroup of 100 regions by independent review of two blinded observers. Spearman's correlation revealed an excellent correlation coefficient (r=0.93, p<0.001) and Bland-Altman's analysis documents narrow limits of agreement (-11.95 to 12.92 HU; Fig. 4).

The mean effective radiation dose from FDG was $5.02\pm$ 0.03 mSv (calculated from 251 ± 16.3 MBq times the conversion factor 0.02 mSv/MBq [20]) and 0.9 ± 0.1 mSv for unenhanced CT.

Table 5 Global accuracy of quantitative hypodense area analysis in unenhanced CT to predict myocardial scar using different FDG thresholds

FDG threshold	Sensitivity	Specificity	PPV	NPV	AUC	Cutoff
< 30 %	93 % (70–99)	91 % (87–93)	28 % (18–41)	100 % (98–100)	0.95	<7.9 HU
< 40 %	95 % (82–98)	91 % (88–94)	51 % (40–63)	99 % (98-100)	0.97	<19.1 HU
< 50 %	94 % (86–98)	90 % (86–93)	67 % (57–76)	99 % (97-100)	0.93	<28.8 HU
< 60 %	62 % (54–70)	93 % (90–96)	84 % (76–90)	82 % (77–86)	0.78	<29.2 HU

Values in parentheses indicate 95 % confidence interval

PPV positive predictive value, NPV negative predictive value, AUC area under the curve

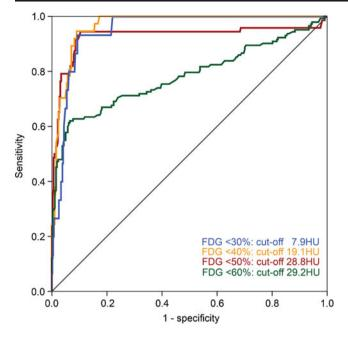

Fig. 3 The ROC analysis of the quantitative HU measurement revealed cutoff values at <7.9, <19.1, <28.8 and <29.2 HU for detecting myocardial tissue <30, <40, <50 and <60 % FDG uptake with an AUC of 0.95, 0.97, 0.93 and 0.78

Discussion

The present results demonstrate that hypodense areas in unenhanced cardiac CT allow accurate identification of nonviable scar tissue as it shows excellent agreement with reduced myocardial FDG uptake. While contrast-enhanced CT angiography has been shown to accurately detect fixed perfusion defects or scar as areas of late enhancement comparing well to MPI or cardiac magnetic resonance, no firm data on unenhanced CT are available using an established gold standard for viability. Our report is the first validation study documenting the accuracy of unenhanced cardiac CT for identifying nonviable myocardial scar using the wellestablished metabolic marker FDG. Preliminary studies

Fig. 4 Interobserver analysis of the mean regional HU from 100 myocardial regions in 20 patients. Spearman's correlation reveals an excellent correlation coefficient (r=0.93, p<0.001, *left panel*) and Bland-Altman's analysis documents narrow limits of agreement (*right panel*) have suggested that after MI the process of ventricular remodelling including rarefaction due to fatty replacement and reduced capillary density may lead to hypoattenuation in unenhanced cardiac CT [21] and may be related to development of severe heart failure.

We have determined the optimal cutoff value for detection of myocardial scar as <28.8 HU, yielding a sensitivity of 94 % and a specificity of 90 % with an excellent interobserver agreement (r=0.93, p<0.001). The latter is important in order to allow widespread use in routine clinical practice, where unenhanced cardiac CT scans are increasingly being used for coronary calcium scoring and/or attenuation correction of nuclear myocardial imaging.

Although several noninvasive cardiac imaging modalities have been suggested for evaluation of viable myocardium, including cardiac MRI [15], low-dose dobutamine stress echocardiography [22] and SPECT [23], FDG PET has remained the gold standard and is the only technique evaluated in a prospective randomized outcome trial [24]. Interestingly, the findings of the present study remained consistent when using the most widely accepted thresholds of <40 % and <50 % for FDG uptake defining scar.

Accurate assessment of clinically silent MI is important for effective management as the cardiovascular event rate is as high as after clinically overt MI (45–55 % 10-year mortality) [25, 26]. Hence, any methodological improvement for accurate MI detection is welcome, albeit its impact on patients' outcome will require further prospective testing.

The results of the present study suggest that, besides calcium scoring, unenhanced cardiac CT scans may be used for detecting nonviable myocardial scars. In patients undergoing nuclear MPI, findings of hypodense regions may confer an added value in discriminating MI from attenuation artefact. In cases of known MI the choice of treatment strategy may rely on the accurate depiction or exclusion of viable tissue in the defect territory.

Interestingly, on the one hand, sensitivity of visual CT analysis was lower compared to the quantitative analysis. This suggests that a lower visual threshold dominates the subjective

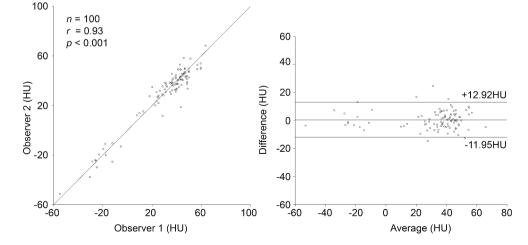

interpretation of lower attenuation myocardial areas compared to the quantitative measurement of CT density units. On the other hand, the PPV of visual analysis was higher. Hence, in the presence of visible hypodense myocardial LV areas the prevalence of myocardial viability is exceedingly rare and therefore these regions are unlikely to benefit from revascularization procedures. The highest sensitivity of unenhanced CT to detect scar tissue was found in the apex. This could be attributed to the fact that in the study population the prevalence of scar was highest in the apex, where scar was located in two thirds of patients with any scar. In addition, the HU values were lowest in the apex, possibly indicating more transmurality of apical infarction, translating into better detectability.

It may be perceived as a potential limitation of this study that neither a glucose-insulin clamp nor acipimox was used to optimize the myocardial FDG uptake. However, the oral glucose load method with insulin adjustments if needed is widely used and well established [27, 28]. Further, we used a 5segment model of the polar plots of FDG instead of the classic 17-segment model. However, this was chosen to allow meaningful comparison with the unenhanced CT. The latter would not have allowed reliable segmentation of the left ventricle into 17 segments due to the lack of contrast signal. Moreover, in this validation study the prevalence of patients with MI was relatively high, while this may be lower in a population undergoing calcium scoring or evaluation of ischaemia with SPECT MPI. Indeed, lower prevalence would result in an even higher NPV to rule out nonviable tissue, which further strengthens our data. Finally, we did not use MPI to normalize FDG uptake. However, this is in line with the evidence from many studies showing that viability is best characterized by FDG uptake, while the diagnostic role of perfusion has remained controversial [29].

In conclusion, hypodense areas in unenhanced CT accurately detect nonviable LV myocardial regions as defined by FDG PET. In patients undergoing a CT scan for calcium scoring or for attenuation correction of nuclear MPI this may confer an added value for optimal subsequent patient management.

Acknowledgments The study was supported by grants from the Swiss National Science Foundation to PAK (Grant No. 320030-127604/1) and to MF (Grant No. 323630-128868/1). Furthermore, we thank our radiologist, Ennio Mueller, for his excellent technical support.

Conflicts of interest None.

References

 Klocke FJ, Baird MG, Lorell BH, Bateman TM, Messer JV, Berman DS, et al. ACC/AHA/ASNC guidelines for the clinical use of cardiac radionuclide imaging—executive summary: a report of the American College of Cardiology/American Heart Association Task Force on Practice Guidelines (ACC/AHA/ASNC Committee to Revise the 1995 Guidelines for the Clinical Use of Cardiac Radionuclide Imaging). J Am Coll Cardiol 2003;42(7):1318–33.

- Pazhenkottil AP, Ghadri JR, Nkoulou RN, Wolfrum M, Buechel RR, Küest SM, et al. Improved outcome prediction by SPECT myocardial perfusion imaging after CT attenuation correction. J Nucl Med 2011;52(2):196–200.
- Heller GV, Links J, Bateman TM, Ziffer JA, Ficaro E, Cohen MC, et al. American Society of Nuclear Cardiology and Society of Nuclear Medicine joint position statement: attenuation correction of myocardial perfusion SPECT scintigraphy. J Nucl Cardiol 2004;11(2):229–30.
- Schepis T, Gaemperli O, Koepfli P, Namdar M, Valenta I, Scheffel H, et al. Added value of coronary artery calcium score as an adjunct to gated SPECT for the evaluation of coronary artery disease in an intermediate-risk population. J Nucl Med 2007;48 (9):1424–30.
- Ghadri JR, Pazhenkottil AP, Nkoulou RN, Goetti R, Buechel RR, Husmann L, et al. Very high coronary calcium score unmasks obstructive coronary artery disease in patients with normal SPECT MPI. Heart 2011;97(12):998–1003.
- Burger IA, Husmann L, Herzog BA, Buechel RR, Pazhenkottil AP, Ghadri JR, et al. Main pulmonary artery diameter from attenuation correction CT scans in cardiac SPECT accurately predicts pulmonary hypertension. J Nucl Cardiol 2011;18(4):634–41.
- Husmann L, Tatsugami F, Aepli U, Herzog BA, Valenta I, Veit-Haibach P, et al. Prevalence of noncardiac findings on low dose 64-slice computed tomography used for attenuation correction in myocardial perfusion imaging with SPECT. Int J Cardiovasc Imaging 2009;25(8):859–65.
- Husmann L, Tatsugami F, Buechel RR, Pazhenkottil AP, Kaufmann PA. Incidental detection of a pulmonary adenocarcinoma on low-dose computed tomography used for attenuation correction in myocardial perfusion imaging with SPECT. Clin Nucl Med 2010;35(9):751–2.
- Nasir K, Katz R, Mao S, Takasu J, Bomma C, Lima JA, et al. Comparison of left ventricular size by computed tomography with magnetic resonance imaging measures of left ventricle mass and volumes: the multi-ethnic study of atherosclerosis. J Cardiovasc Comput Tomogr 2008;2(3):141–8.
- Cheng VY, Dey D, Tamarappoo B, Nakazato R, Gransar H, Miranda-Peats R, et al. Pericardial fat burden on ECG-gated noncontrast CT in asymptomatic patients who subsequently experience adverse cardiovascular events. JACC Cardiovasc Imaging 2010;3(4):352–60.
- Gupta M, Kadakia J, Hacioglu Y, Ahmadi N, Patel A, Choi T, et al. Non-contrast cardiac computed tomography can accurately detect chronic myocardial infarction: validation study. J Nucl Cardiol 2011;18(1):96–103.
- Rajani R, Dey D, Berman DS. Non-enhanced cardiac computed tomography-still an open book. J Nucl Cardiol 2011;18(1):21–3.
- Schinkel AF, Bax JJ, Poldermans D, Elhendy A, Ferrari R, Rahimtoola SH. Hibernating myocardium: diagnosis and patient outcomes. Curr Probl Cardiol 2007;32(7):375–410.
- Nkoulou R, Pazhenkottil AP, Buechel RR, Husmann L, Valenta I, Herzog BA, et al. Impact of CT attenuation correction on the viability pattern assessed by 99mTc-tetrofosmin SPECT/18F-FDG PET. Int J Cardiovasc Imaging 2011;27(6):913–21.
- Knuesel PR, Nanz D, Wyss C, Buechi M, Kaufmann PA, von Schulthess GK, et al. Characterization of dysfunctional myocardium by positron emission tomography and magnetic resonance: relation to functional outcome after revascularization. Circulation 2003;108(9):1095–100.
- Dilsizian V, Bacharach SL, Beanlands RS, Bergmann SR, Delbeke D, Gropler RJ, et al. ASNC imaging guidelines for nuclear cardiology procedures. PET myocardial perfusion and metabolism clinical imaging. J Nucl Cardiol 2009;16(4):651.
- 17. Koepfli P, Hany TF, Wyss CA, Namdar M, Burger C, Konstantinidis AV, et al. CT attenuation correction for myocardial

perfusion quantification using a PET/CT hybrid scanner. J Nucl Med 2004;45(4):537–42.

- Burkhard N, Herzog BA, Husmann L, Pazhenkottil AP, Burger IA, Buechel RR, et al. Coronary calcium score scans for attenuation correction of quantitative PET/CT 13N-ammonia myocardial perfusion imaging. Eur J Nucl Med Mol Imaging 2010;37(3):517–21.
- Slart RH, Bax JJ, van Veldhuisen DJ, van der Wall EE, Dierckx RA, de Boer J, et al. Prediction of functional recovery after revascularization in patients with coronary artery disease and left ventricular dysfunction by gated FDG-PET. J Nucl Cardiol 2006;13(2):210–9.
- Johansson L, Mattsson S, Nosslin B, Leide-Svegborn S. Effective dose from radiopharmaceuticals. Eur J Nucl Med 1992;19 (11):933–8.
- Rodríguez-Granillo GA, Rosales MA, Renes P, Diez E, Pereyra J, Gomez E, et al. Chronic myocardial infarction detection and characterization during coronary artery calcium scoring acquisitions. J Cardiovasc Comput Tomogr 2010;4(2):99–107.
- 22. Sawada SG, Lewis SJ, Foltz J, Ando A, Khouri S, Kaser S, et al. Usefulness of rest and low-dose dobutamine wall motion scores in predicting survival and benefit from revascularization in patients with ischemic cardiomyopathy. Am J Cardiol 2002;89(7):811–6.
- 23. Udelson JE, Coleman PS, Metherall J, Pandian NG, Gomez AR, Griffith JL, et al. Predicting recovery of severe regional ventricular

dysfunction. Comparison of resting scintigraphy with 201Tl and 99mTc-sestamibi. Circulation 1994;89(6):2552-61.

- 24. Beanlands RS, Nichol G, Huszti E, Humen D, Racine N, Freeman M, et al. F-18-fluorodeoxyglucose positron emission tomography imaging-assisted management of patients with severe left ventricular dysfunction and suspected coronary disease: a randomized, controlled trial (PARR-2). J Am Coll Cardiol 2007;50(20):2002–12.
- Yano K, MacLean CJ. The incidence and prognosis of unrecognized myocardial infarction in the Honolulu, Hawaii, Heart Program. Arch Intern Med 1989;149(7):1528–32.
- Kannel WB, Abbott RD. Incidence and prognosis of unrecognized myocardial infarction. An update on the Framingham study. N Engl J Med 1984;311(18):1144–7.
- Tillisch J, Brunken R, Marshall R, Schwaiger M, Mandelkern M, Phelps M, et al. Reversibility of cardiac wall-motion abnormalities predicted by positron tomography. N Engl J Med 1986;314 (14):884–8.
- Brunken R, Schwaiger M, Grover-McKay M, Phelps ME, Tillisch J, Schelbert HR. Positron emission tomography detects tissue metabolic activity in myocardial segments with persistent thallium perfusion defects. J Am Coll Cardiol 1987;10(3):557–67.
- Camici PG, Prasad SK, Rimoldi OE. Stunning, hibernation, and assessment of myocardial viability. Circulation 2008;117(1):103–14.