




# Enlarged perivascular spaces in multiple sclerosis on magnetic resonance imaging: a systematic review and meta-analysis

Tobias Granberg<sup>1,2</sup> · Thomas Moridi<sup>1</sup> · Judith S. Brand<sup>3</sup> · Susanne Neumann<sup>1</sup> · Martin Hlavica<sup>4</sup> · Fredrik Piehl<sup>1,5</sup> · Benjamin V. Ineichen<sup>1,2</sup> 

Received: 25 April 2020 / Revised: 29 May 2020 / Accepted: 1 June 2020  
© The Author(s) 2020

## Abstract

**Background** Perivascular spaces can become detectable on magnetic resonance imaging (MRI) upon enlargement, referred to as enlarged perivascular spaces (EPVS) or Virchow-Robin spaces. EPVS have been linked to small vessel disease. Some studies have also indicated an association of EPVS to neuroinflammation and/or neurodegeneration. However, there is conflicting evidence with regards to their potential as a clinically relevant imaging biomarker in multiple sclerosis (MS).

**Methods** To perform a systematic review and meta-analysis of EPVS as visualized by MRI in MS. Nine out of 299 original studies addressing EPVS in humans using MRI were eligible for the systematic review and meta-analysis including a total of 457 MS patients and 352 control subjects.

**Results** In MS, EPVS have been associated with cognitive decline, contrast-enhancing MRI lesions, and brain atrophy. Yet, these associations were not consistent between studies. The meta-analysis revealed that MS patients have greater EPVS prevalence (odds ratio = 4.61, 95% CI = [1.84; 11.60],  $p = 0.001$ ) as well as higher EPVS counts (standardized mean difference [SMD] = 0.46, 95% CI = [0.26; 0.67],  $p < 0.001$ ) and larger volumes (SMD = 0.88, 95% CI = [0.19; 1.56],  $p = 0.01$ ) compared to controls.

**Conclusions** Available literature suggests a higher EPVS burden in MS patients compared to controls. The association of EPVS to neuroinflammatory or -degenerative pathology in MS remains inconsistent. Thus, there is currently insufficient evidence supporting EPVS as diagnostic and/or prognostic marker in MS. In order to benefit future comparisons of studies, we propose recommendations on EPVS assessment standardization in MS. PROSPERO No: CRD42019133946.

**Keywords** Multiple sclerosis · Enlarged perivascular spaces · Systematic review · Meta-analysis · Magnetic resonance imaging · Biomarker

**Electronic supplementary material** The online version of this article (<https://doi.org/10.1007/s00415-020-09971-5>) contains supplementary material, which is available to authorized users.

✉ Benjamin V. Ineichen  
ineichen@protonmail.ch

<sup>1</sup> Department of Clinical Neuroscience, Karolinska Institutet, Stockholm, Sweden

<sup>2</sup> Department of Neuroradiology, Karolinska University Hospital, Stockholm, Sweden

<sup>3</sup> Clinical Epidemiology and Biostatistics, School of Medical Sciences, Örebro University, 70185 Örebro, Sweden

<sup>4</sup> Department of Neurosurgery, Inselspital, University of Bern, Bern, Switzerland

<sup>5</sup> Center of Neurology, Academic Specialist Center, Stockholm Health Services, Stockholm, Sweden

## Introduction

Perivascular spaces surround blood vessel walls penetrating the brain parenchyma through the subarachnoid space and are mostly microscopical [43]. Perivascular spaces seem to play a potential role in the pathogenesis of neuro-inflammatory diseases such as multiple sclerosis (MS), as supported by several lines of evidence: perivascular spaces are inhabited by MHC-II presenting macrophages and dendritic cells, as well as patrolling lymphocytes (including T cells) [14, 42]. Perivascular spaces have also been proposed as lymphatic efflux pathways from the brain [29], which is devoid of lymphatic vessels and has long been considered as “immune-privileged” organ [13]. Thus, perivascular spaces seem to represent a hot spot of immune cell interaction.

This has also been corroborated using in vivo microscopy in rodents upon initiation of neuroinflammation [4].

Upon a certain size, perivascular spaces can become detectable on magnetic resonance imaging (MRI), referred to as enlarged perivascular spaces (EPVS) or Virchow-Robin spaces [45]. EPVS are detectable on T2- and on T1-weighted MR images as cerebrospinal fluid (CSF)-isointense structures which are correlated with perforating brain vessels [5]. Of note, the exact anatomical compartment of EPVS including their relation to the vascular tree is controversial [12, 16, 32].

Although few scattered perivascular spaces are an almost ubiquitous imaging finding, an increase in EPVS burden has been associated to small vessel disease [3], which increases the risk for stroke, dementia [10], and other neurodegenerative diseases [19, 39].

Accumulating evidence also suggests an association of EPVS to MS. However, as of yet there is no established role for EPVS as imaging biomarker in MS, since existing data is partly contradictory. Thus, some studies describe an association of EPVS with certain disease characteristics, others contradict these findings. Furthermore, studies show considerable methodological differences. The aim of this study was to perform a systematic review and meta-analysis on the current literature on EPVS in MS, including their correlation to other imaging features and clinical characteristics.

## Methods

We registered the study protocol in the International prospective register of systematic reviews (PROSPERO, CRD42019133946, <https://www.crd.york.ac.uk/PROSPERO/>) and used the Preferred Reporting Items for Systematic Reviews and Meta-Analysis (PRISMA) Guidelines for reporting [34].

## Search strategy

We searched for original observational studies published in full up to 26th of April 2020 in PubMed, Web of Science, and Ovid EMBASE using search terms for EPVS in conjunction with MS/neuroinflammation. See Supplementary Methods for the exact search string in each of these data bases.

## Inclusion and exclusion criteria

We included publications that reported on any outcome related to EPVS, as assessed by MRI, and their associations with any disease feature of MS in humans. Case reports were also included to the systematic review. Exclusions: animal studies, non-English articles, reviews and papers which did not include

quantitative data or papers which reported on quantitative data that were previously reported.

## Study selection and data extraction

Titles and abstracts of studies were screened for their relevance in the web-based application Rayyan by two reviewers followed by full-text screening [36]. For more detailed information on data extraction, see supplementary material.

## Quality assessment

The quality of each study was assessed against pre-defined criteria by two reviewers (Supplementary Tables 1 and 2) using QUADAS-2, the revised version of QUADAS [46].

## Data synthesis and analysis

For the meta-analysis, we used summary-level data only. As primary outcome, we assessed differences in EPVS burden between MS patients and controls. Since absolute differences in EPVS were assessed using different methods across studies, standardized mean differences (SMDs) with 95% confidence interval (CI) were reported as measure of association for continuous outcome measures. We also extracted odds ratios (ORs) with 95% CI as relative measure of association for those studies comparing the existence of EPVS in MS patients versus controls. Analyses comparing the burden of EPVS in MS patients vs. controls were stratified by unit of measurement and brain region of EPVS assessment. Secondary outcomes of our meta-analysis included disease-specific associations of EPVS with clinical and neuroimaging biomarkers in MS patients. These associations were assessed using either mean differences or ORs as described above.

For each association of interest, between-study heterogeneity was assessed using the  $I^2$  statistics [22]. SMDs and ORs were pooled using random effects models. A two-tailed  $p$  value  $< 0.05$  was considered statistically significant. All analyses were carried out using Review Manager Software Version 5.3 (Cochrane, Oxford).

## Publication bias

Publication bias was not assessed since only nine studies were included in the meta-analysis (in the pre-defined protocol, ten studies had been defined as threshold for assessing publication bias).

## Results

### Eligible publications

In total, 299 original publications were retrieved from our comprehensive data base search. After abstract and title screening, 46 studies were eligible for full-text search. After screening the full text of these studies, nine articles were included for quantitative synthesis (Fig. 1).

### General study characteristics

When pooled, the studies contained a total of 457 MS patients and 352 control subjects. All clinical MS subtypes were represented in the studies (relapsing–remitting MS [RRMS], secondary progressive MS [SPMS], primary progressive MS [PPMS]). One study also included 21 patients with clinically isolated syndrome (CIS) [17]. Table 1 summarizes the included studies assessing the role of EPVS in MS using MRI.

Two out of nine studies had a prospective design with a follow-up of up to ten years [7, 48]. Increasing age is a known contributor to the presence of EPVS in the general population [19] and previous studies have shown variations in EPVS between men and women [26]. All studies were at least matched on age and sex. EPVS have also been associated with cerebrocardiovascular disease [19, 39]. One study reported that no patient had cardiovascular risk factors [17]. Table 1 summarizes patient cohorts and methodology of the included studies.

### Methodological assessment of perivascular spaces using magnetic resonance imaging

One major difference between the studies was the difference in the static magnetic field strength of the used MR imaging system: Four studies used 1.5 T (T); one study used 2 T; three studies used 3 T; and one study used 7 T.

All studies defined EPVS as cerebrospinal fluid (CSF)-isointense punctuate structures on T1- and/or T2-weighted images, as well as their conforming path along penetrating arteries, e.g. in the semioval center or along the lentikulostriate arteries. All except one study assessed EPVS on T1- and T2-weighted images, the remaining study only used T2-weighted images to assess EPVS [7]. Acquired MR sequences per study are listed in Table 1. Most studies further report that EPVS can readily be discriminated from MS lesions or small lacunes by their hypointense appearance on fluid-attenuated inversion recovery [FLAIR] T2-weighted images, in contrast to the hyperintense appearance of MS lesions/lacunes on FLAIR T2-weighted images (Fig. 2). One study used phase-sensitive inversion recovery (PSIR) enabling enhanced T1 contrast [31], which may have resulted in higher sensitivity to detect EPVS [17].

In seven out of nine studies, two or more independent raters quantified EPVS. Interrater agreement was reported by three studies and ranged between 90 and 100% [1, 17, 48]. In two studies, only a single rater quantified EPVS.

While there was a high level of agreement on how to define EPVS, there were considerable differences in how the studies measured EPVS: all studies assessed EPVS count (manually using software packages such as MIPAV or ITK-SNAP or semi-automatic using threshold-based post-processing pipelines [48]) and three studies also used semi-quantitative rating scales for EPVS counts [1, 2, 7], either according to Heier et al. [21] or Potter et al. [38]. In addition to EPVS counts, four studies measured EPVS volume [8, 9, 17, 48]; four studies

**Fig. 1** Flow chart depicting the study selection process



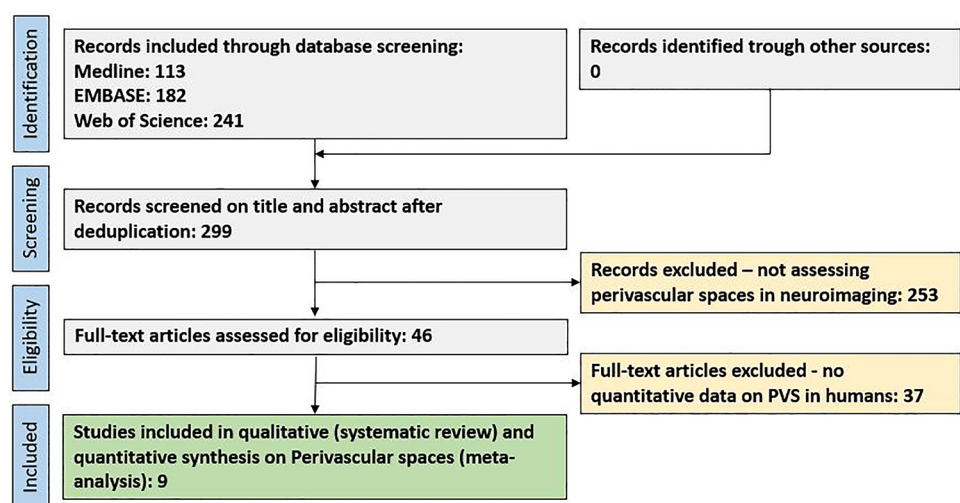

**Table 1** Summary of study methodology on perivascular spaces (PVS) in multiple sclerosis (MS), in chronological order

First author, year	Data collection and study design	MR imaging: field strength; acquired sequences	<i>N</i> (mean age, %female); EDSS; disease duration	Level of adjustment	Criterion	Method of EPVS assessment
Achiron (2002) [1]	Retrospective case-control study	2 T T1: Sagittal, axial, 3 mm T2: Coronal, axial, 3 mm Gd: +	Newly diagnosed MS patients: 71 (26.8, 66%) HC: 60 (27.2, 63%)	Age- and sex-matched controls	Definition  Region Raters Scoring	EPVS as punctuate and CSF-isointense on T1 and T2, <2 mm in diameter, conforming to the path of penetrating arteries, no mass effect  High convexity 2 Grade 0, no EPVS; grade 1, fewer than four EPVS; grade 2, four to seven EPVS; and grade 3, more than seven EPVS [21]
Wuerfel (2008) [48]	Prospective cohort study	1.5 T T1: 3D, 1 mm <sup>3</sup> T2: Axial, 3 mm T2 FLAIR: Axial, 3 mm Gd: +	RRMS: 45 (39.8, 51%) (18 patients longitudinally) HC: 30 (37.8, 53%) Mean EDSS: 2.3 Mean disease duration: 8.8 years	Age- and sex-matched controls	Definition  Region Raters Scoring	EPVS as punctuate and CSF-isointense on FLAIR and T2, conforming to the path of penetrating arteries on MPRAGE. EPVS within MS lesions excluded  Whole brain 2 Manual assessment of EPVS counts and threshold-based semi-automatic post-processing routine in the MedX3.4.3 software package [33, 37, 47] of EPVS counts and volumes
Etemadifar (2011) [15]	Retrospective case-control study	1.5 T T1: Sagittal, axial, 3 mm T2: Sagittal, axial, 3 mm T2 FLAIR: Sagittal, axial, 3 mm Gd: –	Newly diagnosed MS patients: 73 (32.3, 75.3%) HC: 73 (33.3, 75.3%)	Age- and sex-matched controls	Definition  Region Raters Scoring	EPVS as punctuate and CSF-isointense on T1, T2 and FLAIR, conforming to the path of penetrating arteries, no mass effect  High convexity, along lenticulostriate arteries, midbrain 2 EPVS counts, shape (oval, round, curvilinear) and diameter (> or <2 mm)

**Table 1** (continued)

First author, year	Data collection and study design	MR imaging: field strength; acquired sequences	N (mean age, %female); EDSS; disease duration	Level of adjustment	Criterion	Method of EPVS assessment
Al-Saeed (2012) [2]	Retrospective case-control study	1.5 T T1: Coronal, axial T2: Axial T2 FLAIR: Sagittal, axial Gd: +	Newly diagnosed MS patients: 80 Controls with headache: 80	Age- and sex-matched controls	Definition  Region  Raters  Scoring	EPVS as punctuate and CSF-isointense on T1, T2 and FLAIR, conforming to the path of penetrating arteries, no mass effect  High convexity, along lenticulostriate arteries, midbrain  N/A  Grade 0, no EPVS; grade 1, fewer than four EPVS; grade 2, four to seven EPVS; and grade 3, more than seven EPVS [21]. Dilated vs. non-dilated (> or <2 mm)
Conforti (2014) [9]	Retrospective case-control study	3 T T1: 3D, 1.2 * 1.2 * 1 mm T2: Axial, 3 mm T2 FLAIR: Axial, 3 mm FSPGR T1: 1.2 * 1, 2 * 1 mm Gd: –	MS: 40 (42.7, 70%) (inactive disease) HC: 30 (42.8, 57%) EDSS range: 1–6.5	Age- sex- and education-matched controls	Definition  Region  Raters  Scoring	EPVS as punctuate and CSF-isointense on T1, T2 and FLAIR, clearly visible on FSPGR, conforming to the path of penetrating arteries, no mass effect  Whole brain; focus on high convexity, along lenticulostriate arteries, midbrain  2  EPVS counts, area and volume – manually circumscribed with semi-automatic delineation of the contours using MIPAV

**Table 1** (continued)

First author, year	Data collection and study design	MR imaging: field strength; acquired sequences	N (mean age, %female); EDSS; disease duration	Level of adjustment	Criterion	Method of EPVS assessment
Kilsdonk (2015) [25]	Retrospective case-control study	7 T T1: 3D, 0.49 * 0.49 * 0.4 mm T2 FLAIR: 3D, 0.49 * 0.49 * 0.4 mm Gd: –	RRMS: 22 SPMS: 5 PPMS: 7 (MS: 43, 65%) HC: 11 (38.8, 45%) Mean EDSS: 4 Mean disease duration: 9.4 years	Age- and sex-matched controls	Definition  Region	EPVS as dot-like and CSF-isointense on T1, conforming to the path of penetrating arteries  a) Handknob, including EPVS in the vertex; b) crus anterior, at its widest; c) anterior commissure; and d) transition between third ventricle and aqueduct, including EPVS in the basal ganglia, and e) peduncles, at the largest interpeduncular distance, including EPVS in the midbrain
					Raters	1 (supervised)
					Scoring	EPVS counts, area and largest cross-section manually delineated on axial MPRAGE using MIPAV. Longitudinal EPVS (running in plane) were excluded
Conforti (2016) [8]	Retrospective case-control study	3 T T1: 3D, 1.2 * 1.2 * 1 mm T2: Axial, 3 mm T2 FLAIR: Axial, 3 mm FSPGR T1: 1.2 * 1, 2 * 1 mm Gd: –	RRMS with Fatigue: 82 (39.08, 70%) HC: 43 (39.63, 63%)	Age-, sex- and education-matched controls	Definition  Region	EPVS as punctuate and CSF-isointense on T1, T2 and FLAIR, clearly visible on FSPGR, conforming to the path of penetrating arteries, no mass effect  Whole brain; focus on high convexity, along lenticulostriate arteries, midbrain
					Raters	2
					Scoring	EPVS counts, area and volume – manually circumscribed with semi-automatic delineation of the contours using MIPAV

**Table 1** (continued)

First author, year	Data collection and study design	MR imaging: field strength; acquired sequences	N (mean age, %female); EDSS; disease duration	Level of adjustment	Criterion	Method of EPVS assessment
Favaretto (2017) [17]	Retrospective case-control study	3 T T1: 3D, 1 mm <sup>3</sup> T2 FLAIR: 3D, 1 mm <sup>3</sup> PSIR: 1 * 1 * 3 mm Gd: +	CIS: 21 (36.3, 76%) RRMS: 15 (35.3, 47%) Progressive MS: 7 (41.3, 57%) HC: 10 (33.0, 60%) Mean EDSS <sub>RRMS</sub> : 2.2 Mean EDSS <sub>PMS</sub> : 6 Mean disease duration <sub>RRMS</sub> : 8.7 years Mean disease duration <sub>PMS</sub> : 13.9 years	Age- and sex-matched controls. Patients without cardiovascular risk factors	Definition  Region  Raters  Scoring	EPVS as punctuate and CSF-isointense on T1, FLAIR and PSIR, conforming to the path of penetrating arteries  Whole brain  3  EPVS counts and volume by manual segmentation in ITK-SNAP. EPVS enlargement (> 2 mm or > 2 mm <sup>3</sup> )  Small, sharply-delineated structured with CSF-isointensity measuring < 3 mm in cross-sectional diameter; following the course of perforating vessels [36]
Cavallari (2018) [7]	Retrospective case-control study (from prospective cohort)	1.5 T T2: Axial, 3 mm Gd: +	10-year follow-up: MS patients with disease-worsening: 30 (median 50, 80%) MS patients without disease-worsening: 30 (48, 80%) HC: 15	Age-, sex-, ethnicity-, disease duration- and EDSS-matched controls (patients with vs. without disease-worsening). Multivariate analysis adjusted for age, sex, disease duration and baseline EDSS	Definition  Region  Raters  Scoring	High convexity, along lenticulostriate arteries, midbrain  1  Counts and Potter rating scale: 0 = none, 1 = 1–10 EPVS, 2 = 11–20 EPVS, 3 = 21–40 EPVS, 4 = > 40 EPVS per region [36]

EDSS expanded disability status scale, EPVS enlarged perivascular spaces, FLAIR fluid-attenuated inversion recovery, FSPGR fast spoiled gradient echo, Gd gadolinium, HC healthy control, MPRAGE magnetization-prepared rapid acquisition with gradient echo, MR magnetic resonance, MS multiple sclerosis, PD proton density, PSIR phase-sensitive inversion recovery, PMS progressive multiple sclerosis, RRMS relapsing–remitting multiple sclerosis





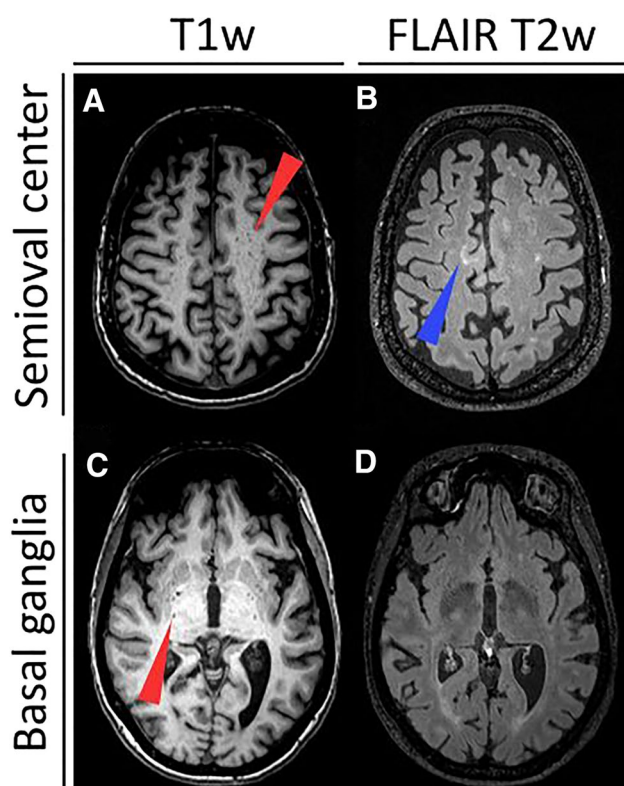

**Fig. 2** Enlarged perivascular spaces (EPVS) are readily detectable on T1- and fluid-attenuated inversion recovery (FLAIR) T2-weighted (T1w, T2w) magnetic resonance imaging (MRI) as cerebrospinal fluid-isointense punctuate structures (red arrowheads) in the semioval center (**a** and **b**) and in the basal ganglia (**c** and **d**). In contrast, multiple sclerosis lesions appear hyperintense on FLAIR T2-weighted images (blue arrowhead in **b**)

categorized EPVS as dilated or non-dilated (using a threshold of 2 mm or  $2 \text{ mm}^3$ ) [2, 8, 15, 17]; three studies measured the EPVS area on representative axial slices [8, 9, 25]; two studies either excluded EPVS  $> 2 \text{ mm}$  [1] or  $< 2 \text{ mm}$  [17]; and one study assessed the shape of EPVS (round, oval or curvilinear) [15].

The anatomical location of EPVS assessment also varied across studies. Three characteristic locations for EPVS assessment have been proposed—along the lenticulostriate arteries, semioval center and brain stem [28]. Four studies assessed EPVS in these locations [2, 7, 8, 15]; one study further sub-categorized these three locations into a total of five different locations [25]. Three studies quantified EPVS in the whole brain without reporting area-specific-counts [9, 17, 48] and one study only assessed EPVS in the semioval center [1].

### Differences in enlarged perivascular spaces comparing MS patients to controls

We retrieved ORs for whole brain EPVS from six studies comparing MS patients to controls (including a total of 360

MS patients and 232 controls). Data from two studies could not be included in our meta-analysis due to non-estimable ORs [7, 25]. According to our meta-analysis, whole brain EPVS were more common in MS patients than in controls (OR 4.61, 95% CI [1.84; 11.60],  $p=0.001$ , Fig. 3a). There was, however, substantial heterogeneity between studies assessing whole brain EPVS ( $I^2=72\%$ ) [23]. In stratified analyses by brain region a similar trend of association between EPVS and MS was found for studies assessing EPVS in the brain stem ( $p=0.054$ , Fig. 3d), whereas no strong evidence of an association was observed in studies assessing EPVS in the semioval center (Fig. 3b) and basal ganglia (Fig. 3c). Also, between-study heterogeneity was substantial among studies assessing EPVS in the semioval center.

A total of six studies assessed absolute differences in EPVS outcome measures between MS patients and controls. Results of these analyses, stratified by unit of measurement (i.e. area, volume, count) are summarized in Fig. 4. Overall, a similar pattern of association was observed for each unit of measurement, with SMDs not being different in these analyses, even though the SMD for EPVS area was only borderline significant. I.e. compared to controls, MS patients had a larger EPVS volume (SMD = 0.88, 95% CI = [0.19; 1.56]), area (SMD = 0.79, 95% CI = [− 0.03; 1.60]) and count (SMD = 0.46, 95% CI = [0.26; 0.67]), with the latter being consistent with the whole brain ORs observed.

Studies examining associations of EPVS with MRI brain volume or lesion measures did not yield sufficient numbers for meta-analysis, and these results are therefore summarized individually below.

### Associations of enlarged perivascular spaces with clinical and imaging determinants in MS patients

#### Age

Two studies investigated the contribution of ageing to EPVS in MS: one study found an increase in EPVS counts in MS patients with increasing age [25] whereas the other only found such an association in the control group [48].

#### Sex

One study reported that male sex is a positive contributor to EPVS numbers in the semioval center in MS patients [15]. No such difference was observed in the control group.

#### Clinical outcomes

Five studies assessed the association between EPVS and physical disability, measured either by expanded disability



## A Enlarged perivascular spaces - whole brain



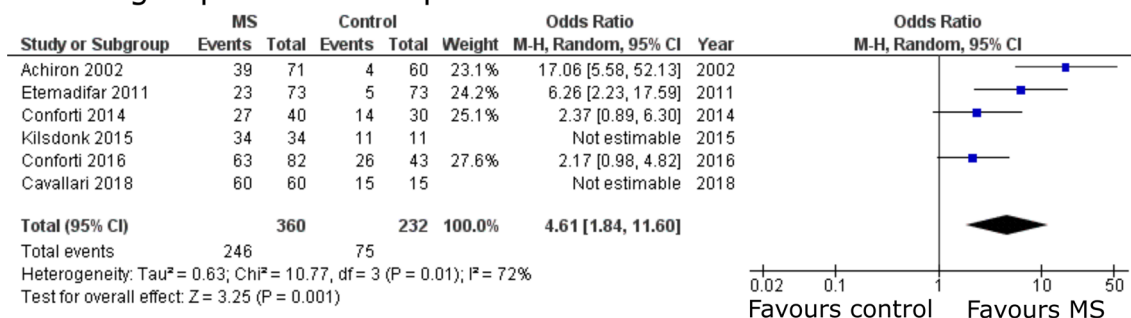

## B Enlarged perivascular spaces - semioval center



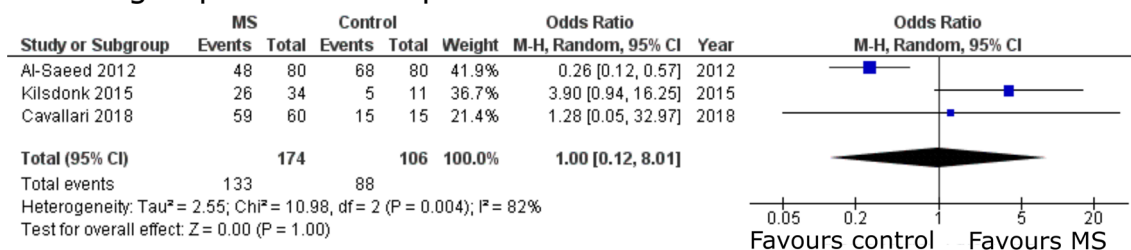

## C Enlarged perivascular spaces - basal ganglia



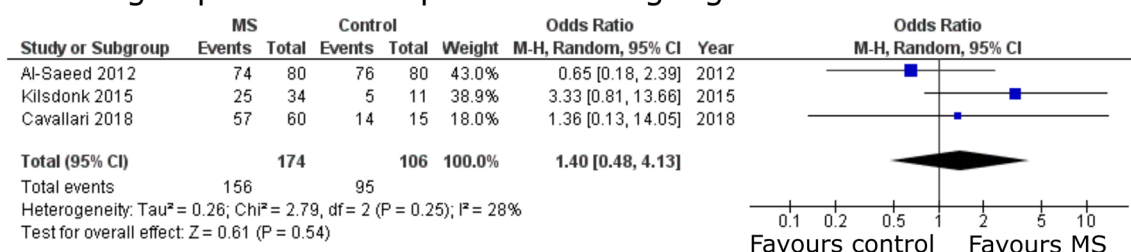

## D Enlarged perivascular spaces - brain stem



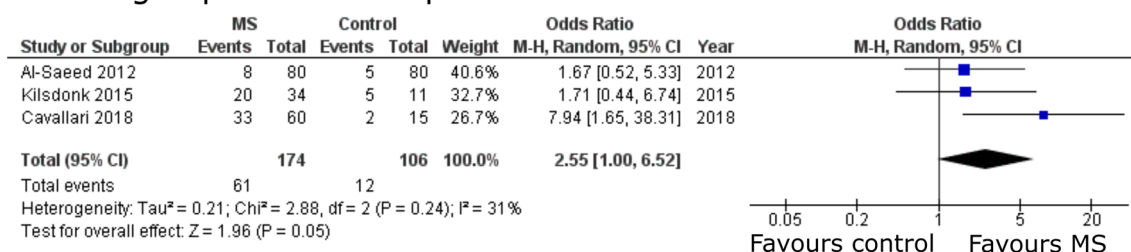

**Fig. 3** Pooled analyses of studies comparing the odds of enlarged perivascular spaces (EPVS) in multiple sclerosis (MS) patients versus controls. Odds ratios (ORs) for EPVS comparing MS patients to controls were extracted and pooled using the random effects Mantel-Haenszel method. Pooled analyses were stratified by brain region of

EPVS assessment: **a** whole brain, **b** semioval center, **c** basal ganglia and **d** brain stem. Of note, odds ratios were not estimable in two studies assessing whole brain EPVS as EPVS in these studies were detected in all MS patients and controls [7, 25]. *CI* confidence interval, *df* degrees of freedom, *M-H* Mantel-Haenszel

status scale (EDSS) [9, 17, 25, 48] or general neurological disability [1]—none of these found an association of EPVS with physical disability. One study found a positive trend ( $p = 0.051$ ) between EPVS number and fatigue [8], as measured by the fatigue severity scale (FSS) [27]. This analysis was, however, not adjusted for age, sex or MS disease features. Another study found a positive correlation

between dilated EPVS ( $> 2$  mm) and cognitive decline in MS [17], again without adjustment for potential confounding factors.

## A Enlarged perivascular space area



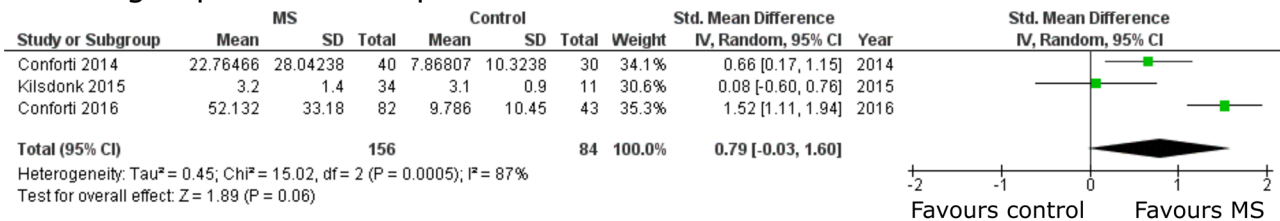

## B Enlarged perivascular space volume



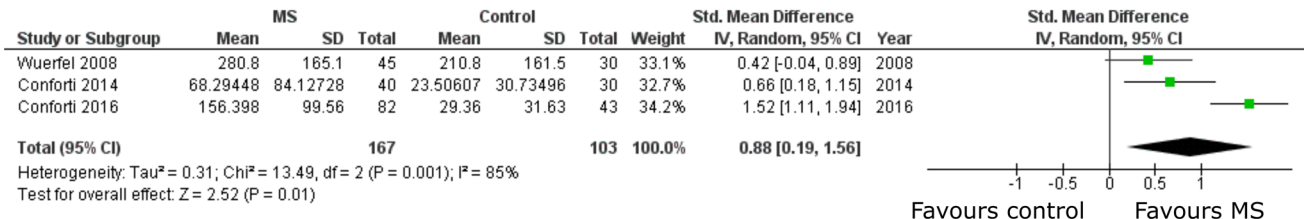

## C Enlarged perivascular space number



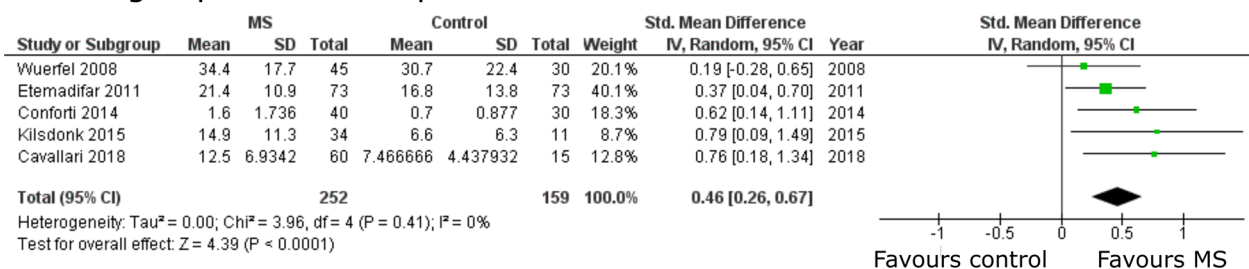

**Fig. 4** Pooled analyses of studies assessing absolute differences in enlarged perivascular spaces (EPVS) comparing MS patients to controls. Standardized mean differences were pooled using the random effects inverse-variance weighted method. Pooled analyses were

stratified by unit of measurement: **a** EPVS area, **b** EPVS volume and **c** EPVS count. *CI* confidence interval, *df* degrees of freedom, *IV* inverse variance weighted

## Imaging outcomes

Studies assessing the association of EPVS with gadolinium (Gd) contrast-enhancing MRI lesions are conflicting. The first study investigating the association with Gd-enhancing MRI lesions in MS patients was by Achiron and Faibel [1]. In their retrospective study consisting of 71 newly diagnosed MS patients, no association between EPVS counts and Gd-enhancing lesions was observed. Another retrospective study including 43 MS patients corroborated these findings showing no association between EPVS count and volume with Gd-enhancing lesions [17]. In contrast, however, a prospective study including 45 MS patients, with longitudinal follow-up of 18 MS patients for 12 months found a larger EPVS volume and a higher EPVS counts accompanying the occurrence of new Gd-enhancing lesions [48]. Yet, four studies consistently report the absence of an association between EPVS counts/volumes and T2 lesions [17, 25], two of which used a prospective design [7, 48].

The association of EPVS with brain atrophy has been assessed in six out of nine studies. Five out of six studies did not find an association between EPVS and brain volumetry [7–9, 17, 48]. In all these studies, brain volumes have been computed using the package SIENAX from the software FSL [24]. One study including 34 MS patients and 11 healthy controls did, however, detect an association between EPVS and supratentorial brain fraction as computed by the surface-based software FreeSurfer [18]. Notably, it is the only study employing supratentorial brain fraction as outcome. All other studies used whole brain parenchymal fraction (BPF) [40], defined as the ratio of total brain parenchymal volume to the total intracranial volume, as the volumetric outcome. Moreover, the study by Kilsdonk and colleagues employed by far the highest MRI field strength (7 T) for the image acquisition and should thus have a very high EPVS detection sensitivity [25].

## Discussion

### Main findings

In the nine studies included in our systematic review, we found considerable methodological differences between the studies hampering direct comparisons. In particular, this involved the MRI acquisition ( $B_0$  field strength, imaging protocol) and the methodology for EPVS quantification (location, EPVS count vs. volume vs. area). Nevertheless, our meta-analysis of these nine studies showed that overall EPVS are more frequently observed in MS patients than in control subjects. Moreover, MS patients display higher EPVS counts and larger EPVS volumes compared to control subjects.

### Findings in the context of existing evidence

The role of EPVS in the MS pathophysiology remains poorly elucidated, in part due to inconsistent evidence. Of note, the exact anatomical definition of EPVS is also still a matter of debate [12]. This includes the content of EPVS: the scarce available evidence assessing the location of EPVS within the vascular tree indicates a correlation of EPVS with arterioles but not venules [5, 6]. However, this needs further elucidation. While EPVS are not specific for MS, our meta-analysis indicates that MS patients have higher EPVS volumes and counts compared to controls. The higher prevalence of EPVS in MS patients could hint towards disturbances in CNS fluid drainage and/or excess fluid leakage from the vasculature [35, 44]. However, it should be noted, that given the design of most of the studies included in this meta-analysis (i.e. mostly case control studies with retrospective data collection), the temporality of the association with EPVS presence and size could not reliably be addressed. Hence, it is unclear whether EPVS burden is a potential risk factor for MS, or merely represents an epiphenomenon of the disease process. From a clinical point of view, findings from this review suggest a potential prognostic value of EPVS. However, since the independent predictive value and discriminatory power of EPVS has not been addressed in studies to date, this requires further investigation.

Notably, the only study reporting an association of EPVS counts to brain atrophy used the highest applied MRI field strength (7 T) and estimated supratentorial brain fraction via the software FreeSurfer [25] in contrast to studies which were not able to reproduce this association [7–9, 17, 48]. It has been shown previously that these mentioned factors can contribute considerably to differences in brain volumetry measures [20, 30]. From a pathophysiological viewpoint, the enlargement of perivascular spaces in MS (and other

neurodegenerative disorders) could represent a local ex vacuo dilatation.

The association of EPVS to Gd-enhancing lesions is another matter of debate: one study with a prospective design demonstrated an association of EPVS volume and number to contrast-enhancing lesions thereby establishing EPVS as marker for ongoing neuroinflammation [48]. The authors speculated that local infiltration of immune cells as a perivascular cuff may lead to an enlargement of individual EPVS. Two studies did, however, not confirm these findings [1], only one associating EPVS volume (and not number) to contrast-enhancing lesions though [17].

The included studies used similar criteria to define EPVS, namely CSF-isointensity on T1- and T2-weighted images without mass effect. Nevertheless, the studies used a plethora of different EPVS characteristics and clinical/imaging outcome measures. EPVS outcome measures included semi-quantitative rating scales [21, 38], counts, volumes, areas, diameters, or shapes. Some studies also only included EPVS above or below a certain diameter (2 mm as most commonly used cut-off). Similarly, a variety of different methods to assess imaging outcomes including brain atrophy or lesion measures were used by the studies (manual segmentation, semi-automated or fully automated approaches).

### Limitations

Our study has a few limitations: (1) for most outcomes, only few studies could be included in our meta-analysis. This reflects the substantial methodological differences between the studies. (2) The presence of substantial heterogeneity between studies precluded the ability to explore sources of this heterogeneity using subgroup analyses. (3) For EPVS frequency between MS patients and control subjects, the OR was not estimatable in two studies in which EPVS were apparent in all patients and controls. Thus, the association of EPVS with MS might have been overestimated when pooling ORs; however, results for differences in EPVS count (which is an equivalent outcome measure) were similar to those observed for ORs, corroborating the presence of a positive association between EPVS and MS. (4) EPVS have consistently been associated to cerebrovascular disease and neurodegeneration [19, 39]. Yet, only one of the included studies reported that patients had no cardiovascular risk factors [17]. Nevertheless, the mean age of the MS patient cohorts was presumably prior to relevant cerebrocardiovascular and neurodegenerative disease onset.

In order to better define the role of EPVS as imaging biomarker, more studies with prospective design are required to minimize potential bias, which is apparent in some of the included studies. Standardization of EPVS measurement, not

least to emend comparability between studies, is another requirement.

## Recommendations

To foster reliability and comparability of future studies, we recommend the following routine for EPVS imaging in MS: (1) the imaging protocol should include both a T1- and T2-weighted sequence, (2) at least 2 raters should independently assess EPVS, and (3) EPVS should not only be quantified in the whole brain, but also in different brain regions (semioval center, basal ganglia and brain stem). It is also noteworthy that several promising automated methods to quantify EPVS have been proposed whose future application will further increase reliability and comparability of studies [11, 41]. Finally, assessing the shape of EPVS should also be considered since different EPVS characteristics might reflect different underlying pathologies. Of note, the EPVS characteristics which define its role as imaging biomarker does not necessarily need to be similar for different diseases, e.g. between primary neurodegenerative and neuroinflammatory disorders such as MS—in MS, measuring the diameter of EPVS might better reflect a local accumulation of immune cells whereas increasing EPVS numbers might better reflect an ongoing widespread ex vacuo atrophy in cognitive decline.

## Conclusions

This meta-analysis is the first to report at an aggregated level that the prevalence of EPVS is higher in MS patients, with higher EPVS burden compared to controls. This supports a potential role of EPVS in MS etiopathogenesis and its use as marker with prognostic potential. The role of EPVS as disease severity biomarker remains uncertain, however, not least to considerable methodological differences between studies as well as the limited number of studies addressing the role of EPVS as potential prognosticator. Standardization of EPVS assessment will improve future comparability between studies. Finally, studies on correlation between MRI EPVS and underlying histopathology could offer valuable clues on the role of EPVS in MS.

**Acknowledgements** Open access funding provided by Karolinska Institute. We cordially thank Gunbrit Knutssön and Susanne Gustafsson for competent help with the comprehensive medical library data base search. We are grateful for funding from the Swiss National Science Foundation (to BVI) and Region Stockholm (to TG). We thank Leo Ornstein for help with data analysis.

**Author contributions** BVI conceived the study; TG, SN and BVI wrote the manuscript; BVI performed the meta-analysis; FP, TM, JSB, MH and TG supported data interpretation and provided critical input on the manuscript.

**Funding** This work was supported by grants of the Swiss National Science Foundation (Grant Nr. P400PM\_183884 to BVI) and the Region of Stockholm (Grant Nr. 20180660 to TG). Role of the sponsor: The Swiss National Science Foundation had no role in study design, data collection and analysis, decision to publish, or preparation of the manuscript.

**Data availability** Data available from the authors upon request.

## Compliance with ethical standards

**Conflicts of interest** The authors declare no conflict of interest related to this study.

**Ethical approval** Not applicable.

**Open Access** This article is licensed under a Creative Commons Attribution 4.0 International License, which permits use, sharing, adaptation, distribution and reproduction in any medium or format, as long as you give appropriate credit to the original author(s) and the source, provide a link to the Creative Commons licence, and indicate if changes were made. The images or other third party material in this article are included in the article's Creative Commons licence, unless indicated otherwise in a credit line to the material. If material is not included in the article's Creative Commons licence and your intended use is not permitted by statutory regulation or exceeds the permitted use, you will need to obtain permission directly from the copyright holder. To view a copy of this licence, visit <http://creativecommons.org/licenses/by/4.0/>.

## References

1. Achiron A, Faibel M (2002) Sandlike appearance of Virchow-Robin spaces in early multiple sclerosis: a novel neuroradiologic marker. *AJNR Am J Neuroradiol* 23:376–380
2. Al-Saeed O, Athyal R, Ismail M, Sheikh M (2012) Significance of Virchow-Robin spaces in patients newly diagnosed with multiple sclerosis: a case-control study in an Arab population. *Med Princ Pract Int J Kuwait Univ Health Sci Centre* 21:447–451
3. Aribisala BS, Wiseman S, Morris Z, Valdes-Hernandez MC, Royle NA, Maniega SM, Gow AJ, Corley J, Bastin ME, Starr J, Deary IJ, Wardlaw JM (2014) Circulating inflammatory markers are associated with magnetic resonance imaging-visible perivascular spaces but not directly with white matter hyperintensities. *Stroke J Cereb Circ* 45:605–607
4. Bartholomaeus I, Kawakami N, Odoardi F, Schlager C, Miljkovic D, Ellwart JW, Klinkert WE, Flugel-Koch C, Issekutz TB, Wekerle H, Flugel A (2009) Effector T cell interactions with meningeal vascular structures in nascent autoimmune CNS lesions. *Nature* 462:94–98
5. Bouvy WH, Biessels GJ, Kuijf HJ, Kappelle LJ, Luijten PR, Zwanenburg JJ (2014) Visualization of perivascular spaces and perforating arteries with 7 T magnetic resonance imaging. *Invest Radiol* 49:307–313
6. Braffman BH, Zimmerman RA, Trojanowski JQ, Gonatas NK, Hickey WF, Schlaepfer WW (1988) Brain MR: pathologic

- correlation with gross and histopathology. 1. Lacunar infarction and Virchow-Robin spaces. *Am J Roentgenol* 151:551–558
7. Cavallari M, Egorova S, Healy BC, Palotai M, Prieto JC, Polgar-Turcsanyi M, Tauhid S, Anderson M, Glanz B, Chitnis T, Guttman CRG (2018) Evaluating the association between enlarged perivascular spaces and disease worsening in multiple sclerosis. *J Neuroimaging* 28:273–277
  8. Conforti R, Cirillo M, Sardaro A, Caiazzo G, Negro A, Paccone A, Sacco R, Sparaco M, Gallo A, Lavorgna L, Tedeschi G, Cirillo S (2016) Dilated perivascular spaces and fatigue: is there a link? Magnetic resonance retrospective 3 Tesla study. *Neuroradiology* 58:859–866
  9. Conforti R, Cirillo M, Saturnino PP, Gallo A, Sacco R, Negro A, Paccone A, Caiazzo G, Bisecco A, Bonavita S, Cirillo S (2014) Dilated Virchow-Robin spaces and multiple sclerosis: 3 T magnetic resonance study. *Radiol Med* 119:408–414
  10. Debette S, Schilling S, Duperron MG, Larsson SC, Markus HS (2019) clinical significance of magnetic resonance imaging markers of vascular brain injury: a systematic review and meta-analysis. *JAMA Neurol* 76:81–94
  11. Dubost F, Yilmaz P, Adams H, Bortsova G, Ikram MA, Niessen W, Vernooij M, de Bruijne M (2019) Enlarged perivascular spaces in brain MRI: automated quantification in four regions. *NeuroImage* 185:534–544
  12. Engelhardt B (2018) Cluster: barriers of the central nervous system. *Acta Neuropathol* 135:307–310
  13. Engelhardt B, Vajkoczy P, Weller RO (2017) The movers and shapers in immune privilege of the CNS. *Nat Immunol* 18:123–131
  14. Esiri MM, Gay D (1990) Immunological and neuropathological significance of the Virchow-Robin space. *J Neurol Sci* 100:3–8
  15. Etemadifar M, Hekmatnia A, Tayari N, Kazemi M, Ghazavi A, Akbari M, Maghzi AH (2011) Features of Virchow-Robin spaces in newly diagnosed multiple sclerosis patients. *Eur J Radiol* 80:e104–108
  16. Faghhi MM, Sharp MK (2018) Is bulk flow plausible in perivascular, paravascular and paravenous channels? *Fluids Barriers CNS* 15:17
  17. Favaretto A, Lazzarotto A, Riccardi A, Pravato S, Margoni M, Causin F, Anglani MG, Seppi D, Poggiali D, Gallo P (2017) Enlarged Virchow Robin spaces associate with cognitive decline in multiple sclerosis. *PLoS ONE* 12:e0185626
  18. Fischl B (2012) FreeSurfer. *NeuroImage* 62:774–781
  19. Francis F, Ballerini L, Wardlaw JM (2019) Perivascular spaces and their associations with risk factors, clinical disorders and neuroimaging features: a systematic review and meta-analysis. *Int J Stroke* 14(4):359–371
  20. Guo C, Ferreira D, Fink K, Westman E, Granberg T (2019) Repeatability and reproducibility of FreeSurfer, FSL-SIENAX and SPM brain volumetric measurements and the effect of lesion filling in multiple sclerosis. *Eur Radiol* 29:1355–1364
  21. Heier LA, Bauer CJ, Schwartz L, Zimmerman RD, Morgello S, Deck MD (1989) Large Virchow-Robin spaces: MR-clinical correlation. *AJNR Am J Neuroradiol* 10:929–936
  22. Higgins JP, Thompson SG (2002) Quantifying heterogeneity in a meta-analysis. *Stat Med* 21:1539–1558
  23. Higgins JP, Thompson SG, Deeks JJ, Altman DG (2003) Measuring inconsistency in meta-analyses. *BMJ* 327:557–560
  24. Jenkinson M, Beckmann CF, Behrens TE, Woolrich MW, Smith SM (2012) Fsl. *NeuroImage* 62:782–790
  25. Kilsdonk ID, Steenwijk MD, Pouwels PJ, Zwanenburg JJ, Visser F, Luijten PR, Geurts J, Barkhof F, Wattjes MP (2015) Perivascular spaces in MS patients at 7 Tesla MRI: a marker of neurodegeneration? *Mult Scler (Houndmills, Basingstoke, England)* 21:155–162
  26. Koo HW, Oh M, Kang HK, Park YK, Lee BJ, Han SR, Yoon SW, Choi CY, Sohn MJ, Lee CH (2019) High-degree centrum semiovale-perivascular spaces are associated with development of subdural fluid in mild traumatic brain injury. *PLoS ONE* 14:e0221788
  27. Krupp LB, LaRocca NG, Muir-Nash J, Steinberg AD (1989) The fatigue severity scale. Application to patients with multiple sclerosis and systemic lupus erythematosus. *Arch Neurol* 46:1121–1123
  28. Kwee RM, Kwee TC (2007) Virchow-Robin spaces at MR imaging. *Radiographics* 27:1071–1086
  29. Louveau A, Plog BA, Antila S, Alitalo K, Nedergaard M, Kipnis J (2017) Understanding the functions and relationships of the glymphatic system and meningeal lymphatics. *J Clin Invest* 127:3210–3219
  30. Lysandropoulos AP, Absil J, Metens T, Mavrouidakis N, Guisset F, Van Vlierberghe E, Smeets D, David P, Maertens A, Van Hecke W (2016) Quantifying brain volumes for Multiple Sclerosis patients follow-up in clinical practice—comparison of 1.5 and 3 Tesla magnetic resonance imaging. *Brain Behav* 6:00422
  31. Ma J (2005) Multislice and multicoil phase-sensitive inversion-recovery imaging. *Magn Reson Med* 53:904–910
  32. MacGregor Sharp M, Bulters D, Brandner S, Holton J, Verma A, Werring DJ, Carare RO (2019) The fine anatomy of the perivascular compartment in the human brain: relevance to dilated perivascular spaces in cerebral amyloid angiopathy. *Neuropathol Appl Neurobiol* 45:305–308
  33. Makale M, Solomon J, Patronas NJ, Danek A, Butman JA, Grafman J (2002) Quantification of brain lesions using interactive automated software. *Behav Res Methods Instrum Comput* 34:6–18
  34. Moher D, Shamseer L, Clarke M, Ghersi D, Liberati A, Petticrew M, Shekelle P, Stewart LA (2015) Preferred reporting items for systematic review and meta-analysis protocols (PRISMA-P) 2015 statement. *Syst Rev* 4:1
  35. Nation DA, Sweeney MD, Montagne A, Sagare AP, D'Orazio LM, Pachicano M, Sepehrband F, Nelson AR, Buennagel DP, Harrington MG (2019) Blood–brain barrier breakdown is an early biomarker of human cognitive dysfunction. *Nat Med* 25:270–276
  36. Ouzzani M, Hammady H, Fedorowicz Z, Elmagarmid A (2016) Rayyan—a web and mobile app for systematic reviews. *Syst Rev* 5:210
  37. Paul F, Waiczies S, Wuerfel J, Bellmann-Strobl J, Dorr J, Waiczies H, Haertle M, Wernecke KD, Volk HD, Aktas O, Zipp F (2008) Oral high-dose atorvastatin treatment in relapsing-remitting multiple sclerosis. *PLoS ONE* 3:e1928
  38. Potter GM, Chappell FM, Morris Z, Wardlaw JM (2015) Cerebral perivascular spaces visible on magnetic resonance imaging: development of a qualitative rating scale and its observer reliability. *Cerebrovasc Dis (Basel, Switzerland)* 39:224–231
  39. Ramirez J, Berezu C, McNeely AA, Gao F, McLaurin J, Black SE (2016) Imaging the perivascular space as a potential biomarker of neurovascular and neurodegenerative diseases. *Cell Mol Neurobiol* 36:289–299
  40. Rudick RA, Fisher E, Lee JC, Simon J, Jacobs L (1999) Use of the brain parenchymal fraction to measure whole brain atrophy in relapsing-remitting MS. *Mult Scler Collab Res Group Neurol* 53:1698–1704
  41. Schwartz DL, Boespflug EL, Lahna DL, Pollock J, Roese NE, Silbert LC (2019) Autoidentification of perivascular spaces in white matter using clinical field strength T(1) and FLAIR MR imaging. *NeuroImage* 202:116126
  42. Vos CM, Geurts JJ, Montagne L, van Haastert ES, Bo L, van der Valk P, Barkhof F, de Vries HE (2005) Blood-brain barrier alterations in both focal and diffuse abnormalities on postmortem MRI in multiple sclerosis. *Neurobiol Dis* 20:953–960
  43. Wardlaw JM, Benveniste H, Nedergaard M, Zlokovic BV, Mestre H, Lee H, Doubal FN, Brown R, Ramirez J, MacIntosh BJ, Tannenbaum A, Ballerini L, Rungta RL, Boido D, Sweeney M,

- Montagne A, Charpak S, Joutel A, Smith KJ, Black SE (2020) Perivascular spaces in the brain: anatomy, physiology and pathology. *Nat Rev Neurol* 2020:1–7
44. Wardlaw JM, Doubal F, Armitage P, Chappell F, Carpenter T, Muñoz Maniega S, Farrall A, Sudlow C, Dennis M, Dhillon B (2009) Lacunar stroke is associated with diffuse blood–brain barrier dysfunction. *Ann Neurol* 65:194–202
  45. Wardlaw JM, Smith EE, Biessels GJ, Cordonnier C, Fazekas F, Frayne R, Lindley RI, O’Brien JT, Barkhof F, Benavente OR, Black SE, Brayne C, Breteler M, Chabriat H, Decarli C, de Leeuw FE, Doubal F, Duering M, Fox NC, Greenberg S, Hachinski V, Kilimann I, Mok V, Oostenbrugge R, Pantoni L, Speck O, Stephan BC, Teipel S, Viswanathan A, Werring D, Chen C, Smith C, van Buchem M, Norrving B, Gorelick PB, Dichgans M (2013) Neuroimaging standards for research into small vessel disease and its contribution to ageing and neurodegeneration. *Lancet Neurol* 12:822–838
  46. Whiting PF, Rutjes AW, Westwood ME, Mallett S, Deeks JJ, Reitsma JB, Leeflang MM, Sterne JA, Bossuyt PM (2011) QUADAS-2: a revised tool for the quality assessment of diagnostic accuracy studies. *Ann Intern Med* 155:529–536
  47. Wuerfel J, Bellmann-Strobl J, Brunecker P, Aktas O, McFarland H, Villringer A, Zipp F (2004) Changes in cerebral perfusion precede plaque formation in multiple sclerosis: a longitudinal perfusion MRI study. *Brain J Neurol* 127:111–119
  48. Wuerfel J, Haertle M, Waiczies H, Tysiak E, Bechmann I, Wernecke KD, Zipp F, Paul F (2008) Perivascular spaces–MRI marker of inflammatory activity in the brain? *Brain J neurol* 131:2332–2340