



# Total cavopulmonary connection with a new restorative vascular graft: results at 2 years

Leo Bockeria<sup>1</sup>, Thierry Carrel<sup>2</sup>, Anais Lemaire<sup>3</sup>, Vladimir Makarenko<sup>1</sup>, Alex Kim<sup>1</sup>, Konstantin Shatalov<sup>1</sup>, Martijn Cox<sup>4</sup>, Oleg Svanidze<sup>4</sup>

<sup>1</sup>Department of Cardiovascular Surgery, Bakulev Center, Moscow, Russia; <sup>2</sup>Department of Cardiovascular Surgery, University of Bern, Bern, Switzerland; <sup>3</sup>Baxter SAS, Advanced Surgery, Guyancourt, France; <sup>4</sup>Xeltis BV, Eindhoven, The Netherlands

**Contributions:** (I) Conception and design: L Bockeria, T Carrel, M Cox, O Svanidze; (II) Administrative support: T Carrel, A Lemaire, M Cox, O Svanidze; (III) Provision of study materials or patients: L Bockeria, A Lemaire, V Makarenko, A Kim, K Shatalov, M Cox, O Svanidze; (IV) Collection and assembly of data: L Bockeria, V Makarenko, A Kim, K Shatalov; (V) Data analysis and interpretation: T Carrel, A Lemaire, M Cox, O Svanidze; (VI) Manuscript writing: All authors; (VII) Final approval: All authors.

**Correspondence to:** Thierry Carrel, MD. Department of Cardiovascular Surgery, University Hospital, University of Bern, CH-3010 Bern, Switzerland. Email: thierry.carrel@insel.ch.

**Background:** To present a 2-year follow-up regarding safety and hemodynamic performance of a new restorative vascular graft used as extracardiac cavo-pulmonary connection in patients with univentricular congenital heart malformations.

**Methods:** The graft was implanted in five patients (aged 4–12 years) as extracardiac connection between the inferior vena cava and the pulmonary artery. The conduit consists of a bioabsorbable polymer-based implant able to generate endogenous tissue restoration leading to a fully functional neo-vessel while the polymer progressively absorbs. All patients have reached more than 24 months following surgery and underwent echocardiography and magnetic resonance imaging.

**Results:** All patients are doing well at 24 months follow-up, with no graft-related serious adverse events. Transthoracic echocardiography demonstrated adequate function of the conduit in all patients while magnetic resonance imaging showed anatomical and functional stability of the restorative grafts.

**Conclusions:** The new restorative conduit has been successfully used for the second step of the Fontan procedure as extracardiac total cavopulmonary connection. The results are promising because they suggest that complete transformation of a bioabsorbable polymer and replacement through endogenous tissue may represent a major advantage in the treatment of congenital heart disease patients. Further monitoring will allow to evaluate the long-term behavior of this new graft, in terms of clinical and hemodynamic performance, thrombogenicity and ability to grow.

**Keywords:** Extracardiac conduit; congenital heart disease; endogenous tissue restoration; bioabsorbable polymer; Fontan procedure; restorative vascular graft

Submitted Feb 13, 2019. Accepted for publication Nov 19, 2019.

doi: 10.21037/jtd-19-739

View this article at: <http://dx.doi.org/10.21037/jtd-19-739>

## Introduction

The Fontan procedure using a total cavopulmonary connection is the most common procedure performed to treat complex congenital cardiac defects not amendable to biventricular repair (1-3). Despite the palliative nature of the Fontan procedure, good long-term results have been

reported in patients with ideal hemodynamics conditions, with a 20-year survival around 74% (4). However, substantial morbidity and mortality have been described, often related to thromboembolic complications and narrowing of the conduits used (5), because the currently available materials are prone to chronic inflammation and

they are unable to grow. To overcome these limitations, several groups are working on various biocompatible materials with growth potential, using pediculated autologous pericardial roll or tissue-engineered vascular graft using autologous cells and biodegradable scaffolds (6,7).

In the present paper, we report on the 2-year results of a small series of patients who received a new vascular graft based on a bioabsorbable restorative polymer matrix. Early postoperative results were reported in 2016 (8).

## Methods

A prospective human clinical investigation to assess the safety and performance of this vascular graft (Xeltis AG, Zurich, Switzerland) was started on a single center, the Bakoulev Center for Cardiovascular Surgery in Moscow, Russian Federation. The study was conducted in accordance with the Declaration of Helsinki (as revised in 2013). The study was approved by the institutional ethics/committee (Clinicaltrials.gov number, NCT02377674), and informed consent was taken from all the patients.

Safety of the device was evaluated by monitoring all graft-related post-operative complications that required redo-surgery, any catheter intervention or which lead to death. Clinical and hemodynamic performance of this conduit was evaluated by analyzing the incidence of loss of functionality requiring intervention.

Five patients (3 males and 2 females) had all underwent a previous bidirectional Glenn shunt, 3 had coiling of aortopulmonary collaterals, and 1 received a modified Blalock Taussig shunt. Average age of the patients at implantation was  $6.2 \pm 2.9$  years (range, 4–12 years), with an average body mass index of  $14.5 \pm 2.1$  kg/m<sup>2</sup>.

Initial diagnosis was tricuspid valve atresia in 3 and hypoplastic left heart syndrome in 2 patients. All patients underwent preoperative cardiac catheterization with hemodynamic evaluation (e.g., direct pulmonary pressure assessment).

Graft implantation between the inferior vena cava and the right pulmonary artery as an extracardiac conduit was technically successful in all patients as second step of the modified Fontan procedure (3 patients received 18 mm diameter conduit and 2 patients a 20 mm conduit). Mean cardiopulmonary bypass time was 104 min (range, 83–120 min). All patients were operated without aortic cross-clamping. No fenestration was performed in any case.

The data were monitored by an independent clinical

research company and all potential serious adverse events were reviewed by an independent clinical review committee. A strict follow-up protocol is performed in all patients. At 24 months, control included clinical assessment, blood test, ECG, echocardiography, MRI, notification of the adverse events (related or not to the implant) and current medication.

## Results

The restorative polymer-based vascular conduit is designed to be immediately functional like other available devices, but its physiochemical characteristics should enable cell infiltration and subsequent endogenous tissue formation. The conduit is composed of a bioabsorbable supramolecular polyester and processed by electrospinning. It is obtained by chain-extending poly-caprolactone with 2-ureido-4[<sup>1</sup>H]-pyrimidinone (8).

All patients underwent a complete clinical and imaging assessment after 24 months postoperatively. They were all doing well with no device-related serious adverse events reported in any of them (no obstruction at the level of the anastomoses or within the conduit). At 2-year follow-up, these pleural events had completely resolved. No new serious adverse events were reported during the second year of follow-up.

Transthoracic echocardiography (TTE) demonstrated anatomical stability and adequate function of the extracardiac conduit in all patients. This exam had some limitations for the assessment of the proximal and distal portions of the conduit, as it was not always possible to estimate the proximal and distal diameter and wall thickness of the conduits, nor their exact length. However, diameter and wall thickness could be visualized approximatively at the middle of the conduit: the flow through the conduit showed no turbulence or presence of thrombus at 24 months in 4 patients (*Table 1*). In one patient some degree of turbulence was observed in the conduit, but there was no significant reduction of the diameter. No patient presented with more than mild systemic atrio-ventricular valve regurgitation.

No obstruction was detected in the left ventricular outflow tract or at the isthmus and/or aortic arch level in any of the patients up to 24 months. There was no significant change of the ejection fraction at 24 months (mean left ventricular ejection fraction was  $57.6 \pm 6.1$  at 12 months and  $59.4 \pm 8.3\%$  at 24 months). Only one patient had a decreased left ventricular ejection fraction from the early postoperative period (baseline left ventricular

ejection fraction was 60% before surgery, fell to 45% at 1-month follow-up, and was stable at 45% at the 2 years visit). This patient underwent coiling of an aorto-pulmonary collateral. The medical treatment was changed from digoxin to trimetazidine.

MRI was performed in 4 of 5 patients at the 1-year follow-up and in all patients at 2-year follow-up (Table 2, Figure 1). MRI allowed to routinely assess the conduit diameter (proximal, mid and distal conduit) and visualize blood flow using 4D flow imaging. There was a little change on the MRI concerning conduit diameter from 1- to 2-year follow up with an average increasing in diameter of 1%, 7% and 5% respectively at superior vena cava (SVC) level, mid-segment of the graft, and IVC level (Tables 2,3). In one patient, TTE showed somewhat a turbulent flow

(max. velocity 1.6 m/s), but this was not confirmed by MRI 4D flow assessment.

During the first year, 3 patients received warfarin and 2 received salicylic acid. At 24-month follow-up, anticoagulation regimen was maintained in 4/5 patients and one patient under warfarin was switched to salicylic acid.

## Discussion

The Xeltis conduit has been developed and designed to induce autologous repair by endogenous tissue restoration (patients' own cells). This could potentially allow spontaneous growth of the implant but remains to be demonstrated.

The mid-term clinical and hemodynamic results of the conduit after 24 months follow-up are very satisfying. There are no adverse events in any of the 5 patients and all of them are in very satisfying clinical condition. Echocardiographic data did not show any significant changes compared to the 12-month visit, excepted in one patient in whom some degree of turbulent flow was observed, although this finding was not confirmed in the MRI study.

No graft-related adverse events have been observed to date in any of these five patients. Pleural effusion was the most common immediate postoperative side-effect following cavopulmonary connection: this has been extensively described in patients following the Fontan procedure (9,10).

The described conduit has been constructed with a restorative polymeric material that allows cells to infiltrate the scaffold and so create a vessel with the patient's own tissue. Animal studies have shown that this process starts as soon as the conduit has been implanted and continues until total endogenous tissue restoration, with functionality

**Table 1** Transthoracic echo and angiography values prior to surgery

| Demographics                              | Value (N=5)   |
|---|---|
| Tricuspid valve atresia                   | 3   |
| Hypoplastic left heart syndrome           | 2   |
| Previous surgery                          | Glenn shunt (n=5);<br>Norwood + modified aorto-pulmonary (AP) shunt (n=2) |
| Left ventricular ejection fraction (LVEF) | 62.6±3.3  |
| Systolic pulmonary artery pressure        | 14.8±2.6  |
| Diastolic pulmonary artery pressure       | 7±0.9   |
| Regurgitation AV valve                    | Minimum to mild   |
| Regurgitation outflow valve               | None  |
| Outflow tract obstruction isthmus         | None  |
| Outflow tract obstruction aortic arch     | None  |

**Table 2** Transthoracic echocardiographic data at 12 and 24 months

| Patient No.       | 12 month                                |            |          | 24 month                                |            |          |
|-------------------|---|------------|----------|---|------------|----------|
|                   | Mid conduit diameter/<br>wall thickness | Turbulence | Thrombus | Mid conduit diameter/<br>wall thickness | Turbulence | Thrombus |
| Patient 1 (18 mm) | 18/0.4                                  | No         | No       | 16/0.6                                  | No         | No       |
| Patient 2 (20 mm) | 20/0.5                                  | No         | No       | 17/0.3–0.4                              | No         | No       |
| Patient 3 (18 mm) | 18/0.5                                  | No         | No       | 18/0.55                                 | No         | No       |
| Patient 4 (18 mm) | 17/0.6                                  | No         | No       | 18/0.55                                 | Yes        | No       |
| Patient 5 (20 mm) | 18/0.5                                  | No         | No       | ND/ND                                   | No         | No       |

ND, impossible to determine by transthoracic echocardiography.



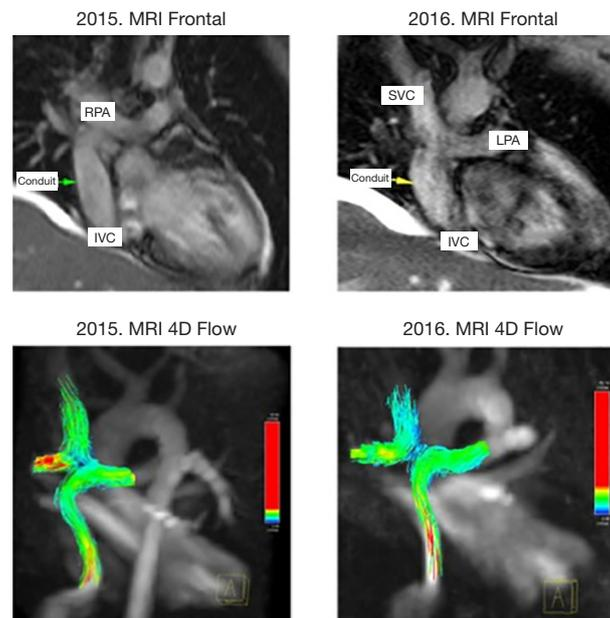

**Figure 1** One and 2-year MRI controls on frontal views with 4D flow evaluation showing good flow in the vascular graft with no turbulence. RPA, right pulmonary artery; SVC, superior vena cava; LPA, left pulmonary artery; IVC, inferior vena cava.

**Table 3** Conduit diameter in mm: at surgical implantation (device diameter); at 12 months, and at 24 months (MRI assessment)

| Patient No. | Conduit diameter at implantation | Conduit diameter at 12 months |      |      | Conduit diameter at 24 months |      |      |
|-------------|----------------------------------|-------------------------------|------|------|-------------------------------|------|------|
|             |                                  | SVC                           | Mid  | IVC  | SVC                           | Mid  | IVC  |
| Patient 1   | 18                               | 16                            | 20   | 13.2 | 14*                           | 19.7 | 14.5 |
| Patient 2   | 20                               | 16.5                          | 16   | 19.6 | 17.4                          | 18.0 | 19.1 |
| Patient 3   | 18                               | 18                            | 18   | 18   | 19.4                          | 19.5 | 19.7 |
| Patient 4   | 18                               | 17.9                          | 18.2 | 19.7 | 18.5                          | 19.7 | 18.6 |
| Patient 5   | 20                               | NA                            | NA   | NA   | 18.3                          | 18.0 | 17.4 |

\*, this patient developed significant narrowing at the level of the superior vena cava (SVC); the reason was not clear but this problem may have been induced by insufficient mobilization of the SVC and therefore tension on the anastomosis. MRI evaluation of the conduit was assessed at three levels: SVC, in the middle segment of the graft (mid) and at the level of the inferior vena cava (IVC). NA, not available.

taken over completely by the newly formed tissue (11,12). At 53 weeks, there were just islands of conduit material left within the new vessel. The Xeltis conduit was compared to the available Hancock bioprosthetic valved conduit in adult sheep in the pulmonary artery position. Animals were sacrificed at 2-month (n=6), 6-month (n=6) and 12-month (n=6) and the conduits were examined histologically. Fifteen animals survived until sacrifice, The Xeltis conduits showed mild neo-intimal thickening and begin of biodegradation as early as 2-month with an ongoing process until 12-month. Only 1 of the 18 animals with a Xeltis

conduit had significant calcification at 6-months.

Pathologic specimen did not show any significant narrowing of the conduit while neo-intimal thickness showed a peak at 6-month. Inflammatory process reached a maximum at 6-month, the degradation process at 12-month. The wall of the Hancock conduits showed more neo-intimal thickening, narrowing and calcification compared to Xeltis but the leaflets demonstrated minimal changes (11,12).

This innovative therapy has the potential to change the prognosis for patients treated with extracardiac cavo-

pulmonary conduits in the Fontan circulation and in pulmonary position (valved conduits) since the currently used materials do not enlarge as the patients grow. This means that the diameter of the implanted conduit needs to be large enough to allow adult inferior vena cava blood flow (13). Again, this may be a reason leading to pulmonary vein stenosis when the prosthetic conduit lies in front of the right pulmonary veins.

The functionality of the conduit was confirmed by TTE and MRI assessment in all patients, showing lack of thrombus and significant turbulences with good visualization of the blood flow through the conduit. However, the TTE had limitations for assessment of the proximal and distal portions of the conduit, hardly viewable, and the difficulty to estimate the length of the conduit.

An increasing number of “Fontan patients” are now entering adulthood, among growing up congenital heart patients and these patients are facing an uncertain future (14). Due to the increased survival of these patients, long-term complications are becoming more common (15,16); they are often related to thromboembolism and development of stenosis of the available xenografts or artificial conduits (5). Bhat and Sahn have shown that the most common reason for reoperation is stenosis of the conduit, with an occurrence up to 85% (17). The most frequently used conduits for extracardiac Fontan procedure include non-absorbable synthetic vascular grafts such as the ring-reinforced Gore-Tex (PTFE) and Dacron.

Regarding the anticoagulation: the standard protocol includes oral anticoagulation during the first year following total cavo-pulmonary connection in patients without contra-indications. In those with any contra-indication (e.g., hemorrhagic diathesis), salicylic acid was administered with a dosage of 100 mg per day.

The novel restorative vascular graft may provide an interesting alternative for these patients, since it may help reducing the need for reoperation related to the complications associated to a permanent implant. Moreover, the development of an endothelialized thrombo-resistant intimal surface that integrates naturally in the environment could decrease the need for anticoagulation therapy, requiring none to minimal anticoagulation. This would minimize anticoagulation-related complications. This small series confirms the safety of the polymer conduit up to 24 months and more and makes this material non-inferior to currently available conduits (18-20). These benefits may potentially lead to a significant improved quality of life for congenital heart patients requiring surgery with

graft implantation not only in the central venous pressure segment but also in other locations.

### Conclusion and limitations

This small series has a limited follow-up interval but shows that the restorative device can be successfully implanted and may be free from material-related complications. Up to 24 months there was also no documented loss of function. One of the most commonly reported complications after a Fontan procedure, namely graft stenosis and compression of the pulmonary veins was not observed at 24 months follow-up in any of the patients. We are confident that the potential for ongoing narrowing will decrease once the polymer has been absorbed. The observational study will continue to examine the evolution of the conduit in these 5 patients for up to 5 years to gain more information concerning the safety and performance of the device.

### Acknowledgments

*Funding:* None.

### Footnote

*Data Sharing Statement:* Available at <http://dx.doi.org/10.21037/jtd-19-739>

*Conflicts of Interest:* All authors have completed the ICMJE uniform disclosure form (available at <http://dx.doi.org/10.21037/jtd-19-739>). This clinical study was sponsored by Xeltis, and all payments were made to the hospital. The authors attest that they had full freedom to explore the data and analyze the results independently from the sponsor and that they had sole authority to make the final decision to submit the material for publication. AL, MC and OS are employed by and hold stock options of Xeltis. ATC is a member of the Medical Advisory Board of Xeltis. The other authors have no conflicts of interest to declare.

*Ethical Statement:* The authors are accountable for all aspects of the work in ensuring that questions related to the accuracy or integrity of any part of the work are appropriately investigated and resolved. The study was conducted in accordance with the Declaration of Helsinki (as revised in 2013). The study was approved by the institutional ethics/committee (Clinicaltrials.gov number, NCT02377674). and informed consent was taken from all the patients.

*Open Access Statement:* This is an Open Access article distributed in accordance with the Creative Commons Attribution-NonCommercial-NoDerivs 4.0 International License (CC BY-NC-ND 4.0), which permits the non-commercial replication and distribution of the article with the strict proviso that no changes or edits are made and the original work is properly cited (including links to both the formal publication through the relevant DOI and the license). See: <https://creativecommons.org/licenses/by-nc-nd/4.0/>.

## References

1. Badhwar V, Rankin JS, Thourani VH, et al. The Society of Thoracic Surgeons Adult Cardiac Surgery Database: 2018 Update on Research: Outcomes Analysis, Quality Improvement and Patient Safety. *Ann Thorac Surg* 2018;106:8-13.
2. Norwood WI Jr, Jacobs ML, Murphy JD. Fontan procedure for hypoplastic left heart syndrome. *Ann Thorac Surg* 1992;54:1025-9.
3. de Leval MR, Kilner P, Gewillig M, et al. Total cavopulmonary connection: a logical alternative to atriopulmonary connection for complex Fontan operations. Experimental studies and early clinical experience. *J Thorac Cardiovasc Surg* 1988;96:682-95.
4. Downing TE, Allen KY, Glatz AC, et al. Long-term survival after the Fontan operation: Twenty years of experience at a single center. *J Thorac Cardiovasc Surg* 2017;154:243-53.e2.
5. Fredenburg TB, Johnson TR, Cohen MD. The Fontan Procedure: Anatomy, Complications, and Manifestations of Failure. *Radiographics* 2011;31:453-63.
6. Adachi I, Yagihara T, Kagisaki K, et al. Fontan operation with a viable and growing conduit using pedicled autologous pericardial roll: serial changes in conduit geometry. *J Thorac Cardiovasc Surg* 2005;130:1517-22.
7. Shinoka T. Development of a tissue-engineering vascular graft for use in congenital heart surgery. *EBioMedicine* 2014;1:12-3.
8. Bockeria LA, Svanidze O, Kim A, et al. Total cavopulmonary connection with a new bioabsorbable vascular graft: First clinical experience. *J Thorac Cardiovasc Surg* 2017;153:1542-50.
9. Mascio CE, Austin EH. Pleural effusions following the Fontan procedure. *Curr Opin Pulm Med* 2010;16:362-6.
10. Gupta A, Daggett C, Behera S, et al. Risk factors for persistent pleural effusions after the extracardiac Fontan procedure. *J Thorac Cardiovasc Surg* 2004;127:1664-9.
11. Schoen FJ, Cox MAJ, Warnack B, et al. Vascular remodelling of a novel absorbable polymeric conduit in the ovine pulmonary circulation. Poster presented at the World Biomaterials Conference, Montreal, Canada, May 17-22, 2016.
12. Bennink G, Torii S, Brugmans M, et al. A novel restorative pulmonary valved conduit in a chronic sheep model: Mid-term hemodynamic function and histologic assessment. *J Thorac Cardiovasc Surg* 2018;155:2591-601.e3.
13. Alexi-Meskishvili V, Ovroutski S, Ewert P, et al. Optimal conduit size for extracardiac Fontan operation. *Eur J Cardiothorac Surg* 2000;18:690-5.
14. Gersony W.M. Fontan operation after 3 decades: what we have learned. *Circulation* 2008;117:13-5.
15. Navarro-Aguilar V, Flors L, Calvillo P, et al. Fontan procedure: imaging of normal post-surgical anatomy and the spectrum of cardiac and extracardiac complications. *Clin Radiol* 2015;70:295-303.
16. Khairy P, Fernandes SM, Mayer JE, et al. Long-term survival, modes of death, and predictors of mortality in patients with Fontan surgery. *Circulation* 2008;117:85-92.
17. Bhat AH, Sahn DJ. Congenital heart disease never goes away, even when it has been 'treated': the adult with congenital heart disease. *Curr Opin Pediatr* 2004;16:500-7.
18. Dabal RJ, Kirklin JK, Kukreja M, et al. The modern Fontan operation shows no increase in mortality out to 20 years: a new paradigm. *J Thorac Cardiovasc Surg* 2014;148:2517-23.e1.
19. Lee C, Lee CH, Hwang SW, et al. Midterm follow-up of the status of Gore-Tex graft after extracardiac conduit Fontan procedure. *Eur J Cardiothorac Surg* 2007;31:1008-12.
20. van Brakel TJ, Schoof PH, de Roo F, et al. High Incidence of Dacron Conduit Stenosis for Extracardiac Fontan Procedure. *J Thorac Cardiovasc Surg* 2014;147:1568-72.

**Cite this article as:** Bockeria L, Carrel T, Lemaire A, Makarenko V, Kim A, Shatalov K, Cox M, Svanidze O. Total cavopulmonary connection with a new restorative vascular graft: results at 2 years. *J Thorac Dis* 2020;12(8):4168-4173. doi: 10.21037/jtd-19-739