ARTICLE IN PRESS



RESEARCH AND EDUCATION

Prosthetic complications with mandibular bar-retained implant overdentures having distal attachments and metal frameworks: A 2- to 12-year retrospective analysis

Gozde Ciftci, DDS, PhD,^a Suphi Deniz Somay, DDS, PhD,^a Işıl Ozcan, DDS, PhD,^a Tuncer Burak Ozcelik, DDS, PhD,^b and Burak Yilmaz, DDS, PhD^{c,d,e}

Implant-retained overdentures (IODs) are a valid treatment option for edentulous patients,¹⁻¹¹ with high prosthesis and implant survival rates in the anterior mandible.^{7,8,12,13} Also, IODs have favorable esthetics, good patient satisfaction, are straightforward to clean, and provide enhanced quality of life compared with conventional complete dentures.¹⁴⁻¹⁶

Two to 4 implants have been suggested to retain an overdenture in the mandible.^{15,17} However, when considering cost, quality of life, and patient satisfaction, the McGill¹¹ and York consensus¹⁵ statements reported 2 implants to be adequate in the mandible.^{11,15} The use of more than 2 implants to retain an IOD was recommended only for a dentate maxilla, implants <8 mm in length and <3.5 mm in diameter,

ABSTRACT

Statement of problem. Long-term reports on 2-implant-retained overdentures having metal frameworks and bars containing distal attachments are scarce.

Purpose. The purpose of this retrospective study was to evaluate prosthetic complications with 2implant-retained mandibular overdentures with metal frameworks having either screw- or cementretained cantilevered bars with distal attachments.

Material and methods. Seventy-three edentulous study participants who had been treated with mandibular overdentures with 2 implants were included. The parameters assessed were acrylic resin fractures (base fracture, fracture at midline), debonding of teeth, opposing prosthesis fracture, need for relining or rebasing, abutment and bar screw loosening and fracture, ball or bar attachment or clip wear, fracture or detachment, bar fracture, and implant loss. Statistical analysis was performed by using the Mann-Whitney U test as the data were not normally distributed. The categorical variables between the groups were analyzed by using the Fisher exact test (α =.05).

Results. Twenty-seven prostheses had a cement-retained bar, and 46 bars were screw-retained. Of 73 overdentures, 68 were metal-reinforced. The mean observation time was 5.9 years with a range between 2 and 12 years. The most common complication was wear of the Rhein 83 polymer attachment followed by bar screw loosening. The cumulative survival rate for overdentures was 91.9% at 6.8 years. The service life of cement-retained prostheses was significantly longer (P<.05). Bar, resin base, and mid-line fractures were only seen with cement-retained prostheses. The number of times an attachment change was required did not differ between cement- and screw-retained bars. Of 191 implants, 3 were lost, and the cumulative survival rate was 93.5% at 7.5 years. No significant difference was found between retention types in terms of implant loss (P>.05).

Conclusions. Based on the participant population observed, the survival rates of 2-implant-retained mandibular overdentures and their implants in the medium term were high. Wear of the polymer attachment was commonly seen. Overdentures with cement-retained bars had bar or acrylic resin fractures. Mandibular 2-implant-retained overdentures with a screw-retained bar containing bilateral distal attachments had fewer prosthetic complications and high implant survival in the medium term. (J Prosthet Dent 2021;**=**:**=**-**=**)

^bProfessor, Baskent University, Faculty of Dentistry, Department of Prosthodontics, Ankara, Turkey.

^cAssociate Professor, Department of Reconstructive Dentistry and Gerodontology, School of Dental Medicine, University of Bern, Bern, Switzerland.

^dAssociate Professor, Department of Restorative, Preventive and Pediatric Dentistry, School of Dental Medicine, University of Bern, Bern, Switzerland. ^eAdjunct Professor, Division of Restorative and Prosthetic Dentistry, The Ohio State University, Columbus, Ohio.

^aPostdoctoral Fellow, Baskent University, Faculty of Dentistry, Department of Prosthodontics, Ankara, Turkey.

<u>ARTICLE IN PRESS</u>

Clinical Implications

Based on the findings of the present retrospective evaluation, mandibular 2-implant-retained overdentures with a metal framework and a screwretained bar having distal attachments can be considered a successful option with few prosthetic complications.

sensitive mucosa, sharp mylohyoid projections, high muscle attachments, large V-shaped ridges, or patients with high retention needs.⁵ Meijer et al⁹ reported no statistical difference for clinical complications, radio-graphic bone loss, and patient satisfaction between 2 and 4 IODs.

Available attachment systems for IODs include bars or stud attachments such as ball or LOCATOR attachments.^{4,5,18,19} Attachments improve function, but a consensus on the optimal overdenture attachment system is lacking, and patient demands, anatomic factors, implant systems, and cost need to be considered.²⁰ Various opinions have been voiced as to whether a rigid system such as a bar that splints the implants or a resilient system such as a ball or LOCATOR attachment is more advantageous.^{21,22} Ball attachments are economic, hygienic, and less technique-sensitive than bar systems and are satisfactory for patients.⁵ However, ball attachments lose retention over time, and regular replacements are required.^{19,23,24} The LOCATOR system has dual retention with attachments in different colors, which represent varying retentive forces. Wear of the polymer attachment is the primary disadvantage of the system, and the abutment itself may also wear.²⁵⁻²⁷ In addition, increased prosthodontic maintenance needs have been associated with the limited manual ability of elderly patients.28,29

Bars are retentive but are costly, have techniquesensitive fabrication steps, and, in some cases, require the activation of retention clips.5,22,30,31 Timmerman et al³² concluded that mandibular 2-IODs with a bar can be an optimal choice in the medium term. Because mandibular implants are placed interforaminally, a cantilever with a single bar may be used to provide posterior support and to improve the stability of IODs.^{20,33,34} Whether placing cantilevers on bars affects the clinical outcomes of IODs8 has been evaluated, and some problems have been reported with the use of cantilevers.³⁵ However, studies that evaluated the clinical outcomes when this design was used are lacking. In addition, the authors are unaware of studies that investigated the effect of retention type (screw versus cement retention) on the performance of overdenture bars in the medium term.

Denture base fracture is a commonly seen complication with IODs.^{23,36,37} Fracture occurs where stresses are concentrated and are associated with the location of the abutments.^{38,39} The abutments commonly become the fulcrum of movement, and the denture base is thin around the abutments.40 To decrease the incidence of fracture, reinforcement of acrylic resin with a metal framework has been recommended.39-46 However, a comparison of 2-IODs with bar or ball attachments concluded that the presence of a reinforcing framework did not reduce the number of denture repairs.²⁹ Longterm reports for the performance of 2-IODs with metal frameworks are scarce. The purpose of this retrospective study was to document and report the prosthetic complications of mandibular 2-IODs with screw- or cementretained cantilevered bars with distal attachments. The null hypothesis was that the complications would not be different depending on the retention type (cement versus screw retained) of the bars.

MATERIAL AND METHODS

This retrospective study was carried out on edentulous study participants who had been treated with overdentures with 2 implants placed interforaminally in the mandible. The study protocol had been approved by the local ethics committee (D-KA 15/25). The inclusion criteria were an edentulous mandible with 2 implants, a cantilevered bar-retained overdenture with or without a metal framework, and prostheses that had been delivered between 2 and 12 years before the examination. One hundred sixty-one study participants were treated between 2004 and 2014 with mandibular IODs and had signed consent forms before treatment. The study participants were interviewed by telephone and assigned randomly (www.random.org) to 1 of 4 prosthodontists for clinical examination. Seventy-three of 161 participants with an age range between 48 and 92 years were examined (mean age: 66.6 years). Three had died, and the others (88) could not attend for various reasons.

Mechanical complications with IODs were clinically examined and included acrylic resin-related fractures (base fracture or fracture at midline); debonding of teeth from the resin base; opposing prosthesis fracture; need for relining or rebasing; abutment and bar screw loosening or fracture; wear, fracture, or detachment of the ball or bar attachment or clip; bar fracture; and implant loss (Table 1). In addition, the service life of the prostheses, participant age and sex, diameter and length of implants, oral hygiene, number of dental examinations, and type of maxillary dentition were also recorded. Thirty-six study participants had maxillary complete dentures, and 3 had a maxillary IOD. Twenty-two study participants had a removable partial denture (RPD), 3 had a complete natural dentition, and 9 had maxillary

Complication	Number of Patients	Male	Female	Complete Denture	Removable Partial Denture	Fixed Prosthesis	Overdenture	Natural Teeth
Attachment wear	53	21	32	23	20	6	2	2
Bar screw loosening	8	4	4	4	3	1	0	0
Need for relining	6	2	4	5	1	0	0	0
Fracture of opposing prosthesis	6	4	2	5	1	0	0	0
Fracture at the midline of prosthesis	5	1	4	3	0	2	0	0
Debonding of the teeth	5	3	2	0	2	2	2	0
Bar clip fracture	5	4	1	3	1	0	1	0
Need for rebasing	4	4	0	2	2	0	0	0
Bar fracture	3	2	1	2	1	0	0	0
Implant loss	2	1	1	0	1	1	0	0
Resin base fracture	2	1	1	1	0	1	0	0
Bar screw fracture	1	1	0	0	1	0	0	0
Abutment screw loosening	1	1	0	1	0	0	0	0
Overdenture clip detachment	1	1	0	0	1	0	0	0

 Table 1. Distribution of opposing arch and sex for complications

fixed prostheses (4 with tooth-supported fixed dental prostheses and 5 with a combination of implant- and tooth-supported fixed dental prostheses).

For the impressions and fabrication of overdentures, all study participants were treated by following the same steps. An open-tray impression was made with an elastomeric impression material (Soft Monophase; 3M) in an acrylic resin custom tray (Arasta LC; Dokuz Kimya). The bar (OT CAP castable bar; Rhein 83) was cast from a metal alloy (WIRONIUM RP; Bego) including the ball attachment (OT strategy; Rhein 83) in the design distally bilaterally (Fig. 1). Some of the bars were galvanic gold plated. The metal framework (WIRONIUM RP), when used, was adjusted, airborne-particle abraded with 250- μ m Al₂O₃ (Basic Classic; Renfert GmbH), and finished by using conventional laboratory procedures (Fig. 2).40 During the delivery session, the bar was inserted, the passive fit was evaluated with a 1-screw test, and the screws were tightened with a torque driver according to the manufacturer's recommendation. The fit of the bar was confirmed with periapical radiographs (Fig. 3). If a screw loosened, the bar was removed, and the procedures repeated. The cement-retained bars were constructed in the same way and cemented with zinc phosphate cement (Adhesor; Pentron) on custom-made abutments. The same acrylic resin denture tooth brand (Major Dental) and acrylic resin brand for the denture base (ProBase Hot; Ivoclar Vivadent AG) were used for all the IODs (Fig. 4).

Statistical analysis was performed by using a software program (SPSS Statistics v17.0; SPSS Inc). All numerical data were expressed as median values (minimummaximum). For each continuous variable, normality was checked with the Kolmogorov-Smirnov and Shapiro-Wilk tests and by histograms. Comparisons were made using the Mann-Whitney U test as the data were not

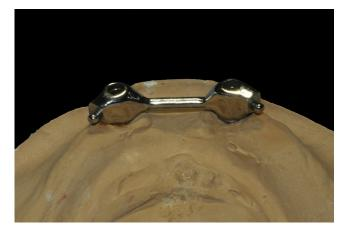

Figure 1. Overdenture bar with distal attachments.

normally distributed. The categorical variables between the groups were analyzed by using the Fisher exact test (α =.05).

RESULTS

A total of 191 implants were examined (76 NucleOSS Implants, 101 TSV; Zimmer Biomet, 2 Astra; Dentsply Sirona, 8 Straumann Bone Level; 4 Frialit; Friadent GmbH). Of 73 prostheses, 27 had a cement-retained bar (36.9%), and 46 prostheses had screw-retained bars (63.1%). The number of bars with each retention type was not significantly different (P>.05). No significant difference was found between the screw-retained and the cement-retained bars when the study participants' age was considered (P=.26). Sixty-eight prostheses were metal-reinforced, and 5 acrylic resin dentures which had no metal reinforcement were also evaluated.

The mean observation time for all study participants was 5.9 years with a range between 2 and 12 years. The

ARTICLE IN PRESS

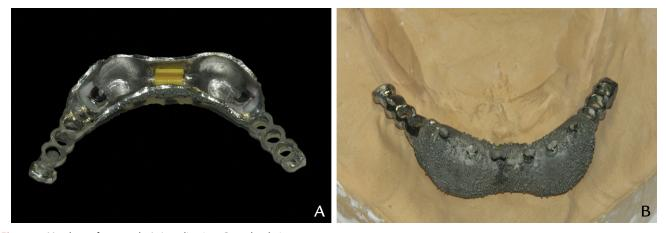

Figure 2. Metal cast framework. A, Intaglio view; B, occlusal view.

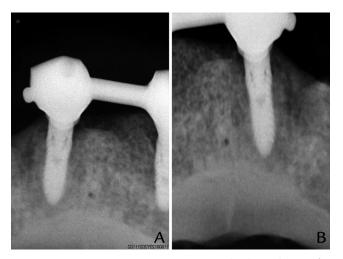

Figure 3. Representative postoperative periapical radiographs. A, Left implant. B, Right implant.

most common complication was the wear of a polymer attachment, which was observed in 72.6% of the participants followed by bar screw loosening seen with 10.9% of the participants. The need for relining and fracture of opposing prostheses (The prostheses were repaired from the fracture line.) was observed with 8.2% of the participants. Fracture at the midline of prosthesis, debonding of teeth from the resin base, and bar clip fracture were each seen in 6.8% of the participants. The need for rebasing was seen in 5.4%; bar fracture in 4.1%; implant loss (Two Zimmer Biomet implants were lost.) and resin base fracture in 2.7%; bar screw fracture, abutment screw loosening, and overdenture clip detachment each in 1.3% of the participants (Fig. 5). The mean ±standard deviation time for the first change of the polymer attachments was 3.72 ± 2.2 years, and the mean \pm standard deviation number of changes was 1.74 \pm 0.86 per study participant. The number of times an attachment was changed was 1 for 21 study participants, 2 for 16 study participants, 3 for 12 study participants, and 4

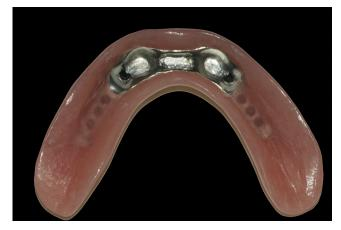

Figure 4. Overdenture intaglio surface.

for 4 study participants. In 20 study participants, no changes were needed. The number of times an attachment change was required did not differ between cement-retained and screw-retained bars (P=.424) (Table 2).

The cumulative survival rate for the overdentures was 98.6% at 1.3 years, 96.8% at 4 years, and 91.9% at 6.8 years (Fig. 6). The service life of cement-retained prostheses was significantly longer than that of screw-retained prostheses (P<.05) (mean: 8.00, standard deviation: 2.465, median: 7.00 for cemented group, mean: 4.80, standard deviation: 1.470, median: 5.00 for screw-retained group). However, 3 bar (P=.047), 3 resin base (P=.047), and 5 midline (P=.005) fractures were only seen with cement-retained prostheses, which led to a significant difference between the type of retention for each complication (Chi-Square and Fisher exact test, P=.047 for bar and resin base fracture, Chi-Square and Fisher exact test, P=.005 for midline fractures). In case of bar fracture, a new bar and an IOD was fabricated. In

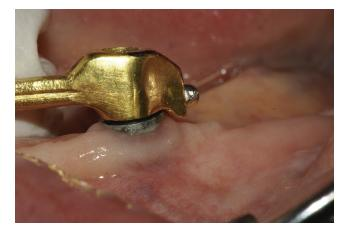

Figure 5. Bar screw loosening.

case of midline, resin base, and tooth fracture, the repairs were performed in the same laboratory by 1 dental laboratory technician. The type of the complication, the opposing arch, and the study participants' sex are displayed in Table 1.

Mucosal hypertrophy under distal attachments was identified in 4 study participants, under bar in 8 study participants, and both under distal attachments and bar in 7 study participants. Three implants (2 under a cement-retained bar after 2 years of delivery of the bar and 1 under a screw-retained bar after 5 years) had been lost in 2 study participants. In case of implant loss, a new implant had been inserted immediately, and when the osseointegration was obtained, the prosthesis was fabricated. Cumulative survival rate was 98.9% at 2 years, 98.2% at 4.5 years, and 93.5% at 7.5 years (Fig. 6). No significant difference was found between retention types in terms of implant loss (P=.551).

DISCUSSION

The prosthetic complications with 2-implant-retained overdentures were evaluated in the present study, and IODs were observed to be functional and cost-effective in the medium term, consistent with previous studies.^{6,47-49} It had also been previously reported that 2-implant-retained bar overdentures have adequate retention, and a similar outcome was observed in the present study considering the average of almost 4 years before the first change of the polymer attachment.^{11,15,47,50-52} However, IODs did present with prosthetic complications although most were repairable and reversible. The observed complications varied depending on the retention type of the bar, and therefore, the null hypothesis was rejected.

The most commonly seen complication was the wear of the polymer attachment (bar clip and ball attachment) in 72.6% of study participants. Attachment wear may have been from repetitive removal and insertion of prostheses, inaccurate insertion by the study participants

attachment and mean number of times polymer attachments changed						
Polymer Attachment Change	Number of Times	Years				
Mean	1.74	3.72				
Median	2.0	4.0				
Standard deviation	0.86	2.2				
Minimum	1	1				
Maximum	4	12				

(lack of understanding regarding path of insertion), or excessive occlusal loads. Even though it was not possible to access the details in the charts for the exact distribution of worn polymer attachments, the wear was observed more with ball attachments than with bar clip attachments. The rate of occurrence was expected to be approximately 6 years in average for prostheses in service. Chaffe et al⁵³ reported that the replacement of inadequately retentive ball attachment polymers makes up 27% of all complications, which was followed by denture adjustments (26%). In addition, Akoğlu et al⁷ stated that the most common prosthetic complication was fracture of the mandibular denture and the replacement of polymer attachments. However, Suzuki et al⁵⁴ reported denture tooth and denture base fractures to be the most commonly seen complications for overdentures after 0 to 8 years. The authors stated that maxillary overdentures had denture tooth fractures mostly because of the horizontal component of the occlusal force. In the present study, 6% of the mandibular overdentures experienced tooth fractures. The authors suggest that the low rate of occurrence of tooth fracture may be because only mandibular prostheses were evaluated, which are probably subjected to a minimal horizontal component of the occlusal loads. Maxillary overdenture teeth may have an increased number of fractures because of their angulation in relation to the direction of occlusal forces. That 58 of 73 IODs were opposed by a removable denture, either complete (36) or partial (22), may also explain the low percentage of tooth fractures on mandibular IODs in the present study. In addition, the small size of distal attachments may have allowed adequate thickness for acrylic resin and teeth around them, which may have limited the number of fractures.

The fractured dentures in the study by Suzuki et al ⁵⁴ were not reinforced. However, in the present study, 93.1% of the overdentures were reinforced with a metal framework, and only 2.7% of all overdentures experienced a fracture (2 metal-reinforced, 1 unreinforced acrylic resin overdenture). The attachment's metal housing incorporated in the framework design may have minimized fractures that could have occurred around the abutments.³⁹ This rate was 36.1% in the study by Akoglu et al,⁷ where the dentures were in

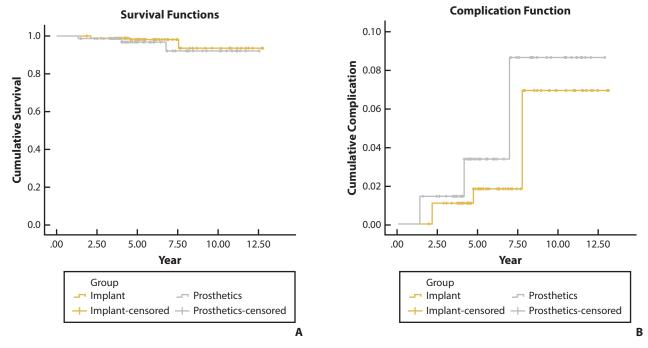

Figure 6. Implant and prosthetic cumulative plots. A, Survival. B, Complications.

acrylic resin, and 15.3% fractured in the study by Gonda et al 39 even though the dentures were reinforced. Walton and MacEntee⁵⁵ reported that 5.8% of removable implant-supported prosthesis repairs involved acrylic resin fractures. Balch et al44 also suggested a metal framework for overdentures, which can be designed to accommodate individual attachments or bar attachments. Again, that the majority (58 of 73) of opposing dentures were removable may also have contributed to a low percentage of IOD fractures in the present study.

The mean time to change the polymer attachments for the first time was 3.72 years (44.74 months), which is much longer than the time reported in the study by Chaffee et al (9.86 months).⁵³ Akça et al⁵⁶ reported this time as 42.9 months for ball and 25.07 months for LOCATOR attachments. The favorable results in the present study may be because of the use of bar attachments which had 3 retainer clips. The angular difference of implants can be compensated for when designing bars, and the attachments survive longer than LOCATOR or ball clip attachments. When implants are not parallel to each other, polymer attachments wear earlier than they would when implants are parallel.²⁹ The opposing dentition, being mostly a removable denture (45 out of 53), may also have prolonged the time to change the polymer attachments in the present study. Bar screw loosening occurred mostly when an IOD opposed a removable denture (7 of 8) and, in one instance, a fixed prosthesis. The bars were all cast as computer-aided technology had not been integrated in the laboratory's system when the bars were fabricated, and improved results regarding screw loosening may be possible when bars are milled.

The service life of cement-retained prostheses was significantly longer than that of the screw-retained prostheses (P<.05) because the screw-retained bars had been fabricated more recently. Bar fracture, fracture at the midline of the prosthesis, and resin base fracture occurred in the cement-retained group (P<.05). Three bar fractures occurred with IODs opposing removable dentures, and 5 midline fractures and 2 resin base fractures occurred when IODs opposed complete dentures or a fixed dentition. A clear conclusion could not be drawn as to the effect of the opposing arch on the complications because of the low number of complications. The authors are unaware of clinical studies that have investigated cement-retained bar overdentures, and more studies are needed for comparisons to be possible.

One of the clinical implications of the present study, within the observation time, was that mandibular 2-IODs with cement- or screw-retained bars with distal attachments provide a reliable and successful treatment option for edentulous patients. Because this was a retrospective study, the information was limited compared with a balanced prospective study. The analyzed convenience sample was treated in a single clinic with a lack of randomization, and the results were only exploratory. The biological complications of overdentures were not evaluated. Not all study participants were accessible by telephone. In addition, 7% of overdentures had not been metal reinforced, too few to make statistical comparisons considering metal reinforcement as an effect. The present study represents only bar-retained overdenture prostheses, but further investigation should be considered for different types of attachment systems to be compared for their retention mechanisms. The present retrospective study reported the performance of bar-retained overdentures in the medium term, and future studies are needed to evaluate overdentures older than 10 years and to further investigate the performance of cementretained bars.

CONCLUSIONS

Based on the findings of this retrospective clinical study, the following conclusions were drawn:

- 1. The survival rates of 2-implant-retained mandibular bar overdentures having distal attachments and their implants were high in the medium term.
- 2. The wear of polymer attachment was the most commonly seen complication.
- 3. Overdentures with cement-retained bars had bar or acrylic resin fractures, whereas screw-retained bars had none.

REFERENCES

- Karabuda C, Yaltirik M, Bayraktar M. A clinical comparison of prosthetic complications of implant-supported overdentures with different attachment systems. Implant Dent 2008;17:74-81.
- van Waas MA. The influence of clinical variables on patients' satisfaction with complete dentures. J Prosthet Dent 1990;63:307-10.
- Raghoebar GM, Meijer HJ, Stegenga B, van't Hof MA, van Oort RP, Vissink A. Effectiveness of three treatment modalities for the edentulous mandible. A five-year randomized clinical trial. Clin Oral Implants Res 2000;11:195-201.
- Cakarer S, Can T, Yaltırık M, Keskin C. Complications associated with the ball, bar and Locator attachments for implant-supported overdentures. Med Oral Patol Cir Bucal 2011;16:953-9.
- Sadowsky SJ. Mandibular implant-retained overdentures: a literature review. J Prosthet Dent 2001;86:468-73.
- Geertman ME, Boerrigter EM, Van Waas MA, van Oort RP. Clinical aspects of a multicenter clinical trial of implant-retained mandibular overdentures in patients with severely resorbed mandibles. J Prosthet Dent 1996;75:194-204.
- Akoglu B, Ucankale M, Ozkan Y, Kulak-Ozkan Y. Five-year treatment outcomes with three brands of implants supporting mandibular overdentures. Int I Oral Maxillofac Implants 2011;26:188-94.
- Int J Oral Maxillofac Implants 2011;26:188-94.
 Rinke S, Rasing H, Gersdorff N, Buergers R, Roediger M. Implant-supported overdentures with different bar designs: a retrospective evaluation after 5-19 years of clinical function. J Adv Prosthodont 2015;7:338-43.
- Meijer HJ, Raghoebar GM, Batenburg RH, Visser A, Vissink A. Mandibular overdentures supported by two or four endosseous implants: a 10-year clinical trial. Clin Oral Implants Res 2009;20:722-8.
- Mericske-Stern R. Clinical evaluation of overdenture restorations supported by osseointegrated titanium implants: a retrospective study. Int J Oral Maxillofac Implants 1990;4:375-83.
- Feine JS, Carlsson GE, Awad MA, Chehade A, Duncan WJ, Gizani S, et al. The McGill consensus statement on overdentures. Montreal, Quebec, May 24-25. Int J Prosthodont 2002;15:413-4.
- 12. Buser D, Mericske-Stern R, Dula K, Lang NP. Clinical experience with onestage, non-submerged dental implants. Adv Dent Res 1999;13:153-61.
- Heijdenrijk K, Raghoebar GM, Meijer HJA, Stegenga B, van der Reijden WA. Feasibility and influence of the microgap of two implants placed in a nonsubmerged procedure: a five-year follow-up clinical trial. J Periodontol 2006;77:1051-60.
- Turkyilmaz I, Company AM, McGlumphy EA. Should edentulous patients be constrained to removable complete dentures? The use of dental implants to improve the quality of life for edentulous patients. Gerodontology 2010;27: 3-10.

- Thomason JM, Feine J, Exley C, Moynihan P, Müller F, Naert I, et al. Mandibular two implant-supported overdentures as the first choice standart of care for edentulous patients-the York Consensus Statement. Br Dent J 2009;207:185-6.
- Sun X, Zhai JJ, Liao J, Teng MH, Tian A, Liang X. Masticatory efficiency and oral health-related quality of life with implant-retained mandibular overdentures. Saudi Med J 2014;35:1195-202.
- Batenburg RHK, Meijer HJA, Raghoebar GM, Vissink A. Treatment concept for mandibular overdentures supported by endosseous implants. A literature review. Int J Oral Maxillofac Implants 1998;13:539-45.
- van Kampen F, Cune M, van der Bilt A, Bosman F. Retention and postinsertion maintenance of bar-clip, ball and magnet attachments in mandibular implant overdenture treatment: an in vivo comparison after 3 months of function. Clin Oral Implants Res 2003;14:720-6.
- Dudic A, Mericske-Stern R. Retention mechanisms and prosthetic complications of implant-supported mandibular overdentures: long-term results. Clin Implant Dent Relat Res 2002;4:212-9.
- Cehreli MC, Karasoy D, Kokat AM, Akca K, Eckert SE. Systematic review of prosthetic maintenance requirements for implant-supported overdentures. Int J Oral Maxillofac Implants 2010;25:163-80.
- Gotfredsen K, Holm B. Implant-supported mandibular overdentures retained with ball or bar attachments: a randomized prospective 5- year study. Int J Prosthodont 2000;2:125-30.
- Payne AG, Solomons YF. Mandibular implant-supported overdentures: a prospective evaluation of the burden of prosthodontic maintenance with 3 different attachment systems. Int J Prosthodont 2000;13:246-53.
- Awad MA, Lund JP, Dufresne E, Feine JS. Comparing the efficacy of mandibular implant-retained overdentures and conventional dentures among middle-aged edentulous patients: satisfaction and functional assessment. Int J Prosthodont 2003;16:117-22.
- Bilhan H, Geckili O, Mumcu E, Bilmenoglu C. Maintenance requirements associated with mandibular implant overdentures: clinical results after first year of service. J Oral Implantol 2011;37:697-704.
- Chung KH, Chung CY, Cagna DR, Cronin RJ Jr. Retention characteristics of attachment systems for implant overdentures. J Prosthodont 2004;13:221-6.
 Chikunov I, Doan P, Vahidi F. Implant-retained partial overdenture with
- resilient attachments. J Prosthodont 2008;17:141-8.
- Kleis WK, Kämmerer PW, Hartmann S, Al-Nawas B, Wagner W. A comparison of three different attachment systems for mandibular two-implant overdentures: one-year report. Clin Implant Dent Relat Res 2010;12:209-18.
 Mackie A, Lyons K, Thomson WM, Payne AG. Mandibular two-implant
- Mackie A, Lyons K, Thomson WM, Payne AG. Mandibular two-implant overdentures: three-year prosthodontic maintenance using the locator attachment system. Int J Prosthodont 2011;24:328-31.
- Krennmair G, Seemann R, Fazekas A, Ewers R, Piehslinger E. Patient preference and satisfaction with implant-supported mandibular overdentures retained with ball or locator attachments: a crossover clinical trial. Int J Oral Maxillofac Implants 2012;27:1560-8.
- MacEntee MI, Walton JN, Glick N. A clinical trial of patient satisfaction and prosthodontic needs with ball and bar attachments for implant-retained complete overdentures: three-year results. J Prosthetic Dent 2005;93:28-37.
- Naert I, Quirynen M, Hooghe M, van Steenberghe D. A comparative prospective study of splinted and unsplinted Brånemark implants in mandibular overdenture therapy: a preliminary report. J Prosthet Dent 1994;71:486-92.
- Timmerman R, Stoker GT, Wismeijer D, Oosterveld P, Vermeeren JI, van Waas MA. An eight-year follow-up to a randomized clinical trial of participant satisfaction with three types of mandibular implant-retained overdentures. J Dent Res 2004;83:630-3.
- Brosky ME, Korioth TW, Hodges J. The anterior cantilever in the implantsupported screw-retained mandibular prosthesis. J Prosthet Dent 2003;89:244-9.
 Krennmair G, Krainhöfner M, Piehslinger E. implant supported mandibular
- Krennmair G, Krainhöfner M, Piehslinger E. implant supported mandibular overdentures retained with a milled bar: a retrospective study. Int J Oral Maxillofac Implants 2007;22:987-94.
- 35. den Dunnen AC, Slagter AP, de Baat C, Kalk W. Adjustments and complications of mandibular overdentures retained by four implants. A comparison between superstructures with and without cantilever extensions. Int J Prosthodont 1998;11:307-11.
- Ozcelik TB, Ozcelik O, Pektas ZO. Cement-retained bar attachment system for implant-retained mandibular overdentures. J Prosthet Dent 2007;97:315-7.
- Sadowsky SJ, Caputo AA. Stress transfer of four mandibular implant overdenture cantilever designs. J Prosthet Dent 2004;92:328-36.
- Ahuja S, Jain V, Cagna D, Wicks R. Fabricating a mandibular implant supported overdenture with a suspended framework. J Indian Prosthodont Soc 2013;13:132-6.
- Gonda T, Maeda Y, Walton JN, MacEntee MI. Fracture incidence in mandibular overdentures retained by one or two implants. J Prosthet Dent 2010;103:178-81.
- Ozgelik TB, Yilmaz B, Akçimen Y. Metal reinforcement for implant-supported mandibular overdentures. J Prosthet Dent 2013;109:338-40.
- Gonda T, Ikebe K, Dong J, Nokubi T. Effect of reinforcement on overdenture strain. J Dent Res 2007;86:667-71.
- Naert I, De Clercq M, Theuniers G, Schepers E. Overdentures supported by osseointegrated fixtures for the edentulous mandible: a 2.5-year report. Int J Oral Maxillofac Implants 1988;3:191-6.

- Yoshida K, Takahashi Y, Shimizu H. Effect of embedded metal reinforcements and their location on the fracture resistance of acrylic resin complete dentures. J Prosthodont 2011;20:366-71.
 Balch JH, Smith PD, Marin MA, Cagna DR. Reinforcement of a mandibular
- Balch JH, Smith PD, Marin MA, Cagna DR. Reinforcement of a mandibular complete denture with internal metal framework. J Prosthet Dent 2013;109:202-5.
- **45.** Rached RN, de Souza EM, Dyer SR, Ferracane JL. Dynamic and static strength of an implant-supported overdenture model reinforced with metal and nonmetal strengtheners. J Prosthet Dent 2011;106:297-304.
- Rodrigues AH. Metal reinforcement for implant-supported mandibular overdentures. J Prosthet Dent 2000;83:511-3.
- 47. Raghoebar GM, Meijer HJ, van't Hof M, Stegenga B, Vissink A. A randomized prospective clinical trial on the effectiveness of three treatment modalities for patients with lower denture problems. A 10-year follow-up study on patient satisfaction. Int J Oral Maxillofac Surg 2003;32:498-503.
- Meijer HJ, Raghoebar GM, Batenburg RH, Vissink A. Mandibular overdentures supported by two Branemark, IMZ or ITI implants: a ten-year prospective randomized study. J Clin Periodontol 2009;36:799-806.
- Meijer HJ, Geertman ME, Raghoebar GM, Kwakman JM. Implant retained mandibular overdentures: 6-year results of a multicenter clinical trial on 3 different implant systems. J Oral Maxillofac Surg 2001;59:1260-8.
 Ferrigno N, Laureti M, Fanali S, Grippaudo G. A long-term follow-up study
- Ferrigno N, Laureti M, Fanali S, Grippaudo G. A long-term follow-up study of non-submerged ITI implants in the treatment of totally edentulous jaws. Part 1: Ten-year life table analysis of a prospective multicenter study with 1286 implants. Clin Oral Implants Res 2002;13:260-73.
 Romeo E, Lops D, Margutti E, Ghisolfi M, Chiapasco M, Vogel G. Long-term
- Romeo E, Lops D, Margutti E, Ghisolfi M, Chiapasco M, Vogel G. Long-term survival and success of oral implants in the treatment of full and partial arches: a 7-year prospective study with the ITI dental implant system. Int J Oral Maxillofac Implants 2004;19:247-59.

- Bressan E, Tomasi C, Stellini E, Sivolella S, Favero G, Berglundh T. Implant-supported mandibular overdentures: a cross-sectional study. Clin Oral Implants Res 2012;23:814-9.
- Chaffee NR, Felton DA, Cooper LF, Palmqvist U, Smith R. Prosthetic complications in an implant-retained mandibular overdenture population: initial analysis of a prospective study. J Prosthet Dent 2002;87: 40-4.
- Suzuki Y, Osada H, Kobayashi M, Katoh M, Kokubo Y, Sato J, et al. Long-term clinical evaluation of implant over denture. J Prosthodont Res 2012;56:32-6.
- Walton JN, MacEntee MI. Problems with prostheses on implants: a retrospective study. J Prosthet Dent 1994;71:283-8.
- Akça K, Çavuşoğlu Y, Sağirkaya E, Çehreli MC. Early-loaded one-stage implants retaining mandibular overdentures by two different mechanisms: 5-year results. Int J Oral Maxillofac Implants 2013;28:824-30.

Corresponding author:

Dr Burak Yilmaz

Department of Reconstructive Dentistry and Gerodontology School of Dental Medicine, University of Bern, Bern SWITZERLAND Email: Yilmaz.16@osu.edu

© 2021 The Authors. Published by Elsevier Inc on behalf of the Editorial Council of The Journal of Prosthetic Dentistry. This is an open access article under the CC BY-NC-ND license (http://creativecommons.org/licenses/by-nc-nd/4.0/). https://doi.org/10.1016/j.prosdent.2021.11.016