## **Hepatoma Research**

Review



# Sonography in surveillance for HCC in NAFLD patients

Pompilia Radu<sup>1</sup>, Jean Francois Dufour<sup>2</sup>

<sup>1</sup>Department of Visceral Surgery and Medicine, Inselspital, Bern University Hospital, University of Bern, Bern 3008, Switzerland. <sup>2</sup>Department for BioMedical Research, Visceral Surgery and Medicine, University of Bern, Bern 3008, Switzerland.

Correspondence to: Dr. Pompilia Radu, Department of Visceral Surgery and Medicine, Inselspital, Bern University Hospital, University of Bern, Murtenstrasse 35, MEM, F 808, Bern 3008, Switzerland. E-mail: iuliana-pompilia.radu@insel.ch

**How to cite this article:** Radu P, Dufour JF. Sonography in surveillance for HCC in NAFLD patients. *Hepatoma Res* 2022;8:38. https://dx.doi.org/10.20517/2394-5079.2022.42

Received: 15 Jul 2022 First Decision: 24 Aug 2022 Revised: 10 Sep 2022 Accepted: 29 Sep 2022 Published: 12 Oct 2022

Academic Editor: Guang-Wen Cao Copy Editor: Jia-Xin Zhang Production Editor: Jia-Xin Zhang

#### **Abstract**

Over the last decade, we have been facing a new aetiology responsible for the development of HCC - the non-alcoholic fatty liver disease (NAFLD). The prevalence of HCC development in this group is higher than that observed in the general population and in non-cirrhotic subjects with other causes of liver disease. Conventional ultrasound (US) is the first-line tool for HCC surveillance, but, in this population, it has a decreased diagnostic accuracy due to several particular features, including obesity and steatosis. Contrast-enhanced ultrasound (CEUS) appeared as a new branch of US due to its ability to depict the vascular architecture of all types of focal lesions (FLs). Nevertheless, CEUS has several limitations besides those inherited from US, which renders this method unreliable as the first-line HCC diagnostic tool and for HCC staging. Artificial intelligence eliminates operator limitations, which has led to an increased sensitivity and specificity of US. However, this approach is still in its early stages and more data are needed. Consequently, the purpose of the current study is to highlight the strengths and limits of US, along with its alternatives to HCC screening in NAFLD population.

**Keywords:** Non-alcoholic fatty liver disease, hepatocellular carcinoma, conventional ultrasound, contrast-enhanced ultrasound, artificial intelligence

## INTRODUCTION

Due to the associated co-morbidities (i.e., obesity, metabolic syndrome and type 2 diabetes mellitus) and



© The Author(s) 2022. **Open Access** This article is licensed under a Creative Commons Attribution 4.0 International License (https://creativecommons.org/licenses/by/4.0/), which permits unrestricted use, sharing, adaptation, distribution and reproduction in any medium or format, for any purpose, even commercially, as

long as you give appropriate credit to the original author(s) and the source, provide a link to the Creative Commons license, and indicate if changes were made.





complications, non-alcoholic fatty liver disease (NAFLD) has become one of the leading causes of morbidity and mortality globally, affecting approximately 25% of the world's population<sup>[1,2]</sup>. NAFLD is the most common aetiology of chronic liver disease as a major cause of cirrhosis and non-viral HCC. It is expected to become the leading aetiology for liver transplantation this decade<sup>[1,3]</sup>.

Cohort studies from Italy and the United States reported that the majority of NAFLD-related HCC patients are not diagnosed through regular surveillance, resulting in a more advanced HCC stage at diagnosis [4,5]. Furthermore, several authors reported that, despite a preserved liver function, these patients are generally older with more co-morbidities, which are factors that limit the use of curative treatment leading to a worse prognosis<sup>[5-7]</sup>. Although NAFLD has a relatively low risk of HCC development, the high prevalence of NAFLD in the population and the impact on health costs underline the importance of this aetiology. Developing a risk stratification model is essential in selecting the appropriate management for each patient. Published data indicate that male patients with NAFLD are more susceptible to developing HCC than women with NAFLD at fertile age, whereas ageing and menopause are associated with an increased risk in women with NAFLD<sup>[8]</sup>. A better understanding of carcinogenesis related to NAFLD would provide important information concerning the selection of the subset of patients with a higher risk for HCC development. Different metabolic co-morbidities, such as obesity and diabetes, are being incriminated, along with the pro-inflammatory status, Hispanic ethnicity and genetic predisposition [i.e., genetic polymorphisms in patatin-like phospholipase domain-containing protein 3 (PNPLA3), transmembrane 6, superfamily member 2 (TM6SF2), glucokinase regulator (GCKR), membrane bound O-acyltransferase domain-containing 7 (MBOAT7) and hydroxysteroid 17-beta dehydrogenase 13 (HSD17B13)][9]. However, there are currently no validated "risk scores for HCC development" aimed at selecting NAFLD patients [10].

At present, the European Association for the Study of the Liver (EASL) and the American Gastroenterology Association Clinical Practice (AASLD) Update recommend HCC screening for patients with cirrhosis and consider screening in advanced fibrosis (F3)<sup>[11-13]</sup>. Since HCC occurrence has also been reported in the F0-F2 NAFLD population, there are still concerns that the HCC risk occurrence is underestimated<sup>[14]</sup>. Unfortunately, ultrasound keeps a low sensitivity in diagnosing HCC during the very early stage. Furthermore, US is an inefficient tool for HCC diagnosis in the NAFLD population due to specific sound conditions. In this context, it is obvious that we need to update the diagnostic tool to identify NAFLD patients at risk and diagnose them at an early stage. In recent years, artificial intelligence (AI) has shown encouraging results. However, since it is still in its early stages, more data are requested before it can be used in the current practice.

## CONVENTIONAL ULTRASOUND AND COLOUR DOPPLER ULTRASOUND

The aim of US is to identify any area with a different echogenicity compared to the surrounding parenchyma and not to characterise it. *Hepatocarcinogenesis* is a multistep process that implies the changes within the tumour (i.e., fatty content, loosing of portal vessels, increasing arterial vascularity and necrosis). All these changes are reflected in the HCC appearance, leading to variable HCC features. Depending on its size, tumour echogenicity is defined as hypo (23%-54%), hyper (12%-38%) or mix echogenicity (17%-38%)<sup>[15]</sup>. The high intratumoral fat content found in 36.4% of HCC within 10-15 mm, increases the echogenicity of HCC lesions and may mimic the appearance of a hyperechogenic lesion, such as haemangioma<sup>[16]</sup>. Conversely, haemangiomas may appear hypoechoic in severe steatosis, mimicking an HCC lesion [Figure 1].

A "halo sign" is found in HCC with a fibrous capsule, but it can be found in benign tumours as well<sup>[15,17]</sup>. Thus, based only on the information provided by B mode, a differential diagnosis is not possible, and

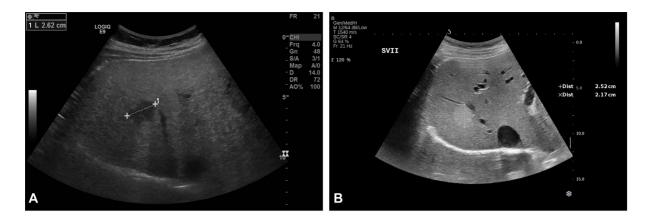

**Figure 1.** Liver haemangioma in a 40-year-old woman examined in the supine position. Conventional US revealed a hypoechoic lesion in segment VII and a liver parenchyma with an increased echogenicity (A). One year later, after the patient lost 10 kg, the known hypoechoic lesion described in segment VII had a hyperechoic appearance, typical for haemangiomas. The adjacent liver parenchyma had a significantly decreased echogenicity compared with the previous examination (B). Courtesy Dr. Delgado Gabriela, Department of Visceral Surgery and Medicine, Inselspital, Bern University Hospital, University of Bern, Bern 3008, Switzerland.

additional information concerning intratumoral vascularity is necessary [Figures 2 and 3].

Colour Doppler mode offers additional information concerning the lesion's vascularity without having the ability to establish the final diagnosis. The changes in intratumoral vascularisation that occur during tumour growth result in a shift from an afferent continuous waveform signal (HCC < 2 cm) to a pulsatile afferent flow with constant efferent flow and a very high pulsatility index (large HCC)<sup>[18,19]</sup>.

According to a meta-analysis by Singal *et al.*, US pooled sensitivity (Se) varied from 94% for detecting HCC at any stage to 63% for early-stage  $HCC^{[20]}$ . Tzartzeva *et al.* reported the same wide variation of pooled Se of US, from 84% for HCC at any stage to 47% for early  $HCC^{[21]}$ .

Deep localisation (i.e., segment IVa, VII or VIII) and subcapsular localisation have been associated with inappropriate tumour visualisation and a high rate of misdiagnosis<sup>[22,23]</sup>. An important aspect that needs to be considered in the NAFLD population is the associated obesity, which limits image quality. Ultrasound waves are attenuated at a rate of 0.63 dB per centimetre of fat<sup>[24]</sup>. This finding also explains why patients with predominant subcutaneous fat distribution have a lower US image quality than those with predominant visceral fat. As reported by Uppot *et al.*, the limitations in image quality start to become evident from the weight above 250 lbs.<sup>[25]</sup>. This was confirmed by Esfeh *et al.* who reported a decreased sensitivity from 59% (95%CI: 43%-74%) in non-obese patients to 19% (95%CI: 10%-28%) in obese patients (*P*-value < 0.001)<sup>[26]</sup>. Technical adjustments, such as the selection of the optimal sound frequency (a low sound frequency allows a higher penetration depth), changing gain and shifting the focus to a deeper region, are necessary to improve image quality<sup>[27]</sup>.

Another aspect that must be considered is the infiltrative pattern of HCC associated with an increased risk of surveillance failure compared to the nodular type  $(57.1\% \ vs. \ 2.1\%; P < 0.001)^{[28]}$ . Noteworthy, advanced HCC may coexist with a macrovascular invasion. Based on the thrombus echogenicity, US cannot differentiate between malignant and benign thrombus. Even though Colour Doppler can detect the presence of vessels, indicating malignity, the method's sensitivity is lower than  $20\%^{[29]}$  [Figure 4A and B]. Thus, US visualisation of macrovascular thrombosis requires further imaging with contrast agents.

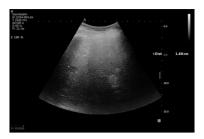

**Figure 2.** Conventional US revealed a hypoechoic lesion in segment VII in a 71-year-old man with non-alcoholic liver cirrhosis. Ultrasound attenuation can be observed in deep segments. The lesion was a hepatocellular carcinoma.

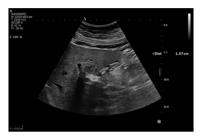

**Figure 3.** Conventional US revealed an isoechoic lesion with a hypoechoic halo in a 23-year-old woman diagnosed with non-alcoholic liver steatosis (arrow). CEUS examination followed, and, based on the contrast behaviour, the final diagnosis was focal nodular hyperplasia.

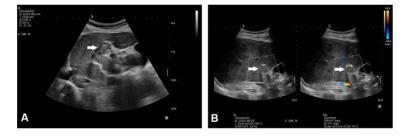

**Figure 4.** Thrombosis of portal vein (main, right and left branch) in a 62-year-old man recently diagnosed with NASH-related cirrhosis in B mode (A) and Doppler mode (B).

To improve the imagining surveillance, the American College of Radiology (ACR) released the Ultrasound Liver Imaging Reporting and Data System (US LI-RADS) algorithm in  $2017^{[30]}$ . According to the LI-RADS algorithm, the size determines the following steps to diagnosis. Lesions measuring less than 1 cm are challenging to be accurately characterised, regardless of the imaging method. Hence, cross-sectional imaging is not required, and short-term follow-up with repeat ultrasonography after 3-4 months is sufficient. If the tumour remains unchanged after two years of surveillance, malignancy is excluded, and the patient returns to the normal screening program. For lesions  $\geq 1$  cm in diameter, either quadruple-phase CT or dynamic contrast-enhanced MRI should be performed to establish the diagnosis [11,12].

### Contrast-enhanced ultrasonography

Contrast-enhanced ultrasonography (CEUS) enables physicians to assess the vascular architecture of focal hepatic lesions once detected by depicting the vessels against the background parenchyma. Currently, there are four ultrasound contrast agents (UCAs) approved by the Food and Drug Administration: SonoVue/Lumason (Bracco Suisse SA, Geneva, Switzerland), Definity/Luminity (Lantheus Medical Imaging, Inc., North Billerica, MA, USA), Optison (Perflutren Protein-Type A Microspheres Injectable

Suspension, GE Healthcare, Princeton, NJ) and Sonazoid (GE Healthcare AS, Oslo, Norway)<sup>[31]</sup>. Sonazoid is the only UCA with a hepatic parenchyma-specific Kupffer phase, enabling the physician to obtain images similar to MRI examination<sup>[32]</sup>. In April 2016, the United States Food and Drug Administration (FDA) approved Lumason for intravenous liver applications in children<sup>[33]</sup>.

Based on the arterial enhancement pattern and presence/absence of washout phenomena in the portal venous and delayed phases, the lesion can be characterised by CEUS. As a general rule, the lack of washout during the portal venous and late phase indicates a benign lesion, in which case the arterial enhancement pattern indicates the type of lesion [Figure 5A-C].

The typical contrast behaviour for HCC is arterial hyperenhancement followed by mild late or very late washout  $(> 60 \text{ s})^{[34,35]}$ .

In a recent meta-analysis of 53 studies, Zhang *et al.* reported that CEUS has a pooled Se of 85% and a Sp of  $91\%^{[36]}$ . For FL  $\leq 2$  cm, Huang *et al.* reported a sensitivity of 73.3% and a specificity of 97.1%, which is comparable to the Se and Sp of MRI<sup>[37]</sup>.

Contrast enhancement within the thrombus is a pathognomonic sign for tumour thrombosis, while no enhancement indicates benignity. CEUS has been reported to have high sensitivity and specificity (90.9% and 100%, respectively) in diagnosing malignant thrombus<sup>[30,31]</sup> [Figure 6].

In the NAFLD population, CEUS has a lower performance compared to conventional US due to the self-shadowing of microbubbles and the low mechanical index used during CEUS examination<sup>[38]</sup>.

Putz JF reported that, in patients with limited sound conditions (i.e., obesity and meteorism), the diagnostic accuracy was 92.6% compared with 98% in patients with good sound conditions<sup>[39]</sup>. Several strategies may be used to reduce these limitations, such as bringing the FL closer to the transducer (i.e., intercostal positioning of the transducer or supine position) and reducing or increasing the dose of UCA or the mechanical index depending on the FL localisation<sup>[40]</sup>.

EASL guidelines have endorsed CEUS as a second-line tool in patients with main contraindications or inconclusive contrast-enhanced computed tomography (CT) or magnetic resonance imaging (MRI)<sup>[9]</sup>.

## **Ultrasound Elastography**

Although elastographic techniques, such as point shear wave elastography (pSWE) and 2D-Shear wave elastography (2D-SWE), have been used for staging and monitoring liver fibrosis, several authors have used these techniques to evaluate the FL stiffness. According to the published data, benign FLs are softer than their malignant counterparts and indicate an ascending order of stiffness of FLLs: haemangiomas < FNH < HCC < metastases<sup>[36,41]</sup>. Of note, Dong *et al.* found an overlapping of the rigidity between different lesions, such as between HCC and FNH<sup>[42]</sup>. These overlaps result from the presence of fibrous tissue and the degree of vascularisation in the focal lesion; fibrous tissue tends to increase stiffness, while highly vascularised lesions tend to be softer<sup>[43]</sup>.

The deep location of FL, more than 8 cm from the skin, does not allow the measurement of stiffness<sup>[44,45]</sup>. Obesity seems to limit the successful rate of valid measurements of SWE. A meta-analysis by Hu X found that patients with successful SWE measurements had a lower body mass index than those with unsuccessful measurements<sup>[46]</sup>. Another limitation relates to the susceptibility of motion-related factors that can lead to

Figure 5. Incidentally, hyperechoic lesion with a hypoechoic halo in a 23-year-old woman diagnosed with non-alcoholic liver steatosis. A CEUS with SonoVue was performed. In the early arterial phase, there was a rapid spoke-wheel enhancement of the lesion (arrows) from the centre to the periphery (A). In portal venous (B) and late phase, the lesion remained iso-enhanced compared with adjacent liver parenchyma, indicating that the lesion is benign (C).

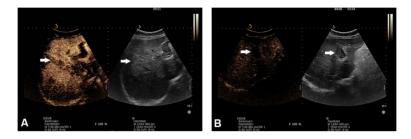

**Figure 6.** Thrombosis of portal vein (main, right and left branch) in a 62-year-old man recently diagnosed with NASH-related cirrhosis. At CEUS examination, with SonoVue, the thrombus presented arterial hyperenhancement (A) with washout in the late phase (B).

an inaccurate value, especially for lesions located in the left lobe. Furthermore, a high liver stiffness (i.e., cirrhosis) increases through compression the stiffness of a FL, making it difficult to differentiate a malignant lesion from a benign lesion<sup>[47]</sup>.

Nevertheless, despite being an imperfect diagnostic tool, the US elastography adds a new dimension to conventional US by providing additional information concerning the FL stiffness. Currently, ultrasound elastography is not recommended for the characterisation of FLs; however, in a few situations, FL stiffness may orientate the diagnosis<sup>[48]</sup>. Therefore, further studies are required to evaluate the accuracy of this method in the characterisation of FLs, especially in NAFLD patients.

Table 1 summarises the indications, advantages and disadvantages of conventional US, CEUS and US elastography

#### Artificial Intelligence as a potential future alternative

Artificial intelligence (AI) is a promising tool for radiologic diagnosis in several research studies with potential future applications in clinical practice. In medicine, two approaches have demonstrated promising results: machine learning (ML) and deep learning (DL) models. ML is a branch of AI based on the idea that the system can automatically improve based on its own experience. DL represents a subtype of ML models inspired by the neuroanatomy of the human brain, which uses many layers of artificial neurons called neural networks<sup>[49]</sup>. Convolutional neural networks (CNNs) are a subtype of DL that specialises in processing imaging data.

Despite the positive results, AI is confronted by several issues (i.e., the lack of standardisation of the used algorithms and software, the scarcity of data required to train the system, and the fact that data processing is still incomprehensible to users) that need to be resolved in order to become a reliable diagnostic tool in

Table 1. Indications, advantages and disadvantages of ultrasound and new derived branches

Method	Indications	Advances	Disadvantages
Ultrasonography	HCC surveillance for high-risk patients Guide percutaneous interventions (biopsies, MWA, RFA)	Inexpensive; fast, can be performed bedside; real-time; repeatable; no radiation exposure	Operator, patient and device dependency; deep location (i.e., VII, VIII, IV a) or subcapsular lesions might not be identified; cannot establish the nature of the lesion.
CEUS	Lesions' characterisation (i.e., malignant/benign, vascular malformation); guiding the percutaneous interventions (e.g., biopsy, MWA, RFA)	Real-time evaluation; relatively inexpensive; no induced nephrotoxicity and low-risk allergic reactions; repeatable; can depict the vascularity, allowing not only lesions' characterisation but also the necrotic/viable areas or inconspicuous lesions on US Has a higher accuracy in characterising pseudovascular lesions than CT or MRI (i.e., shunts)	Operator, patient and device dependency; cannot characterise deep or subcapsular located lesions; can evaluate only one lesion; thus, for multiple lesions located in different segments, multiple injections are needed Cannot exclude extrahepatic metastasis, and thus cannot be used for staging
US elastography	Evaluates liver stiffness; evaluates focal liver lesion's stiffness	Non-invasive method; repeatable; inexpensive	Operator, patient and device dependency; deeply located lesions cannot be evaluated; high sensitivity to motion (i.e., movements induced by heart, non-compliant patients); sampling bias; overlapping stiffness values between malignant and benign lesions

US: Conventional ultrasound; CEUS: contrast-enhanced ultrasound; CT: computer tomography; MRI: magnetic resonance; MWA: microwave; RFA: radiofrequency ablation.

clinical practice<sup>[50]</sup>.

Table 2 summarises several studies that have evaluated the feasibility of US-based AI in the diagnosis of HCC.

#### CONCLUSION

Conventional US is the mainstay in screening HCC high-risk patients. However, despite all the advantages and progressions made in ultrasonography, this method remains operator- and patient-dependent, which represents a real challenge, especially in the NAFLD-related HCC population.

The development of AI could potentially improve the power of US-based methods and, finally, benefit the patient for the early detection of NAFLD-related HCC. In the future, patients at risk of NAFLD-HCC may be screened using a combination of sonography imaging with liquid biopsy.

Table 2. Studies evaluating the feasibility of US-based artificial intelligence in the diagnosis of hepatocellular carcinoma

Autor, year	Images (n)	Method	Al vs. experienced physician (%)	FLL detection and characterisation	Reference
Hassan, 2017	110 images	DL	NA	Accuracy/Se/Sp HCC: 98.6%/98.3%/98.9% Overall accuracy: 97.2%	[51]
Yamakawa, 2019	446 videos	DL	Overall detection rate 89.8(95%Cl: 84.5-95) vs. 70.9(95%Cl:63-78.8)	Accuracy diagnosis Cysts/hemangiomas/HCC 98.1%/86.8%/86.3%	[52]
Schmauch et al., 2019	367 images	DL	NA	Lesion detection AUC: 0.935 HCC diagnosis AUC: 0.931	[53]
Nishida et al., 2022	Model 1:24.675 images Model-2 57.145 images Model-3 70,950 images	CNN 3 models	Overall detection 80; 81.8; 89.1 vs. 67.3	HCC diagnosis for each model Se: 64.6%, 68.1%, 67.5% Sp: 93.8%, 96.0%, 96.0% Overall Accuracy: 83.3% Hemangiomas diagnosis for each model Se: 91.2%, 94.6%, 94.6% Sp: 93.9%, 96.6%, 96.5% Cysts diagnosis for each model Se: 98.5%, 98.9%, 99.0% Sp: 98.7%, 98.8%, 98.8%	[54]
Tiyarattanachai et al., 2022	446 videos	CNN	Overall detection rate: 89.8 vs. 70.9	HCC detection: 100% (95%CI: 85.2%-100%) Cysts detection: 82.4% (95%CI: 69.5%-95.2%) Hemangiomas detection: 85.2% (95%CI: 71.8%-98.6%)	[55]

HCC: Hepatocellular carcinoma; NA: not available; Se: sensitivity, Sp: specificity; ML: machine learning; DL: deep learning; CNN: convolutional neural networks.

#### **DECLARATIONS**

## Acknowledgements

The graphical abstract was created with Biorender.

## **Authors' contributions**

Literature review and drafted the manuscript: Radu P Critical review of the manuscript for important intellectual content: Dufour JF All authors approved of the final version.

## Availability of data and materials

Not applicable.

## Financial support and sponsorship

None.

#### **Conflicts of interest**

All authors declare that there are no conflicts of interest.

## Ethical approval and consent to participate

Not applicable.

## **Consent for publication**

Not applicable.

#### Copyright

© The Author(s) 2022.

#### REFERENCES

- Younossi ZM, Koenig AB, Abdelatif D, Fazel Y, Henry L, Wymer M. Global epidemiology of nonalcoholic fatty liver disease-metaanalytic assessment of prevalence, incidence, and outcomes. *Hepatology* 2016;64:73-84. DOI PubMed
- 2. Younossi Z, Tacke F, Arrese M, et al. Global perspectives on nonalcoholic fatty liver disease and nonalcoholic steatohepatitis. Hepatology 2019;69:2672-82. DOI PubMed
- Caines A, Selim R, Salgia R. The Changing global epidemiology of hepatocellular carcinoma. Clin Liver Dis 2020;24:535-47. DOI PubMed
- Piscaglia F, Svegliati-Baroni G, Barchetti A, et al.; HCC-NAFLD Italian Study Group. Clinical patterns of hepatocellular carcinoma in nonalcoholic fatty liver disease: a multicenter prospective study. Hepatology 2016;63:827-38. DOI PubMed
- 5. Mittal S, Sada YH, El-Serag HB, Kanwal F, Duan Z, et al. Temporal trends of nonalcoholic fatty liver disease-related hepatocellular carcinoma in the veteran affairs population. *Clin Gastroenterol Hepatol* 2015;13:594-601.e1. DOI PubMed PMC
- 6. Than NN, Ghazanfar A, Hodson J, et al. Comparing clinical presentations, treatments and outcomes of hepatocellular carcinoma due to hepatitis C and non-alcoholic fatty liver disease. *OJM* 2017;110:73-81. DOI PubMed PMC
- Weinmann A, Alt Y, Koch S, et al. Treatment and survival of non-alcoholic steatohepatitis associated hepatocellular carcinoma. BMC Cancer 2015;15:210. DOI PubMed PMC
- 8. Lonardo A, Ballestri S, Chow PKH, Suzuki A. Sex disparity in hepatocellular carcinoma owing to NAFLD and non-NAFLD etiology: epidemiological findings and pathobiological mechanisms. *Hepatoma Res* 2020;6:83. DOI
- Golabi P, Rhea L, Henry L, Younossi ZM. Hepatocellular carcinoma and non-alcoholic fatty liver disease. Hepatol Int 2019;13:688-94. DOI PubMed
- 10. Ioannou GN. Epidemiology and risk-stratification of NAFLD-associated HCC. J Hepatol 2021;75:1476-84. DOI PubMed
- 11. Marrero JA, Kulik LM, Sirlin CB, et al. Diagnosis, staging, and management of hepatocellular carcinoma: 2018 practice guidance by the american association for the study of liver diseases. *Hepatology* 2018;68:723-50. DOI PubMed
- 12. Association for the Study of the Liver. Electronic address: easloffice@easloffice.eu., European Association for the Study of the Liver. EASL Clinical Practice Guidelines: Management of hepatocellular carcinoma. *J Hepatol* 2018;69:182-236. DOI
- 13. Omata M, Cheng AL, Kokudo N, et al. Asia-Pacific clinical practice guidelines on the management of hepatocellular carcinoma: a 2017 update. *Hepatol Int* 2017;11:317-70. DOI PubMed PMC
- 14. Chrysavgis L, Giannakodimos I, Diamantopoulou P, Cholongitas E. Non-alcoholic fatty liver disease and hepatocellular carcinoma: clinical challenges of an intriguing link. *World J Gastroenterol* 2022;28:310-31. DOI PubMed PMC
- Tanaka H. Current role of ultrasound in the diagnosis of hepatocellular carcinoma. J Med Ultrason (2001) 2020;47:239-55. DOI PubMed PMC
- Kutami R, Nakashima Y, Nakashima O, Shiota K, Kojiro M. Pathomorphologic study on the mechanism of fatty change in small hepatocellular carcinoma of humans. J Hepatol 2000;33:282-9. DOI PubMed
- 17. Hussain SM, Terkivatan T, Zondervan PE, et al. Focal nodular hyperplasia: findings at state-of-the-art MR imaging, US, CT, and pathologic analysis. *Radiographics* 2004;24:3-17; discussion 18. DOI PubMed
- 18. Tochio H, Tomita S, Kudo M, et al. The efferent blood flow of early hepatocellular carcinoma and borderline lesions: demonstration by color Doppler imaging. *J Med Ultrason* (2001) 2002;29:205-9. DOI PubMed
- Tochio H, Kudo M. Afferent and efferent vessels of premalignant and overt hepatocellular carcinoma: observation by color Doppler imaging. *Intervirology* 2004;47:144-53. DOI PubMed
- Singal AG, Pillai A, Tiro J. Early detection, curative treatment, and survival rates for hepatocellular carcinoma surveillance in patients with cirrhosis: a meta-analysis. PLoS Med 2014;11:e1001624. DOI PubMed PMC
- 21. Tzartzeva K, Obi J, Rich NE, et al. Surveillance imaging and alpha fetoprotein for early detection of hepatocellular carcinoma in patients with cirrhosis: a meta-analysis. *Gastroenterology* 2018;154:1706-1718.e1. DOI PubMed PMC
- Del Poggio P, Olmi S, Ciccarese F, et al.; Italian Liver Cancer (ITA.LI.CA) Group. Factors that affect efficacy of ultrasound surveillance for early stage hepatocellular carcinoma in patients with cirrhosis. Clin Gastroenterol Hepatol 2014;12:1927-33.e2. DOI PubMed
- 23. Kim YY, An C, Kim DY, Aljoqiman KS, Choi JY, Kim MJ. Failure of hepatocellular carcinoma surveillance: inadequate echogenic window and macronodular parenchyma as potential culprits. *Ultrasonography* 2019;38:311-20. DOI PubMed PMC
- Uppot RN, Sahani DV, Hahn PF, Gervais D, Mueller PR. Impact of obesity on medical imaging and image-guided intervention. AJR Am J Roentgenol 2007;188:433-40. DOI PubMed
- Uppot RN. Technical challenges of imaging & image-guided interventions in obese patients. Br J Radiol 2018;91:20170931. DOI PubMed PMC
- 26. Esfeh JM, Esfeh JM, Hajifathalian K, Ansari-Gilani K. Sensitivity of ultrasound in detecting hepatocellular carcinoma in obese patients compared to explant pathology. Clin Mol Hepatol 2019;26:54-9. DOI PubMed PMC
- 27. Karlas T, Blank V, Böhlig A. Diagnostic value of ultrasound in fatty liver disease. Ultraschall Med 2021;42:128-53. DOI PubMed
- 28. Sinn DH, Yi J, Choi MS, et al. Incidence and risk factors for surveillance failure in patients with regular hepatocellular carcinoma

- surveillance. Hepatol Int 2013;7:1010-8. DOI PubMed
- 29. Tarantino L, Ambrosino P, Di Minno MN. Contrast-enhanced ultrasound in differentiating malignant from benign portal vein thrombosis in hepatocellular carcinoma. *World J Gastroenterol* 2015;21:9457-60. DOI PubMed PMC
- 30. Morgan TA, Maturen KE, Dahiya N, Sun MRM, Kamaya A; American College of Radiology Ultrasound Liver Imaging and Reporting Data System (US LI-RADS) Working Group. US LI-RADS: ultrasound liver imaging reporting and data system for screening and surveillance of hepatocellular carcinoma. *Abdom Radiol (NY)* 2018;43:41-55. DOI PubMed
- 31. Dietrich CF, Nolsøe CP, Barr RG, et al. Guidelines and good clinical practice recommendations for contrast-enhanced ultrasound (CEUS) in the liver-update 2020 WFUMB in cooperation with EFSUMB, AFSUMB, AIUM, and FLAUS. *Ultrasound Med Biol* 2020;46:2579-604. DOI PubMed
- 32. Jang JY, Kim MY, Jeong SW, et al. Current consensus and guidelines of contrast enhanced ultrasound for the characterization of focal liver lesions. *Clin Mol Hepatol* 2013;19:1-16. DOI PubMed PMC
- 33. Seitz K, Strobel D. A milestone: approval of CEUS for diagnostic liver imaging in adults and children in the USA. *Ultraschall Med* 2016;37:229-32. DOI PubMed
- Vogel A, Cervantes A, Chau I, et al.; ESMO Guidelines Committee. Hepatocellular carcinoma: ESMO clinical practice guidelines for diagnosis, treatment and follow-up. Ann Oncol 2018;1;29(Suppl 4):iv238-55. DOI PubMed
- 35. Vogel A, Cervantes A, Chau I, et al. Correction to: "Hepatocellular carcinoma: ESMO clinical practice guidelines for diagnosis, treatment and follow-up". *Ann Oncol* 2019;30:871-3. DOI PubMed
- 36. Zhang J, Yu Y, Li Y, Wei L. Diagnostic value of contrast-enhanced ultrasound in hepatocellular carcinoma: a meta-analysis with evidence from 1998 to 2016. *Oncotarget* 2017;8:75418-26. DOI PubMed PMC
- 37. Huang Y, Song J, Zheng J, et al. Comparison of hepatic resection combined with intraoperative radiofrequency Ablation, or hepatic resection alone, for hepatocellular carcinoma patients with multifocal tumors meeting the university of California san Francisco (UCSF) criteria: a propensity score-matched analysis. *Ann Surg Oncol* 2020;27:2334-45. DOI PubMed
- 38. Lyshchik A, Kono Y, Dietrich CF, et al. Contrast-enhanced ultrasound of the liver: technical and lexicon recommendations from the ACR CEUS LI-RADS working group. *Abdom Radiol (NY)* 2018;43:861-79. DOI PubMed PMC
- 39. Putz FJ, Verloh N, Erlmeier A, et al. Influence of limited examination conditions on contrast-enhanced sonography for characterising liver lesions. Clin Hemorheol Microcirc 2019;71:267-76. DOI PubMed
- 40. Greis C. Technical aspects of contrast-enhanced ultrasound (CEUS) examinations: tips and tricks. Clin Hemorheol Microcirc 2014;58:89-95. DOI PubMed
- 41. Akdoğan E, Yılmaz FG. The role of acoustic radiation force impulse elastography in the differentiation of benign and malignant focal liver masses. *Turk J Gastroenterol* 2018;29:456-63. DOI PubMed PMC
- 42. Dong Y, Wang WP, Xu Y, et al. Point shear wave speed measurement in differentiating benign and malignant focal liver lesions. *Med Ultrason* 2017;19:259-64. DOI PubMed
- 43. Wu JP, Shu R, Zhao YZ, et al. Comparison of contrast-enhanced ultrasonography with virtual touch tissue quantification in the evaluation of focal liver lesions. *J Clin Ultrasound* 2016;44:347-53. DOI PubMed
- 44. Frulio N, Trillaud H, Perez P, et al. Acoustic radiation force impulse (ARFI) and transient elastography (TE) for evaluation of liver fibrosis in HIV-HCV co-infected patients. *BMC Infect Dis* 2014;14:405. DOI PubMed PMC
- 45. Taimr P, Klompenhouwer AJ, Thomeer MGJ, et al. Can point shear wave elastography differentiate focal nodular hyperplasia from hepatocellular adenoma. *J Clin Ultrasound* 2018;46:380-5. DOI PubMed PMC
- 46. Hu X, Huang X, Chen H, et al. Diagnostic effect of shear wave elastography imaging for differentiation of malignant liver lesions: a meta-analysis. *BMC Gastroenterol* 2019;19:60. DOI PubMed PMC
- 47. Hwang JA, Jeong WK, Song KD, Kang KA, Lim HK. 2-D Shear wave elastography for focal lesions in liver phantoms: effects of background stiffness, depth and size of focal lesions on stiffness measurement. *Ultrasound Med Biol* 2019;45:3261-8. DOI PubMed
- 48. Ferraioli G, Wong VW, Castera L, et al. Liver ultrasound elastography: an update to the world federation for ultrasound in medicine and biology guidelines and recommendations. *Ultrasound Med Biol* 2018;44:2419-40. DOI PubMed
- 49. LeCun Y, Bengio Y, Hinton G. Deep learning. *Nature* 2015;521:436-44. DOI PubMed
- 50. Calderaro J, Seraphin TP, Luedde T, Simon TG. Artificial intelligence for the prevention and clinical management of hepatocellular carcinoma. *J Hepatol* 2022;76:1348-61. DOI PubMed PMC
- 51. Hassan TM, Elmogy M, Sallam ES. Diagnosis of focal liver diseases based on deep learning technique for ultrasound images. *Arab J Sci Eng* 2017:42,3127-40. DOI
- 52. Yamakawa M, Shiina T, Nishida N, Kudo M. Computer aided diagnosis system developed for ultrasound diagnosis of liver lesions using deep learning. *IEEE*: 2019:2330-33. DOI
- 53. Schmauch B, Herent P, Jehanno P, et al. Diagnosis of focal liver lesions from ultrasound using deep learning. *Diagn Interv Imaging* 2019:100:227-33. DOI PubMed
- 54. Nishida N, Yamakawa M, Shiina T, et al.; JSUM A. I. investigators. Artificial intelligence (AI) models for the ultrasonographic diagnosis of liver tumors and comparison of diagnostic accuracies between AI and human experts. *J Gastroenterol* 2022;57:309-21. DOI PubMed PMC
- 55. Tiyarattanachai T, Apiparakoon T, Marukatat S, et al. The feasibility to use artificial intelligence to aid detecting focal liver lesions in real-time ultrasound: a preliminary study based on videos. *Sci Rep* 2022;12:7749. DOI PubMed PMC