

Research

Open Access

Narrow band imaging (NBI) during medical thoracoscopy: first impressions

Nicolas Schönfeld*, Carsten Schwarz, Jens Kollmeier, Torsten Blum, Torsten T Bauer and Sebastian Ott

Address: Lungenklinik Heckeshorn, HELIOS Klinikum Emil von Behring, Berlin, Germany

Email: Nicolas Schönfeld* - schoenfeld.berlin@t-online.de; Carsten Schwarz - carri.schwarz@t-online.de; Jens Kollmeier - jens.kollmeier@helios-kliniken.de; Torsten Blum - torstenblum@t-online.de; Torsten T Bauer - torsten.bauer@helios-kliniken.de; Sebastian Ott - S.R.Ott@web.de

* Corresponding author

Published: 26 August 2009

Received: 5 July 2009

Journal of Occupational Medicine and Toxicology 2009, 4:24 doi:10.1186/1745-6673-4-24

Accepted: 26 August 2009

This article is available from: <http://www.occup-med.com/content/4/1/24>

© 2009 Schönfeld et al; licensee BioMed Central Ltd.

This is an Open Access article distributed under the terms of the Creative Commons Attribution License (<http://creativecommons.org/licenses/by/2.0>), which permits unrestricted use, distribution, and reproduction in any medium, provided the original work is properly cited.

Abstract

Background: This is the first ever evaluation of narrow band imaging (NBI), an innovative endoscopic imaging procedure, for the visualisation of pleural processes.

Methods: The pleural cavity was examined in 26 patients with pleural effusions using both white light and narrow band imaging during thoracoscopy under local anaesthesia.

Results: In the great majority of the patients narrow band imaging depicted the blood vessels more clearly than white light, but failed to reveal any differences in number, shape or size. Only in a single case with pleura thickened by chronic inflammation and metastatic spread of lung cancer did narrow band imaging show vessels that were not detectable under white light.

Conclusion: It is not yet possible to assess to what extent the evidence provided by NBI is superior to that achieved with white light. Further studies are required, particularly in the early stages of pleural processes.

Thoracoscopy is the standard diagnostic procedure for investigating exudative pleural effusions and leads to a conclusive diagnosis for 95% of patients when carried out under local anaesthesia [1]. Thoracoscopy can also be employed for staging primary thoracic malignancies, i.e. malignant pleural mesotheliomas or primary malignant pulmonary tumours with possible pleural dissemination. Despite the high diagnostic yield of thoracoscopy under local anaesthesia, some patients still remain without a conclusive diagnosis or have to undergo a surgical procedure under general anaesthesia. Apart from the conventional white light, other imaging procedures that are said

to yield more information, especially as to the presence of a pleural tumour, have already been investigated, but the evidence has remained limited [2-4].

Narrow band imaging (NBI) is a new, alternative light-wavelength capture system that takes advantage of altered blood vessel morphology. Wavelengths of light in the visible spectrum are filtered from the illumination source, with the exception of narrow bands in the blue and green spectrum centered at 415 nm and 540 nm, coinciding with the peak absorption spectrum of oxyhemoglobin, making blood vessels more pronounced when viewed in

NBI mode [5]. We present the first ever results with NBI in a series of patients with pleural processes.

Methods

Medical thoracoscopy was performed under local anaesthesia and conscious sedation, using a prototype OLYMPUS XLTF-160 pleuravideoscope in single hole technique [6]. Following removal of the pleural fluid, the pleural cavity was inspected at first under white light and then under NBI as described elsewhere for bronchoscopy [5,7]. Afterwards, biopsies were taken from macroscopically altered sites. We used the OLYMPUS EVIS EXERA II video system (CV-180 videoprocessor and CLV-180 light source) manufactured by Olympus Medical Systems Corp., Japan. The findings were analysed retrospectively.

Results

The results are summarised in Table 1. A total of 15 women (median age 66 years) and 11 men (median age 64 years) with pleural effusions were examined. Biopsies of the parietal pleura or diaphragm were taken for all but one of these patients. Only in patient #26 NBI showed more vessels than white light (fig. 1 and 2). In all other patients, there was either no difference, or blood vessels merely appeared more prominent (example in fig. 3 and 4).

Discussion

Our first examinations of the pleural cavity with NBI have indicated that in cases with diffuse spread of malignant tumour no substantial improvement in diagnoses is to be expected. Whereas the blood vessels in the region of the tumour tissue that was already identifiable macroscopi-

Figure 2
Pleural cavity of patient #26, NBI.

cally were more clearly depicted, the number of changes rendered visible was no greater than with white light. This was also true for mesothelioma patients. In the two cases of non-specific pleuritis, in which the pleura did not appear to be essentially thickened, the visualisation of the blood vessels was similar under both white light and NBI.

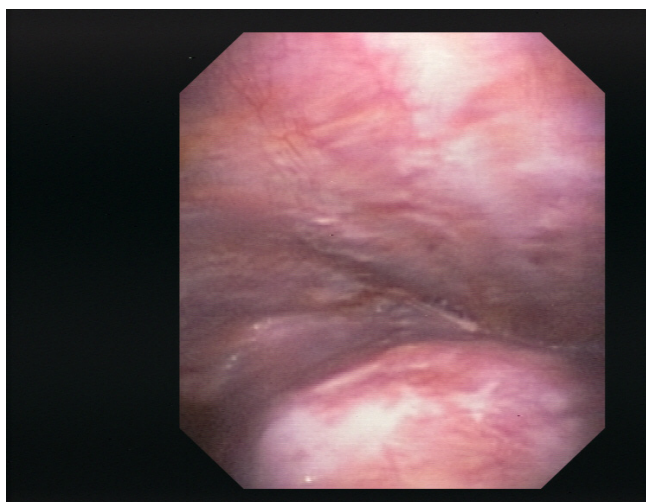

Figure 1
Pleural cavity of patient #26 (lung cancer (adenocarcinoma), chronic inflammatory changes), white light.

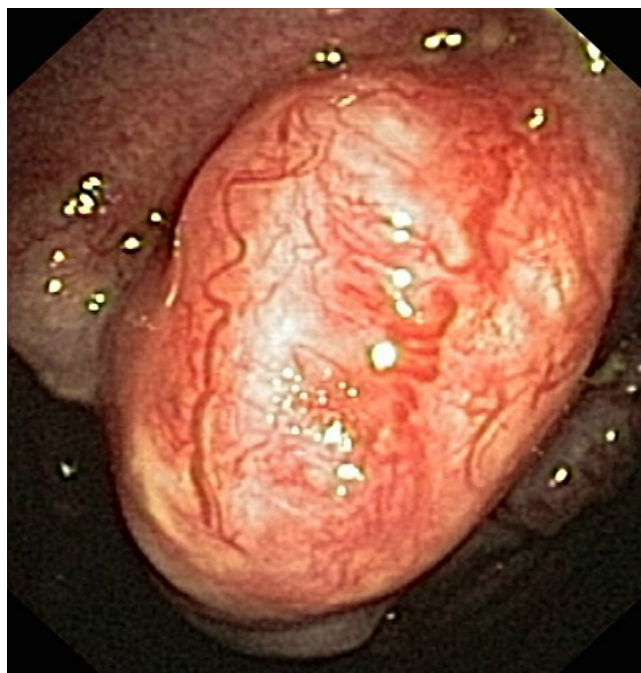

Figure 3
Pleural cavity of patient #2 (small cell lung cancer, large polyps), white light.

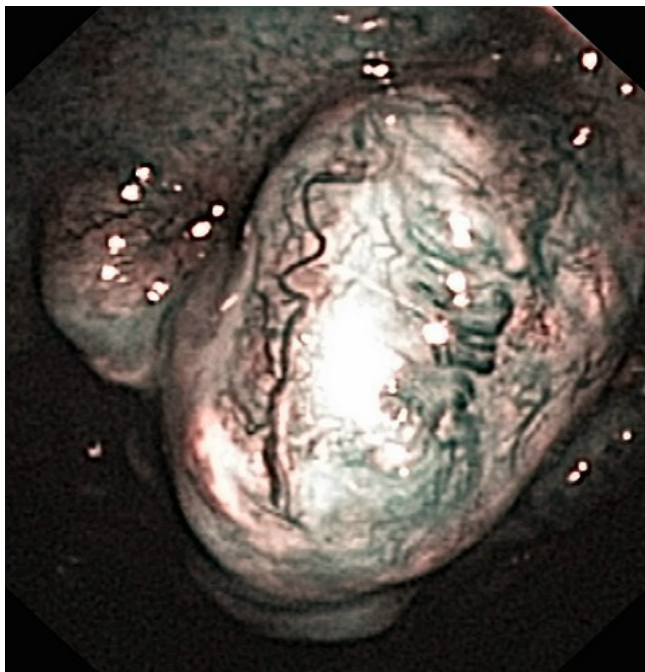

Figure 4
Pleural cavity of patient #2, NBI.

As was to be expected, NBI also failed to demonstrate any blood vessels in the deeper layers of pleural plaques typical of asbestos-related disease. However, a different situation was found in a single patient with pleura showing chronic inflammatory changes, besides tumour polyps. In this case distinctly more deeper blood vessels were identifiable than under white light. To what extent this observation is indicative of an actual diagnostic advantage cannot, however, be ascertained on the basis of this initial series.

Other groups having used different procedures such as fluorescence techniques reported to have found more exact indications of spreading of malignant pleural mesotheliomas [3,4]. However, the numbers of patients participating in these studies were so small that it has not as yet been possible to produce reliable evidence. It is possible that the same applies to NBI, in so far as in some cases mesotheliomas are associated with the development of a considerable amount of fibrotic tissue [8] and may thus not be identifiable histologically in biopsies taken under medical thoracoscopy. In such cases imaging of vascular structures in deeper layers of a thickened pleura could give some indication of from where the biopsy should best be taken. However, until considerably larger numbers of

Table 1: Results of thoracoscopy in all patients (n = 26)

Pat.	Gender	Age	Macroscopical findings	Histological diagnosis
1	female	81	chronic inflammation, pleural thickening (visceral and parietal)	chronic pleuritis (underlying disease: chronic renal failure)
2	male	74	multiple polyps (parietal)	small cell lung cancer
3	male	69	small nodes (parietal), adhesions	squamous-cell lung cancer
4	female	62	Adhesions, small nodes (parietal)	malignant mesothelioma
5	female	58	small confluent nodes (parietal)	breast cancer
6	male	59	pleural thickening (parietal)	lung cancer (adenocarcinoma)
7	female	81	large nodes (parietal and visceral), adhesions	malignant mesothelioma
8	male	47	large nodes (parietal), adhesions	malignant mesothelioma
9	female	65	small confluent nodes (parietal)	breast cancer
10	female	63	solitary node/polyp (parietal)	ovarian cancer
11	female	68	acute inflammation, adhesions, lymphangiectasis	breast cancer
12	male	64	small confluent nodes, polyps (parietal)	malignant mesothelioma
13	male	85	large nodes, polyps (parietal and visceral)	malignant mesothelioma
14	male	82	pleural plaques (parietal), adhesions	squamous-cell lung cancer
15	male	64	pleural plaques (parietal), small confluent nodes	malignant mesothelioma
16	female	88	multiple large nodes (parietal and visceral)	lung cancer (adenocarcinoma)
17	female	37	acute inflammation, adhesions, pleural thickening	tuberculous pleurisy
18	female	46	no abnormalities	inflammatory changes (underlying disease: squamous-cell lung cancer, effusion e vacuo)
19	female	63	subacute inflammation, pleural thickening	malignant mesothelioma
20	female	63	large nodes, polyps (parietal and visceral)	lung cancer (adenocarcinoma)
21	female	82	large confluent nodes, polyps (parietal and visceral)	malignant mesothelioma
22	male	64	multiple small nodes, polyps (parietal and visceral)	malignant mesothelioma
23	male	72	pleural thickening, solitary polyps	squamous-cell lung cancer
24	male	66	pleural thickening, adhesions	small cell lung cancer
25	female	80	large solitary nodes (parietal)	breast cancer
26	female	67	large solitary nodes (parietal) and chronic inflammatory changes	lung cancer (adenocarcinoma)

patients have been examined with NBI this remains speculation.

A second interesting question that could be investigated in future clinical studies with NBI in pleural processes is whether NBI were to be used intra-operatively to inspect the pleura before planned resection of lung cancer [9]. This would facilitate detection of any previously unobserved pleural dissemination at other locations. It is already common in surgery for small effusions associated with primary pulmonary malignomas to begin the operation under thoracoscopy and only to perform thoracotomy and continue with the resection if there are no signs of pleural dissemination. If possible, studies of this kind should not – as is so often done with innovative techniques – be carried out at only a single centre, but be performed as prospective, multicentre studies. It would thus be possible to arrive at a more objective assessment of such innovative techniques.

Abbreviations

NBI: narrow band imaging.

Competing interests of authors

The authors declare that they have no competing interests.

Authors' contributions

All authors have taken part in the procedures (thorascopies) and, thus, the interpretation of clinical and endoscopic findings. Drs. Schönfeld, Bauer und Ott have in particular contributed to the retrospective analysis and interpretation of data.

References

- Loddenkemper R: **Thoracoscopy – state of the art.** *Eur Respir J* 1998, **11**:213-221.
- Prosst RL, Winkler S, Boehm E, Gahlen J: **Thoracoscopic fluorescence diagnosis (TFD) of pleural malignancies: experimental studies.** *Thorax* 2002, **57**:1005-1009.
- Chrysanthidis MG, Janssen JP: **Autofluorescence videothoracoscopy in exudative pleural effusions: preliminary results.** *Eur Respir J* 2005, **26**:989-992.
- Baas P, Triesscheijn M, Burgers S, van Pel R, Stewart F, Aaldres M: **Fluorescence detection of pleural malignancies using 5-aminolaevulinic acid.** *Chest* 2006, **129**:718-724.
- Vincent BD, Fraig M, Silvestri GA: **A pilot study of narrow-band imaging compared to white light bronchoscopy for evaluation of normal airways and premalignant and malignant airways disease.** *Chest* 2007, **131**:1794-1799.
- Munavvar M, Khan MA, Edwards J, Wagaruddin Z, Mills J: **The autoclavable semirigid thoracoscope: the way forward in pleural disease?** *Eur Respir J* 2007, **29**:571-574.
- Shibuya K, Hoshino H, Chiyo M, Iyoda A, Yoshida S, Sekine Y, Iizasa T, Saitoh Y, Baba M, Hiroshima K, Ohwada H, Fujisawa T: **High magnification bronchovideoscopy combined with narrow band imaging could detect capillary loops of angiogenic squamous dysplasia in heavy smokers at high risk for lung cancer.** *Thorax* 2003, **58**:989-995.
- Cury PM, Butcher DN, Corrin B, Nicholson AG: **The use of histological and immunohistochemical markers to distinguish pleural malignant mesothelioma and in situ mesothelioma from reactive mesothelial hyperplasia and reactive pleural fibrosis.** *J Pathol* 1999, **189**:251-257.
- Sebastián-Quetglás F, Molins L, Baldó X, Buitrago J, Vidal G, Spanish Video-assisted Thoracic Surgery Study Group: **Clinical value of video-assisted thoracoscopy for preoperative staging of non-small cell lung cancer. A prospective study of 105 patients.** *Lung Cancer* 2003, **42**:297-301.

Publish with **BioMed Central** and every scientist can read your work free of charge

"BioMed Central will be the most significant development for disseminating the results of biomedical research in our lifetime."

Sir Paul Nurse, Cancer Research UK

Your research papers will be:

- available free of charge to the entire biomedical community
- peer reviewed and published immediately upon acceptance
- cited in PubMed and archived on PubMed Central
- yours — you keep the copyright

Submit your manuscript here:
http://www.biomedcentral.com/info/publishing_adv.asp

