

Cite this article as: Etz CD, Weigang E, Hartert M, Lonn L, Mestres CA, Di Bartolomeo R *et al.* Contemporary spinal cord protection during thoracic and thoracoabdominal aortic surgery and endovascular aortic repair: a position paper of the vascular domain of the European Association for Cardio-Thoracic Surgery. *Eur J Cardiothorac Surg* 2015;47:943–57.



Contemporary spinal cord protection during thoracic and thoracoabdominal aortic surgery and endovascular aortic repair: a position paper of the vascular domain of the European Association for Cardio-Thoracic Surgery[†]

Christian D. Etz^{a,†}, Ernst Weigang^{b,†}, Marc Hartert^c, Lars Lonn^d, Carlos A. Mestres^{e,f}, Roberto Di Bartolomeo^g, Jean E. Bachet^h, Thierry P. Carrelⁱ, Martin Grabenwöger^j, Marc A.A.M. Schepens^k and Martin Czerny^{l,m,*}

^a Department of Cardiac Surgery, Herzzentrum Leipzig-University Hospital, Germany and Mount Sinai School of Medicine, New York, NY, USA

^b Department of Vascular and Endovascular Surgery, Evangelisches Krankenhaus St. Hubertus, Berlin, Germany

^c Department of Cardiothoracic and Vascular Surgery, University of Mainz, Mainz, Germany

^d Department of Vascular Surgery and Cardiovascular Radiology, Faculty of Health Science, Rigshospitalet Copenhagen, Copenhagen, Denmark

^e Department of Cardiovascular Surgery, Hospital Clinic Barcelona, Spain

^f Heart and Vascular Institute, Cleveland Clinic Abu Dhabi, Abu Dhabi, United Arab Emirates

^g Department of Cardiovascular Surgery, Policlinico Sant'Orsola-Malpighi, Università di Bologna, Bologna, Italy

^h Nogent sur Marne, France

ⁱ Department of Cardiovascular Surgery, Inselspital, University Hospital Bern, Bern, Switzerland

^j Department of Cardiovascular Surgery, Hospital Hietzing, Vienna, Austria

^k Department of Cardiothoracic Surgery, AZ Sant-Jan, Brugge, Belgium

^l Department of Cardiovascular Surgery, University Hospital Zurich, Zurich, Switzerland

^m Department of Cardiovascular Surgery, University Heart Center Freiburg – Bad Krozingen, Freiburg, Germany

* Corresponding author. Department of Cardiovascular Surgery, University Heart Center Freiburg – Bad Krozingen, Hugstetterstrasse 55, 79106 Freiburg, Germany. Tel: +49-761-27028180; fax: +49-761-27025500; e-mail: martin.czerny@uniklinik-freiburg.de (M. Czerny).

Received 1 September 2014; received in revised form 14 January 2015; accepted 29 January 2015

Abstract

Ischaemic spinal cord injury (SCI) remains the Achilles heel of open and endovascular descending thoracic and thoracoabdominal repair. Neurological outcomes have improved coincidentally with the introduction of neuroprotective measures. However, SCI (paraplegia and paraparesis) remains the most devastating complication. The aim of this position paper is to provide physicians with broad information regarding spinal cord blood supply, to share strategies for shortening intraprocedural spinal cord ischaemia and to increase spinal cord tolerance to transitory ischaemia through detection of ischaemia and augmentation of spinal cord blood perfusion. This study is meant to support physicians caring for patients in need of any kind of thoracic or thoracoabdominal aortic repair in decision-making algorithms in order to understand, prevent or reverse ischaemic SCI. Information has been extracted from focused publications available in the PubMed database, which are cohort studies, experimental research reports, case reports, reviews, short series and meta-analyses. Individual chapters of this position paper were assigned and after delivery harmonized by Christian D. Etz, Ernst Weigang and Martin Czerny. Consequently, further writing assignments were distributed within the group and delivered in August 2014. The final version was submitted to the *EJCTS* for review in September 2014.

Keywords: Spinal cord injury • Surgery • TEVAR • Thoracic aorta • Thoracoabdominal aorta

BACKGROUND

Over half a century after the first successful surgery for aneurysms of the descending thoracic aorta (DTA) and thoracoabdominal aorta (TAAA) by Etheredge (in 1955) and De Bakey (in 1956),

ischaemic spinal cord injury (SCI) remains the most devastating complication after repair by any modality. In 1993, Svensson described the risk of SCI after open surgery according to the 'Crawford classification'—15% of Type I, 31% of Type II, 7% of Type III and 4% of Type IV aneurysm patients suffered post-operative SCI. In the past two decades, the neurological outcome of open DTA/TAAA repair has improved coincidentally with the introduction of several neuroprotective adjuncts and by cerebrospinal fluid (CSF) drainage [1–9]. In spite of numerous

[†] Presented at the 28th Annual Meeting of the European Association for Cardio-Thoracic Surgery, Milan, Italy, 11–15 October 2014.

[†] The first two authors contributed equally to this work.

strategies designed to reduce the risk of SCI, its occurrence is relevant [1, 3, 4, 10–15] (Tables 1 and 2).

Thoracic endovascular aortic repair (TEVAR) offers a less-invasive approach diminishing the magnitude of repair-associated injury by avoiding thoracotomy and aortic cross-clamping, minimizing perioperative end-organ ischaemia and the insult to the respiratory system, but is still associated with a significant risk of SCI.

In 2007, Coselli presented the largest series of open TAAAs so far of 2286 patients reflecting a significant improvement in spinal cord protection with 3.3% for Type I, 6.3% for Type II, 2.6% for Type III and 1.4% for Type IV TAAAs—the current benchmark for endovascular repair. SCI is an individual disaster with a profound impact on early mortality, longevity and healthcare cost, and eventually a significant socioeconomic issue [16, 17]. Conrad *et al.* [18] stratified SCI after open and endovascular DTA/TAAA repair by deficit severity and determined its impact on early and late survival: the 30-day mortality was significantly higher in patients with SCI (and varied with the severity of the SCI); 5-year mortality more than doubled with SCI and reached 100% among patients with flaccid paralysis.

The final goal to eliminate SCI has not yet been reached. Since ischaemic SCI is multifactorial in origin, contemporary spinal cord protection requires an integrated strategy and a multimodality approach. The successful treatment of the—often old and frail—patient with extensive aortic pathology remains a challenge for all members of the multidisciplinary aortic team.

Common risk factors for SCI after DTA/TAAA repair are the following: (i) Aneurysm extent—related to the number of segmental arteries (SAs) compromised, e.g. occluded, sacrificed or reimplanted during repair, (ii) location—aneurysms affecting the lumbar region

(with less robust collateralization when compared with the thoracic region where intercostal arteries (ICAs) provide instant back-up flow originating, e.g. from both internal mammary arteries), (iii) extended aortic cross-clamp times during open repair—particularly when adding prolonged (normothermic, or only mild-to-moderate hypothermic) distal circulatory arrest to segmental inflow compromise [19–21], while deep hypothermic circulatory arrest (DHCA) and distal aortic perfusion might be protective [19, 22–27] and (iv) perioperative hypotension [e.g. after weaning from CBP [28], or during the early postoperative period (e.g. during temporary atrial fibrillation) [29, 30]]—presenting a widely underestimated risk factor responsible for a significant number of cases of postoperative ischaemic injury resulting in delayed-onset SCI: up to 83% of all patients developing SCI after open repair and 87% of cases after endovascular repair, respectively [19, 29, 31–35].

After TEVAR and open repair, a ‘post-implantation syndrome’ may aggravate the risk for delayed SCI [36]. Recent advances in the understanding of the anatomy and physiology of the collateral network supplying the spinal cord have led to a new experimental strategy of the ‘staged repair’ [37, 38]. This strategy has been validated in a retrospective analysis, might be applicable to open and endovascular repair and might be particularly suitable for hybrid repairs. Nonetheless, reoperative DTA/TAAA repair might be significantly safer with hypothermic circulatory arrest (HCA) for two reasons: it protects the cord from intraoperative ischaemic insults by decreasing metabolism; secondly, it reduces the incidence of postoperative haemodynamic instability resulting from intraoperative visceral ischaemia [23, 25, 29].

Based on these considerations, contemporary concepts for perioperative spinal cord protection involve the following: (i) the maintenance of higher than normal arterial blood pressure values, (ii) the drainage of CSF and (iii) the reattachment of critical SAs in open repair (particularly if staging is not an option) [5, 13, 29, 39–43]. The prevention of spinal cord ischaemia requires the knowledgeable use of these adjuncts and a thorough understanding of the anatomy and physiology of spinal cord blood supply, the appropriate monitoring modalities and the characteristics of haemodynamic support, surgical and interventional techniques, and their interaction.

INTRODUCTION

Aortic disease, including DTA and TAAA, is the 12th leading cause of overall death in the USA: between 43 000 and 47 000 patients die annually in the USA from diseases of the aorta and its branches [44]. While the exact numbers for Europe are not readily available, an estimated 110 000–125 000 Europeans die annually from aortic disease. The natural history of DTA/TAAA is devastating and the 5-year survival rates range 13–50% [45–48]. The majority of patients with DTA/TAAA are in their 60s, 70s and 80s and have difficulties in tolerating the physiological insult of open surgical repair. In Europe, probably fewer than 5000 (<2000 in the USA) DTA/TAAA per year are treated, with a hospital mortality rate of up to 20% and a 1-year survival rate of only 60–70%; as a consequence, probably 4 of 5 patients with DTA/TAAA decline or are not offered surgery because it is anticipated that they will have prohibitive operative mortality and morbidity.

Open repair and TEVAR both severely compromise the blood supply to the spinal cord: by extensive SA sacrifice during surgery, the simultaneous SA occlusion with the deployment of covered stent-grafts or the interruption of collateral perfusion during aortic

Table 1: Classes of recommendation

Class	Definition
I	Evidence and/or general agreement that a given treatment or procedure is beneficial, useful, effective Suggested wording to use—is recommended/is indicated
II	Conflicting evidence and/or divergence of opinion about the usefulness/efficacy of the given treatment or procedure
IIa	Weight of evidence/opinion is in favour of usefulness/efficacy Suggested wording to use—should be considered
IIb	Usefulness/efficacy is less well established by evidence/opinion Suggested wording to use—may be considered
III	Evidence or general agreement that the given treatment or procedure is not useful/effective and in some cases may be harmful Suggested wording to use—is not recommended

Table 2: Levels of evidence

Levels	Definition
A	Data derived from multiple randomized clinical trials or meta-analyses
B	Data derived from a single randomized clinical trial or large non-randomized studies
C	Consensus of opinion of experts and/or small studies, retrospective studies, registries

cross-clamping (or with large-bore sheaths in place during prolonged endovascular procedures) leaving the hypogastric arteries not being perfused and the collateral network thus being deprived of its major distal inflow source. Accordingly, the major risk factors for ischaemic SCI during TAA/A repair are the following: (i) the extent of aortic graft replacement or endovascular coverage (i.e. the complexity of the repair), (ii) the presence of acute aortic dissection—particularly, with extensive, acute SA malperfusion due to the formation of a false lumen and (iii) the degree of urgency (i.e. limited time for proper planning, no option for staging or perioperative haemodynamic instability). The risk may vary in the range 4–7% after TEVAR for DTA, 2–28% after elective descending aortic surgery and up to 40% after emergency repair of extensive TAAAs (Table 3).

The impact of prior distal aortic operations—i.e. abdominal aortic aneurysm repair—on SCI risk after reoperative surgery for more proximal aortic disease affecting the descending or the TAAA has been the focus of controversial expert debates. Retrospective series suggest a decreased risk of acute SCI, also supported by experimental evidence and the concept of a ‘staged repair’—while others discuss an increase in the risk of SCI [37, 38, 55–57]. The key to understanding the pathophysiology behind reoperative repair might be to assess how the previous repair affected the collateral inflow—i.e. if the hypogastric arteries have been sacrificed or the left subclavian artery has been overstented, the risk during subsequent repair might be increased.

The pathophysiology of SCI in DTA/TAAA surgery is essentially an ischaemia–infarction model caused by a variety of mechanisms (Table 4). It has been assumed that injury arises primarily as a consequence of two mechanisms: (i) an intraoperative insult after temporary interruption of spinal cord blood supply during surgery of duration sufficient to irreversibly damage cell bodies and nerve tracts in the spinal cord and (ii) the second insult was thought to occur postoperatively: permanent reduction in blood supply secondary to sacrifice of critical blood vessels—the thoracic (intercostal) and lumbar SAs—to a level incompatible with cord viability.

While the first pathomechanism primarily affects open surgical repair, the *second* mechanism also *limits endovascular repair* due to the sudden simultaneous occlusion of SA inflow when a stent-graft is deployed. In addition, perfusion to the hypogastric arteries supplying distal collateral inflow may be compromised by large-bore sheaths during the procedure. Starting with aortic cross-clamping or circulatory arrest during open aortic repair and followed by the sacrifice or exclusion of SAs, arterial blood supply to the spinal cord is acutely reduced, possibly triggering oedema and subsequently an increased production of CSF (Fig. 1). Elevated CSF pressure generates a gradient hindering arterial blood from entering the spinal canal, and arterial blood supply to the spinal cord is progressively reduced leading to a vicious circle of progressive ischaemic SCI.

Significant progress has been made in understanding the paraspinous and intraspinal arterial collateral network supporting the spinal cord during deprivation of major sources of direct arterial blood supply [37, 58]. Contemporary strategies to prevent acute SCI in DTA/TAAA surgery or TEVAR primarily aim at minimizing the duration of ischaemia during procedures by means of improving perfusion pressure and flow as well as tissue oxygen delivery, and enabling early detection of spinal cord ischaemia to permit immediate intervention (Table 5). Intraoperatively, numerous adjuncts have been implemented to reduce SCI. Currently, left heart bypass (LHB), CSF drainage, reimplantation of the most important SAs, hypothermia and maintenance of an adequate mean arterial pressure (MAP) are thought to be effective measures.

Electrophysiological assessment is helpful in detection of ischaemia in the monitored neural tracts, the use somatosensory evoked potentials (SSEPs) or motor evoked potentials (MEPs) and has been studied extensively in thoracoabdominal aortic surgery and TEVAR. Additionally, these methods might be able to detect situations of marginal blood flow resulting in neuronal dysfunction (i) at a time when the neurons are still salvageable and the insult is potentially reversible and (ii) allowing for guidance of therapeutic interventions to relieve acute ischaemia.

SPINAL CORD BLOOD SUPPLY

Arterial blood supply to the spinal cord is provided by the anterior spinal artery (ASA) arising cranially from both vertebral arteries to supply its anterior portion. A pair of posterior spinal arteries (PSAs) also arising from the vertebral arteries supplies the posterior spinal cord. Caudally, the ASA receives arterial collateral blood from the internal iliac arteries and the sacral arteries, and from the inferior mesenteric artery. Additional supply is provided by paired intercostal and lumbar SAs that originate from the DTA and abdominal aorta (Fig. 2A).

Two different paradigms are used to explain the elusive nature of spinal cord circulation, one based on anatomical (direct, segmental supply) and the other on less anatomical and rather dynamic demand-depending (collateral) blood supply [42]. A thorough understanding of the anatomy of the blood supply of the spinal cord appears essential for developing strategies to prevent SCI. Direct visualization of these vessels is arduous and most surgeons therefore continue to rely on a few classic anatomical studies. The most influential of these has been the treatise by Albert W. Adamkiewicz (1850–1921), whose meticulously detailed drawings suggest that the most important input to the ASA is a single dominant branch of an SA in the lower thoracic or upper lumbar region, which is now often referred to as the Artery of Adamkiewicz, who in 1881 published his thesis entitled, *Die Blutgefäesse des menschlichen Rueckenmarks* at the University of Cracow [59]. His concept became the accepted doctrine for *over a century*—and the rationale to justify reimplantation of intercostals and lumbar arteries in TAAA surgery—even after Guy Lazorthes in 1971 postulated a new concept he had developed since the 1960s, based on three main arteries, each arising from several regional segmental arteries, supplying the cervical, thoracic and lumbosacral region of the spinal cord [60–62].

The clinical relevance of these concepts is controversial: the opponents of Adamkiewicz argue that SA reimplantation during TAA/A repair is the best possible strategy for preserving spinal cord blood supply [63–68]. Despite various painstaking and inventive attempts to avoid ischaemic SCI with this approach, there continues to be a definite, seemingly irreducible incidence of SCI after treatment of extensive TAAA [65, 68–70]. Furthermore, reattaching intercostal or lumbar SAs—a daunting undertaking during open surgical repair—is not possible with current endovascular techniques. (Table 3 summarizes the incidence of SCI after both open surgical and endovascular repair.)

Imaging techniques to identify SAs are considered critical to spinal cord function are controversial. In the 1990s, selective intercostal angiography was introduced to preoperatively identify the Artery of Adamkiewicz [63, 65]. Then, radiological imaging technology evolved and Nojiri *et al.* [71] proposed preoperative detection of the Artery of Adamkiewicz using intra-arterial computed tomographic angiography. Recently, it became possible to identify

Table 3: Contemporary incidence of ischaemic SCI with permanent dysfunction according to aneurysm extent—reported by international centres of excellence in endovascular (TEVAR) and open surgical aortic repair

	Year	N	Incidence of ischaemic SCI with permanent dysfunction according to aneurysm extent				Technical/perioperative management			
			DTA (%)	Thoracoabdominal/Crawford (%)				Segmental arteries	CSF drainage	Neuromonitoring
				Type I	Type II	Type III	Type IV			
Endovascular (TEVAR)										
Greenberg <i>et al.</i> [32]	2008	352	1	10	19	5	3	Occluded	Yes ^a	None
Gravereaux <i>et al.</i> [49]	2001	53	5.7	^b	^b	^b	^b	Occluded	Yes, with extensive coverage	None
Conrad <i>et al.</i> [18]	2008	105	7	^b	^b	^b	^b	Occluded	Yes	None
Bavaria <i>et al.</i> [50]	2007	140	3	^b	^b	^b	^b	Occluded	Not consistently	None
Feezor <i>et al.</i> [51]	2008	326	10	^b	^b	^b	^b	Occluded	None in most patients	None
Stone <i>et al.</i> [52]	2006	74	10.4 ^c	^b	^b	^b	^b	Occluded	^d	None
Open surgery										
Greenberg <i>et al.</i> [32]	2008	372	1	14	22	10	2	Reimplanted or bypassed	Yes ^a	None
Conrad <i>et al.</i> [18] ^e	2008	471	7	24	20	13	2	Reimplanted T9-L1, if patent	Yes	None
Fehrenbacher <i>et al.</i> [22] ^f	2010	343	1	4.3	5.4	3.1	0	Reimplanted T8—coeliac axis	Not routinely	MEP
Coselli <i>et al.</i> [11] ^g	2007	2286	^b	3.3	6.3	2.6	1.4	Reimplanted in 61%	In 27%	None
Bavaria <i>et al.</i> [50]	2007	94	14 ^h	^b	^b	^b	^b	^d	Not consistently	None
Zoli <i>et al.</i> [53]	2010	609	2.3	2.5	11.5	3.9	2.2	Total sacrifice	In 59%	MEP/SSEP
Sundt <i>et al.</i> [30]	2011	99	3 ⁱ	0	0	0	0	Reimplanted, T9-L1	None	None
Schepens <i>et al.</i> [54]	2009	571	^b	Overall paraplegia 5.3%, paraparesis 3%				Reimplanted, T8-L1	Yes	MEP/SSEP
Safi <i>et al.</i> [39]	2005	1106	^d	^d	10.7%	^d	^d	No reimplant in 61%	Yes	None
Stone <i>et al.</i> [52]	2006	83	7.2 ^c	^b	^b	^b	^b	^d	^d	Not reported

Perfusion, temperature and the anaesthesiological perioperative management for open repair varied significantly among reference centres, e.g. Sundt *et al.*: DHCA at 18°C; Schepens *et al.*: moderate hypothermia at 32°C, DHCA only if proximal clamping is impossible; Zoli *et al.*: full cardiopulmonary bypass, partial cardiopulmonary bypass, left heart bypass and DHCA.

SCI: spinal cord injury; TEVAR: thoracic endovascular aortic repair; DTA: descending thoracic aorta; CSF: cerebrospinal fluid; MEP: motor evoked potential; SSEP: somatosensory evoked potential; DHCA: deep hypothermic circulatory arrest.

^aAt the discretion of the treating physician.

^bExcluded.

^cDTA patients treated for degenerative pathology excluding ruptures.

^dNot reported.

^eIntraoperative epidural cooling (EC) to 25–27°C until reperfusion of the lower extremities.

^fSingularly operated in DHCA, SA reimplant, no CSF drain (!).

^gSelective perfusion (balloon catheters) to the coeliac and superior mesenteric arteries, renals intermittently with 4°C crystalloid, left heart bypass in 40%, 60% 'clamp-and-sew' 32–34°C.

^hThe Gore TAG non-randomized multicentre trial: significantly higher incidence of symptomatic aneurysms (38 vs 21%, $P = 0.007$) in the surgical control group, historically and retrospectively acquired; surgeons performing the open procedures were from various surgical backgrounds; there was a variable volume of thoracic aortic surgery performed in each contributing centre, and a variable use of spinal cord protection techniques. For example, in the open repair group 75% of the paraplegic patients died in hospital.

ⁱDelayed paraplegia secondary to persistent hypotension; the comparison is not representative as patient characteristics are not uniform, e.g. urgent/emergent procedures—see original data for details.

Table 4: Mechanisms of spinal cord ischaemia in open repair and during thoracic endovascular aortic repair (TEVAR)

Insult	Effect
Open repair	
(Prolonged) aortic cross-clamping	Acute loss of direct (SAs) and indirect (collateral network) cord perfusion
Decrease in mean arterial pressure (e.g. due to anaesthesia and extracorporeal circulation)	Insufficient spinal cord perfusion pressure (resulting in acute, generalized malperfusion of the cord)
Increase in CSF pressure	Counteracts spinal cord perfusion pressure triggering a 'spinal compartment syndrome'
Loss of critical SAs	Acute loss of direct spinal cord perfusion
Insufficient distal perfusion pressure (on pump/no pulsatility)	Inadequate distal inflow to the collateral network
Arterial steal phenomenon via patent SAs after opening the aneurysm sac	Reduced SCPP → oedema of the spinal cord
Reperfusion injury after cross-clamping	Spinal cord oedema (beginning a 'vicious cycle')
Postoperative thrombosis of the spinal cord-supplying vessels	May be responsible for delayed paraplegia (e.g. after TEVAR)
TEVAR	
TEVAR covering of left subclavian artery, intercostal and lumbar SAs, hypogastric arteries and sacral arteries	Reduction in proximal, medial and distal direct and collateral arterial blood flow to the spinal cord
Previous distal aortic surgery	If the hypogastric axis was compromised/sacrificed, distal collateral inflow is compromised
Severe peripheral vascular disease	Reduction in (predominantly distal) collateral inflow also due to the impairment of flow provided to the collateral network by the hypogastric arteries

CSF: cerebrospinal fluid; SA: segmental arteries.

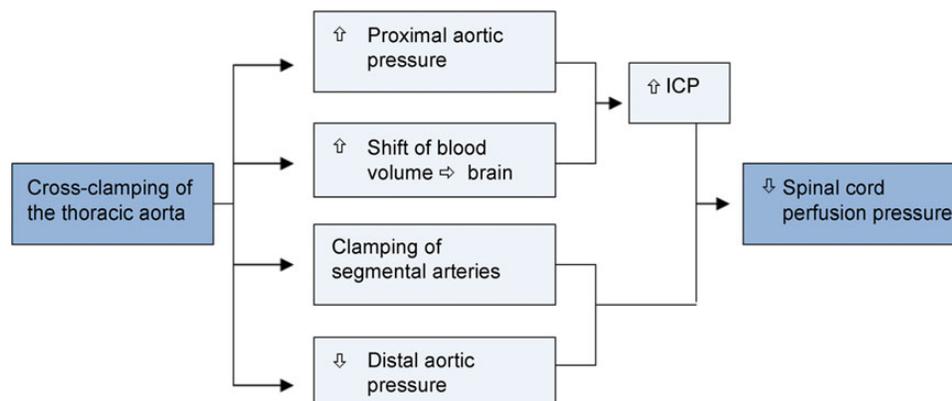

Figure 1: Spinal cord blood flow and perfusion pressure during thoracic aortic occlusion. The changes (arrows) represent the response to aortic cross-clamping *per se*. ↑: increase; ↓: decrease; ICP: intracranial pressure.

what was thought to be the Artery of Adamkiewicz using magnetic resonance angiography [72–75].

Within the spinal canal, there is an axial network of small arteries that connect with each other as well as with major arteries that supply the spinal cord [37]. Blood supply to the spinal cord is even more complex and pathologically modified in patients with aortic diseases. In almost 25% of these patients, most SAs are occluded and spinal cord integrity is maintained by an extensive collateral network in which lumbar arteries and the pelvic circulation are responsible for main blood supply. Reimplantation of SAs increases aortic cross-clamp time and possibly aggravates intraoperative spinal cord hypoperfusion due to blood loss via back bleeding. Probably, a substantial percentage of reimplanted SAs occlude early. Alternative surgical techniques for reimplantation include latero-lateral aortic patch reimplantation or the use of small-calibre (≤ 5 mm) bypass conduits such as vein grafts or vascular prostheses.

The alternative paradigm suggests—in addition to the radicular arteries—that the spinal cord also has a complex collateral circulation. It is hypothesized that there is also an axial network of small

arteries in the spinal canal, perivertebral tissues and paraspinal muscles that receives input from the subclavian, internal thoracic, lumbar and hypogastric arteries (Figs 2B and C and 3). These small arteries are connected with each other and with the ASA and PSA providing blood flow to the spinal cord. This network can increase blood flow from one source when another is impaired. Conversely, a steal effect can occur—spinal cord blood flow can be reduced if an alternative lower resistance pathway becomes patent elsewhere in the circulation. The concept of collateral circulation is most probably the reason why the maintenance of high arterial blood pressure and cardiac index may reduce SCI in TAAA surgery.

Reimplantation of significant patent SAs has been associated with decreased rates of SCI [43]. However, if a particular branch is small or occluded, a great deal of time may be spent without benefit—possibly even causing harm to the spinal cord increasing the risk of intraoperative SCI. Intercostal reimplantation (IRP) may jeopardize spinal cord blood flow by back bleeding. Even after successful revascularization of a dominant SA, symptomatic SCI may be observed. On the contrary, IRP may jeopardize spinal cord

Table 5: Strategies to prevent and treat spinal cord ischaemia

Minimizing spinal cord ischaemic time
Multisegmental, sequential reconstruction of the aorta
Stepwise or staged or sequential clamping of the aneurysm (if anatomy permits to do so)
Increasing tolerance to ischaemia
Deliberate utilization of mild systemic hypothermia
Optional deep hypothermic circulatory arrest and/or selective spinal cord hypothermia by epidural cooling
Pharmacological neuroprotection/ischaemic preconditioning ('staged repair')
Augmenting spinal cord perfusion
Deliberate proximal and distal hypertension
Cerebrospinal fluid (CSF) drainage
Reimplantation of segmental arteries
Preservation of subclavian artery and hypogastric artery flow/left heart bypass/distal aortic perfusion
Early detection of spinal cord ischaemia
IOM (MEP and SSEP)
Fast track concept and serial postoperative neurological examination

IOM: intraoperative neurophysiological monitoring; MEPs: motor evoked potentials; SSEPs: somatosensory evoked potentials.

blood flow by back bleeding. By using ligation or clipping of SAs (preferably prior to opening the aneurysm sac), the blood flow is directed to the spinal cord by collateral vessels and the need for revascularization becomes futile. Therefore, it might be more important to consider the superior and inferior supply of the spinal cord via the subclavian arteries and the internal iliac network (e.g. the hypogastric arteries). At least unilateral internal iliac artery perfusion should be strictly maintained. Careful consideration is also warranted in the treatment of common and internal iliac aneurysms particularly in endovascular repair. A branched stent-graft should be used if possible—otherwise primary embolization, e.g. with Amplatzer plugs seems to cause (at least) less buttock ischaemia. However, patients with poor pelvic circulation are critically dependent on the above-mentioned specific ICAs. In these cases, reimplantation of critical SAs (Th8-L4) may be considered.

STRATEGIES TO SHORTEN THE INTRAOPERATIVE DURATION OF SPINAL CORD ISCHAEMIA

The duration of aortic cross-clamping has a close relationship to the risk of SCI. For this reason, one major objective of surgery is to keep the overall ischaemic time short.

Open TAAA repair starts by clamping the proximal and distal aorta to isolate partially (sequential or staged repair) or totally the diseased segment if the patient is operated on with LHB. Unless distal aortic perfusion via extracorporeal circulation support is initiated, there is no or only minimal blood flow below the cross-clamp. Spinal cord perfusion is sustained only via the vertebral, cervical and subclavian arteries. Thus, spinal cord perfusion pressure (SCPP = radicular artery end pressures minus the greater of venous or CSF pressures) may be compromised [76, 77]. Important arteries arising from the aortic aneurysm sac are no longer perfused. In case of back bleeding, the steal phenomenon will additionally reduce both collateral network pressure and thereby perfusion pressure of the ASA. Therefore, it is important to avoid back bleeding instantly by oversewing (or preferably prior to aneurysm sac opening by clip occlusion); blocking of the corresponding

SAs with small catheters after opening the aneurysm is another option (with caution in patients with connective tissue disease) if an island repair is planned. A novel approach termed 'minimally invasive segmental artery coil embolization' (MISACE) is an elegant alternative recently introduced as an option allowing for endovascular staging to precondition spinal cord blood supply, avoiding 'steal' and type II endoleaks and shortening cross-clamp time. Several methods have been used to provide reperfusion on the one hand and avoid back bleeding of these arteries on the other hand. One approach is to preserve a fragment of the back wall of the aneurysm where large SAs arise and use it during aortic reconstruction with the idea to restore critical perfusion. Another approach is to attach critical SAs via a second prosthesis into the aortic prosthesis. Furthermore, to prevent significant steal via back bleeding, non-critical arteries are occluded with surgical clips from outside or oversewn from inside. A common mistake is to aim for reimplantation of the vigorous 'back bleeders'—but these are the arteries that are sufficiently collateralized—rather than those SAs that do not bleed back. As the time required for reimplantation of all SAs potentially increases the risk of SCI, intraoperative neurophysiological monitoring (IOM) may direct the surgeon during sequential cross-clamping and provide information about which vessels are essential for sufficient spinal cord perfusion. However, the success of this strategy is controversial and the rates of SCI with this strategy have not proved to be superior.

Because of the key role of pelvic circulation mainly provided by the hypogastric arteries, many patients are critically dependent on distal (retrograde) perfusion from LHB. Partial LHB provides a controlled perfusion of the distal aorta by directing blood from the left atrium to distal segments. Flow is controlled by a centrifugal pump or a complete circuit with a membrane oxygenator according to the department policy. During partial LHB with a proximal aortic cross-clamp, the distal aortic cross-clamp can be moved from proximal to distal as repair of the descending aorta progresses to minimize end-organ ischaemia, a technique that has been termed 'sequential repair' by Coselli *et al.* A large amount of retrospective data suggests that the use of LHB in extensive TAAA reduces the risk of ischaemic complications. The absence of an oxygenator in the LHB system necessitates less heparinization, which is associated with considerable reduction in bleeding. However, it effectively improves oxygenation during one-lung ventilation, especially as these patients frequently are smokers with varying extent of chronic obstructive pulmonary disease (COPD) [78]. In addition, LHB allows for selective perfusion of mesenteric branch vessels through separate balloon-blocking catheters. Summarizing, LHB facilitates both afterload reduction as well as cooling and rewarming, avoids vasodilators, increases distal aortic pressure for patients dependent on caudal vessels, reduces an increased CSF pressure and decreases the risk of visceral ischaemia and spinal cord ischaemia by permitting selective organ and segmental artery perfusion. However, LHB does not appear to be the ultimate methodology for all cases: this especially applies to Crawford Type I and II aneurysms, where the rate of SCI is still high.

STRATEGIES TO INCREASE SPINAL CORD TOLERANCE TO TRANSIENT ISCHAEMIA

The highly metabolic grey substance of the spinal cord is more sensitive to ischaemia than the white substance. Under normothermic conditions, the central nervous system poorly tolerates

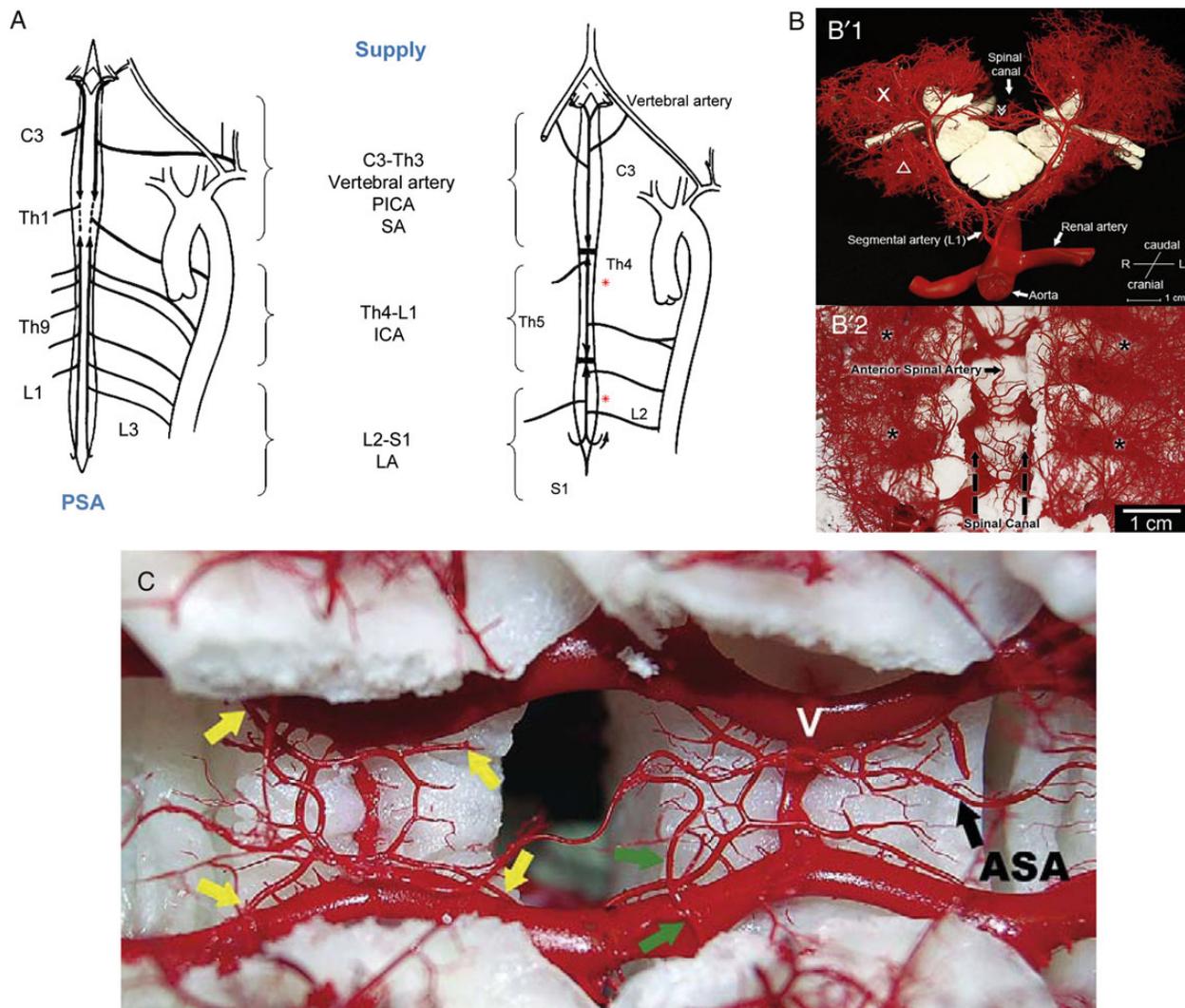

Figure 2: (A) Blood supply to the spinal cord. Schematic drawing of the spinal cord with indications of areas supplied by the posterior and the anterior spinal arteries. Radicular arteries are variable in location. The inflow to spinal arteries is divided into three main supply zones ASA: anterior spinal artery; PSA: posterior spinal artery; PICA: posterior inferior cerebellar artery; SA: segmental arteries; ICA: intercostal arteries; LA: lumbar arteries. (B) Anatomy of the collateral network from experimental casts, sagittal (B'1) and dorsal (B'2) views. Macroscopic appearance of the pair of dorsal segmental vessels at L1. The dorsal process is removed. In B'1, the X designates the paraspinous muscular vasculature providing extensive longitudinal arterioarteriolar connections in B'1 and B'2; the triangle indicates iliopsoas muscle; the double arrow indicates anterior spinal artery [reprinted from Etz *et al.* [37] Copyright (2011) with permission from Elsevier]. (C) Relationship of the ASA and the repetitive epidural arcades in a Yorkshire pig model. V indicates the epidural venous plexus. Anterior to the extensive venous plexus, four arteriolar branches (yellow arrows) contribute to one circular epidural arcade. This pattern is repeated at the level of each vertebral segment. These vascular structures connect segments side to side as well as longitudinally. Green arrows depict the anterior radiculomedullary artery, which connects directly with the anterior spinal artery [reprinted from Etz *et al.* [37] Copyright (2011) with permission from Elsevier].

ischaemia, manifesting neuronal dysfunction and injury within 5 min after the cessation of blood flow. When incomplete ischaemia is produced, SCI generally does not occur with an aortic cross-clamping time of less than 15 min. As the cross-clamp time is prolonged, the risk of SCI gradually increases. It is important to note that the risk of SCI is closely related to the body core temperature during lower body circulatory arrest, initiated by placing the cross-clamp: Kamiya *et al.* [79] found a 6-fold increase in the incidence of SCI in their subgroup analysis of patients undergoing prolonged distal circulatory arrest at only moderate hypothermia. Experimentally, the safe period of distal arrest has been shown to be widely overestimated and irreversible SCI at 28°C occurs earlier than expected [80]. The only intervention in humans that has consistently proved to be effective in protecting the central nervous system from ischaemia during the absence of blood flow is hypothermia [81–83].

Additionally, delayed postoperative rewarming might have a positive effect on ischaemia tolerance of the spinal cord and therefore is part of the postoperative protocol at some institutions. However, there is not yet enough clinical evidence or prospective randomized studies to prove this concept.

The protective effect of hypothermia is thought to be primarily a consequence of the decreased metabolic demands associated with reduced spinal cord oxygen consumption. However, hypothermia may also protect the cell by stabilizing membranes and attenuating the inflammatory and excitotoxic responses to ischaemia during reperfusion. Further protection of the spinal cord tissue has been attempted with regional spinal cord hypothermia (epidural cooling) [70]. However, besides contamination issues, responsive hyperperfusion and consecutive development of oedema are feared by some after cooling is ended.

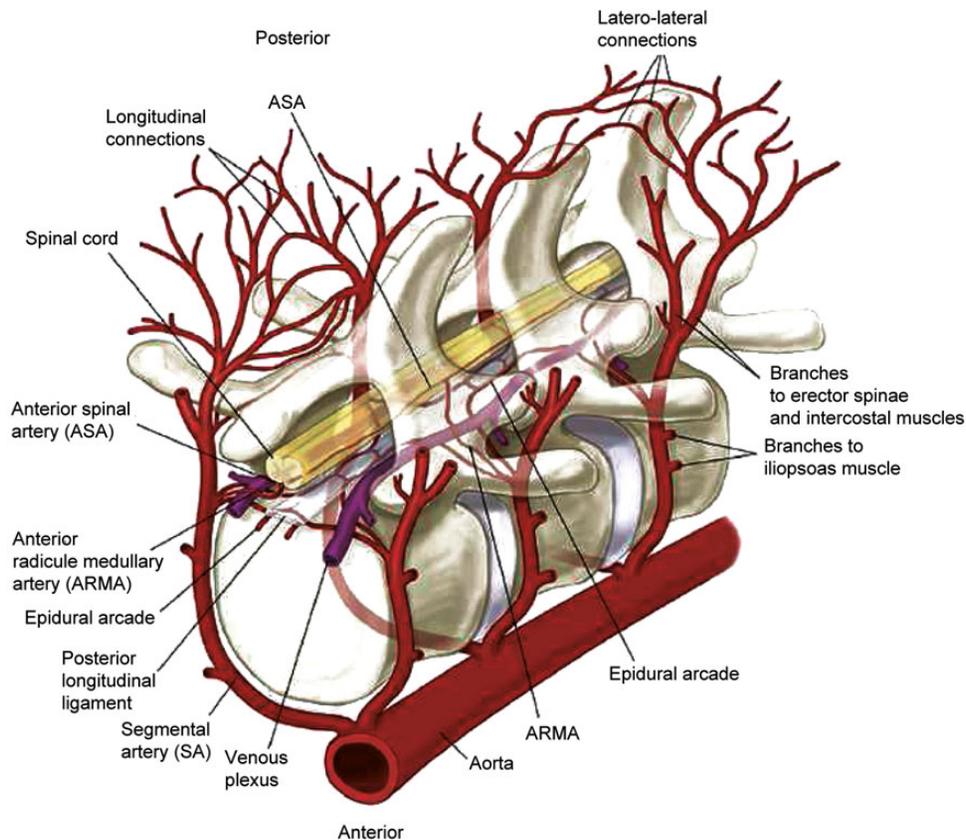

Figure 3: A schematic diagram of the blood supply to the spinal cord demonstrates the relationships, relative sizes and the interconnections among the segmental arteries (SAs), the anterior radiculomedullary arteries (ARMAs), the epidural arcades and the anterior spinal artery (ASA). The longitudinal anastomoses along the dorsal processes of the spine as well as dorsal communications (interstitial connections) between the right and the left branches of segmental arteries are also shown [reprinted from Etz *et al.* [37] Copyright (2011) with permission from Elsevier].

In addition to lowering oxygen consumption, the risk of intraoperative spinal cord ischaemia may be avoided or minimized by improving oxygen delivery via an increase of SCPP. Demand side interventions prolong ischaemic tolerance by decreasing the need of oxygen (barbiturates and hypothermia), while reducing the levels of neurotoxins released during ischaemia and/or their deleterious effects (naloxone and hypothermia). The spinal cord may be directly protected against neuronal injury at the cellular level by reducing hyperaemic and inflammatory responses (hypothermia, steroids and free radical scavengers). Supply side interventions increase spinal cord blood supply and tissue oxygen delivery by maximizing collateral blood flow to the spinal cord, reducing spinal fluid pressure, increasing arterial blood pressure and the cardiac index during and after the repair, preventing steal and guaranteeing sufficient oxygenation during aortic cross-clamping. The observation that similar reductions in SCI can be achieved by combining different therapies basically reflects the complexity of spinal cord blood supply and neuronal injury.

STRATEGIES TO AUGMENT SPINAL CORD PERFUSION

As previously elaborated on, spinal cord perfusion during aortic surgery depends on (i) the ASA flow from radicular vessels arising above the proximal cross-clamp and supplied by proximal aortic pressure, (ii) from vessels arising from the aorta below the distal

cross-clamp, depending on distal aortic perfusion via LHB or extracorporeal circulation with an oxygenator and (iii) from the central venous and CSF pressure. During proximal aortic cross-clamping, the MAP increases considerably and needs pharmacological correction to control left ventricular afterload. The elevated cerebral blood pressure during proximal aortic cross-clamping may result in an overproduction of CSF and an elevation of CSF pressure. Elevated CSF pressure further reduces the SCPP. If CSF pressure exceeds both ASA and PSA pressure, the spinal cord blood flow ceases and oxygen supply is interrupted—the spinal cord is suffering ischaemia. Full or partial recovery from delayed postoperative SCI after open or endovascular repair has been reported and emphasizes the effectiveness of acute interventions to improve spinal cord perfusion, if applied instantly. Postoperative events such as hypotension due, for instance, to haemorrhage or increased CSF pressure may also increase the risk of SCI after open and endovascular repair. Therefore, maintaining adequate spinal cord perfusion by increasing arterial pressure and augmenting cardiac output, together with preventing hypotension, lowering CSF pressure and reducing central venous pressure (CVP), is important for the prevention of spinal cord ischaemia.

CSF production rises during ischaemia, causing an increased CSF pressure soon after cross-clamping. To minimize spinal cord ischaemia, CSF drainage is used to maintain a low CSF pressure while improving net perfusion pressure. The physiological basis for lumbar CSF drainage is given by the SCPP being a direct function of the MAP minus lumbar CSF pressure (or alternatively central venous pressure). Therefore, an increased CSF pressure decreases the

SCPP. Draining CSF has the potential to increase the SCPP by decreasing the CSF pressure. Experiences during open surgical DTA/TAAA repair have shown that this intervention has a positive effect on neurological outcome. In general, introduction of a CSF catheter is performed preoperatively, but can also be performed postoperatively when neurological symptoms develop. It is highly advisable to insert a CSF drain in all patients undergoing TAA/A surgery or thoracoabdominal EVAR and measure CSF pressure for at least 48 h postoperatively. If CSF pressure was allowed to rise postoperatively in combination with a period of blood pressure instability, late onset SCI due to spinal cord oedema may occur. CSF should be drained into a sealed reservoir to achieve a CSF pressure of 10 mmHg; some institutions alternatively aim for the preoperative 'opening pressure' immediately after CSF catheter placement as an individual baseline pressure of the patient. CSF drainage appears to be a safe method even in patients subjected to full anticoagulation for extracorporeal circulation. Complications associated with this technique occur in up to 1% of patients and include intracranial hypotension, subdural haematoma, intracranial haemorrhage, remote cerebellar haemorrhage, spinal headache, persistent CSF leak, intraspinal haematoma, catheter fracture, meningitis and direct SCI. Some institutions insert the CSF catheter on the evening prior to surgery to avoid or anticipate bleeding complications. The most serious complications appear to be associated with intracranial hypotension from rapid or too much CSF drainage. Precautions, such as continuous measurement of CSF pressure, controlled intermittent CSF drainage and assessment of coagulation function, decrease the risks associated with CSF drainage.

Augmentation of the MAP (in combination with CSF drainage if not already present) is another technique for the treatment of spinal cord ischaemia. In general, vasopressor agents such as nor-epinephrine are administered to maintain an MAP of 80–100 mmHg to ensure an SCPP of at least 70 mmHg. A more recent clinical study suggested that failure to maintain a patient's individual preoperative arterial baseline pressure during the early postoperative period after TAA/A repair is strongly associated with delayed postoperative SCI [29]. The MAP can be further increased in 5 mmHg steps in case of persisting SCI. When arterial pressure increases, it is also important to assure a satisfying cardiac output and to guarantee an optimal oxygen delivery (control of haemoglobin). Inconsistent arterial pressure control may also partly explain the controversy surrounding the effectiveness of CSF drainage as an exclusive means to decrease CSF pressure. Hypotension from bleeding or other causes is often associated with the onset of SCI after TAAA repair. Nevertheless, clinical observations suggest that SCI may as well contribute to hypotension due to generalized vasoplegia. In some patients, spinal cord ischaemia-associated hypotension is caused by neurogenic shock with autonomic dysfunction. In this situation, hypotension may not be the cause but represent an early sign of SCI and the beginning of a vicious cycle. An immediate treatment of hypotension associated with spinal cord ischaemia is necessary to prevent permanent SCI. Finally, arterial pressure should be monitored carefully when antihypertensive therapy is resumed after successful open or endovascular TAA/A repair to avoid unintentional hypotension. Nitroprusside derivatives should be strictly avoided due to possible arteriovenous shunting. The benefits of postoperative arterial pressure increase must be weighed against the risk of bleeding and the risks associated with temporary arterial pressure elevation. Anaesthetic staff needs to be well trained in the management of TAAA surgery and the postoperative patient to prevent large variations

in blood pressure during and early after the procedure. Equally, an intensive care unit that is familiar with all aspects of postoperative care after TAA/A repair is very important to provide maximal haemodynamic stability. Many patients with late onset SCI have a documented period of instability prior to symptoms.

Spinal cord perfusion can be surgically augmented by reattachment of SAs into the vascular graft if the surgeon respects the anatomical paradigm that direct segmental blood flow is the most important intervention to reduce the risk of SCI. Large SAs with little or no back bleeding may be particularly important for spinal cord perfusion. Alternatively, occlusion or oversewing of strong back bleeding SAs has been advocated to improve spinal cord perfusion by preventing an arterial steal effect and shortening intraoperative ischaemic time [3]. As most reports combine IRP with other strategies, it is hard to determine how much reattachment of SAs contributes on its own to improved results, even though it is frequently presented as the factor primarily responsible for reducing SCI.

On the other side, a significant reduction in the risk of SCI without IRP was obtained by increasing ischaemic tolerance and maximizing collateral circulation to the spinal cord. Significantly, this technique maintains high proximal arterial blood pressure during aortic occlusion. These findings show that spinal cord infarction can almost always be prevented without any IRP if ischaemic protection and collateral circulation to the spinal cord are sufficient [3]. Although this approach considerably reduced immediate SCI, delayed SCI still occurred in a few patients days to weeks after surgery [29]. The occurrence of delayed SCI shows the limitations of perioperative ischaemic protection and of the maintenance of collateral circulation strategies to prevent infarction [29]. Recent advances in magnetic resonance angiography have permitted a more precise imaging of the ASA and the expected most important SAs in patients with TAAA. It provides a method to anatomically identify SAs for potential reimplantation. Non-selective IRP may also be protective by additionally increasing perfusion pressure in the collateral circulation and feeding the greater radicular artery. This suggests that any SA can supply blood to the spinal cord and may evolve into collateral circulation to the ASA. In patients with reduced collateral circulation, reimplanting any SA in the critical zone of T8 to L1 may permanently increase perfusion pressure in the collateral network. This may be the important factor to avoid spinal cord infarction, regardless of whether specific identified intercostals are reimplanted.

Techniques that rely on extensive IRP based on changes in evoked potentials (EPs) may be successful not because SAs identified by ischaemic changes were reimplanted, but because reimplanting so many SAs increased the perfusion pressure in the collateral circulation. By reimplanting SAs as an aortic button using a side clamp after the distal anastomosis is completed, it is possible to achieve high SA patency without significantly increasing aortic occlusion times. These findings suggest that factors related to spinal cord ischaemia as well as collateral circulation account for most of the SCI risk in TAAA surgery and that IRP, although not necessary to prevent SCI in most patients, is critically important in a few. Since we do not yet know how to identify the very patients who will sustain SCI without IRP, it is important to reimplant SAs only without substantially increasing intraoperative spinal cord ischaemic time and surgical morbidity, even in those who would not sustain SCI without IRP in order to maximize the benefit for the ones at risk.

In TEVAR, it is not possible to preserve blood flow in SAs. If the left subclavian artery requires coverage by the stent-graft to

enable complete exclusion of the aneurysm or to allow for a better proximal landing zone, subclavian arterial flow should be preserved by prior transposition of the subclavian artery onto the left common carotid artery. Another approach to preserve left subclavian artery flow in TEVAR is to perform a left carotid to subclavian bypass graft with ligation or coil embolization of the proximal left subclavian artery stump. Maintaining blood flow in the left subclavian artery is important for spinal cord perfusion as its branches supply the ASA. Meanwhile, there is substantial evidence available supporting routine preservation of the left subclavian artery [84, 85].

STRATEGIES TO DETECT SPINAL CORD ISCHAEMIA

Early detection of spinal cord ischaemia is important as it permits early intervention before ischaemia evolves to infarction. SSEPs and MEPs are established methods of spinal cord monitoring during TAAA surgery and TEVAR. The clinical objectives for SSEP/MEP monitoring are to ensure adequate spinal cord perfusion throughout the procedure, to identify critical vessels for reimplantation and to establish an MAP adequate for spinal cord perfusion. Decreased EP amplitudes have proved to correlate with spinal cord ischaemia, but the sensitivity and specificity of these techniques for detection of spinal cord ischaemia remain to be determined. Intraoperative changes or loss of EP signals are not always caused by spinal cord ischaemia. A functioning peripheral nerve is required to generate both SSEP and MEP signals. Therefore, peripheral nerve ischaemia from any cause will affect the associated SSEP or MEP amplitudes. Vascular malperfusion of a lower extremity can cause a loss of peripheral EP in the absence of spinal cord ischaemia if blood flow to the limb is significantly impaired. Lower extremity malperfusion may be caused by aortic dissection itself, atheroembolism or most commonly by arterial cannulation of the femoral artery for extracorporeal circulation. Similar to malperfusion, aortic cross-clamping without distal aortic perfusion results over time in fading EP signals from the lower extremities. Acute intraoperative stroke may also produce EP changes. They can be distinguished from changes caused by spinal cord ischaemia by comparing signals recorded at different sites along the neural conduction pathway. Stroke is associated with selective loss of cortical signals and typically affects the EP from both upper and lower extremities.

SSEP recordings measured via the sensory cortex can be affected by ischaemia of the peripheral nerves, the spinal cord, the brainstem, the sensory cortex and additionally by technical and anaesthesiological factors (Fig. 4). An advantage of SSEP monitoring is that it is relatively safe to perform and easy to interpret by comparing the amplitude and latency of SSEPs recorded from the upper and lower extremities. The fidelity of SSEPs is improved with neuromuscular blockade under general anaesthesia. Although high concentrations of inhaled anaesthetics, thiopental or propofol can attenuate cortical SSEP signals, a balanced general and inhaled anaesthetic provides consistent conditions for intraoperative SSEP monitoring. Anatomically, the SSEP travels cephalad via the peripheral nerve and enters the dorsal roots of the spinal cord corresponding to the stimulated nerve. It traverses the dorsal horn and ascends the spinal cord via the dorsal spinal cord that mediates proprioception and vibration. A potential limitation of SSEP monitoring is that spinal cord ischaemia confined to the anterior

spinal cord may cause a selective motor deficit with intact sensation. In this situation, SSEP monitoring may fail to detect spinal cord ischaemia. This anatomical picture is likely an oversimplification, because SSEPs from the lower extremity are thought to include a contribution from the spinocerebellar pathways that are located deeper in the spinal cord. Since the latter contribution is vascularized by the ASA, it is possible that the SSEP may respond to selective anterior ischaemia by the effect on this component of the pathway. Alternatively, anterior ischaemia may steal blood from the posterior perfusion, leading to SSEP changes. As SSEPs are primarily a white substance pathway in the spinal cord and largely devoid of synaptic connections, they may react less sensitively than MEP pathways that include synapses. However, SSEPs recorded in the spinal cord are known to be sensitive to hypotension and have been used to gauge deliberate hypotension during TAAA surgery. The sensitivity of SSEPs to distal perfusion has resulted in substantial false-positive changes. As aortic cross-clamping compromises perfusion of the anterior spinal cord and results primarily in motor deficits, it is not surprising that SSEP monitoring during TAAA surgery with distal aortic perfusion has not reduced the incidence of neurological deficits.

Monitoring of motor pathways, particularly in case the function of alpha motor neurons is included, is a sensitive measure of anterior spinal cord function. To ensure that only motor pathways are stimulated, electrical or magnetic stimulation of the cerebral cortex is used to produce descending volleys of activity in the corticospinal tracts. Following the pathway of motor function, MEPs elicited through transcortical electrical stimulation appear to be a more specific monitor (Fig. 4). Transmission may be evaluated by recording from the distal spinal cord using epidural recordings (evoked spinal cord volley, epi-MEP), from a peripheral nerve (neurogram) or from muscles (compound muscle action potentials.). Unfortunately, epi-MEPs are less sensitive to the degree of spinal cord ischaemia because they do not involve the anterior horn cell and their axons are less sensitive to ischaemia than grey matter.

MEP monitoring has been used to identify SAs critical for reattachment following the acute loss of lower extremity MEP signals during TAAA repair. MEP recording during surgery may guide the physician in determining the optimum postoperative blood pressure. In patients with a significant risk of spinal cord ischaemia, sequential cross-clamping of the aorta may identify the critical segments of the aorta that provide important blood supply to the spinal cord. MEPs may therefore be used to guide the need and level of intercostal and lumbar SA reattachment. Although this method of monitoring spinal cord function may be useful in studying the effectiveness of adjuncts to lower the risk of SCI, it sometimes provides false-positive results; particularly since the neurological function of the spinal cord may be affected by anaesthetic agents that potentially depress the synaptic function of the cerebral cortex and spinal grey substance. In particular, the amplitude of the MEP is sensitive to neuromuscular blocking agents and many general anaesthetic agents. General anaesthetic regimens utilizing intravenous infusions of remifentanyl, ketamine, propofol or etomidate without neuromuscular blockade or carefully controlled incomplete neuromuscular blockade are often required to maintain satisfactory MEP signals during operation.

Recently, near-infrared spectroscopy has been successfully introduced into a clinical pilot study to non-invasively detect spinal cord ischaemia during open thoracic/thoracoabdominal repair. Sensitivity and response time are promising, but further

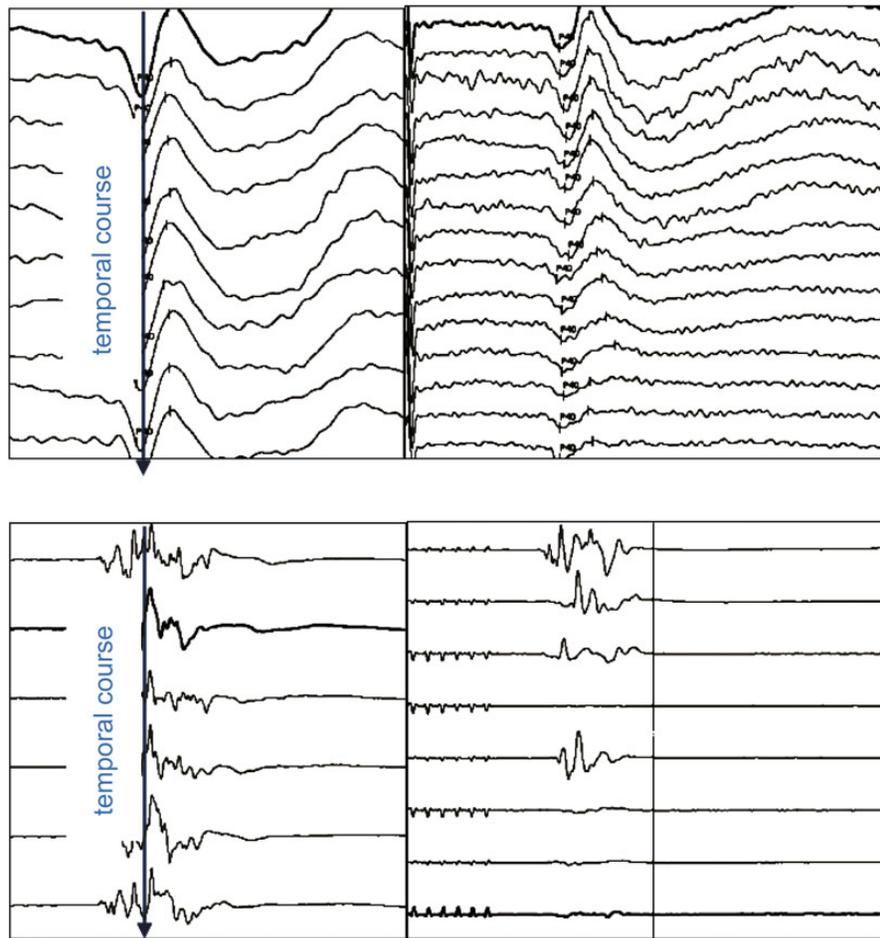

Figure 4: Left upper panel: physiological somatosensory evoked potentials (SSEPs). Right upper panel: pathophysiological SSEPs. Left lower panel: physiological motor evoked potentials (MEPs). Right lower panel: pathophysiological MEPs.

research has to validate this method experimentally and clinically to define its role in relation to IOM to detect spinal cord ischaemia [86].

Finally, another eventual limitation used as an argument by some is that the method of IOM is complex and renders the procedure even more cumbersome due to the equipment required in the operation theatre and the contribution of a neurophysiologist during the entire procedure [87]. Not all institutions are able to provide such an environment.

TEVAR—SPECIAL CONSIDERATIONS

TEVAR has made us rethink the pathophysiology of spinal cord ischaemia. Coverage of the thoracic aorta without revascularization of SAs feeding the spinal cord was expected to produce higher rates of spinal cord ischaemia than actually observed. TEVAR may be performed with CSF drainage. Other adjuncts believed to be necessary in avoiding spinal ischaemia such as revascularization of important intercostal branches cannot be employed and, still, the rates of SCI are low thereby supporting the collateral network concept (and the strategy of SA sacrifice in open TAA/A repair). TEVAR has less influence on the patient's perfusion physiology, ensures cardiovascular stability and offers shorter or no organ ischaemic periods as aortic cross-clamping is not necessary during TEVAR, thereby avoiding distal hypotension (except for the duration

of large-bore sheaths placed in the iliac arteries during the procedure) and negative effects on spinal cord perfusion associated with open TAAA surgery. Distal aortic perfusion remains uninterrupted, guaranteeing a continuous blood flow to the spinal cord and excluding a steal effect via SAs after opening the aneurysm. Delayed paraplegia may occur due to (micro) embolism caused by atherosclerotic debris or blood clots flushed into the spinal cord vasculature after being mobilized from the aneurysm sac during partial and/or temporary perfusion which may occur in type II endoleaks.

Reperfusion injury after open surgical aortic replacement can occur when cytotoxic metabolites formed during cross-clamping reach the reimplanted SAs. Considering avoidance of SCI after TEVAR, it must be remembered that the extent of repair is of importance to determine the risk of SCI. The reduced risk of SCI in TEVAR compared with open TAAA surgery is multifactorial. If a series contain patients with a shorter length of covered aorta, they will inevitably show lower rates of spinal cord ischaemia. Likewise, when a dissected aorta is stented, retrograde perfusion of the false lumen via communications in the membrane maintains SA blood supply. This is clearly not a phenomenon that occurs after surgical repair and complete exclusion of the lesion.

However, the issue of SCI still remains with TEVAR because of (i) the inability to revascularize covered SAs, (ii) a period of hypotension for TEVAR deployment, (iii) the persistence of the risk of embolization from aortic atheromatous lesions and (iv) the possibility

of compromise of distal perfusion due to large-bore sheaths used for stent-graft introduction during the procedure. Consequently, SCI remains the most devastating complication also after TEVAR. Independent proven risk factors for the development of delayed-onset SCI are (i) perioperative MAP of less than 70 mmHg, (ii) CSF drainage complications, (iii) previous abdominal aortic aneurysm repair (if the hypogastric arteries have been compromised), (iv) significant preoperative renal insufficiency, (v) left subclavian artery coverage without revascularization and (vi) the use of three or more stent-grafts (reflecting the lengths of the covered segments as well as the lengths of the procedural time). However, others have shown that the impact of simultaneous closure of two independent arterial spinal-cord supplying vascular territories (in particular in combination with intraoperative hypotension) is the most important risk factor for symptomatic SCI irrespective of the covered length or previous aortic repair, underscoring the importance of the collateral network concept [88]. A thorough consideration of the risk profile in patients requiring TEVAR remains essential. Careful haemodynamic monitoring is vital and prophylactic measures for spinal cord protection should be considered in patients whose thoracic aortas require extensive coverage and those with other independent risk factors.

When TEVAR is performed in patients with chronic atherosclerotic aneurysm in contrast to the ones with acute aortic dissection, collaterals may have developed with time and are able to compensate for acute SA occlusion. Many studies have underlined the importance of these individual collateral arterial networks supplying the spinal cord in patients undergoing TEVAR. Neurophysiological monitoring is viewed as an effective method to detect spinal cord ischaemia during these procedures [89]. In patients with deteriorating SSEPs or MEPs, a decrease in the SSCP and/or the CVP as well as an increase in the MAP is obligatory to ensure sufficient collateral spinal cord perfusion.

Recently, an approach to enhance collateralization has been reported as minimally invasive selective segmental artery coil embolization before TEVAR or open repair (MISACE) [90]. The method seems to be effective but extensive clinical work has to be done before a recommendation can be made.

SUMMARY

In essence, the surgical community is divided by their respective hypotheses as to the cause of SCI after TAA/A repair. Those who are convinced that SCI is the consequence of chronic hypoperfusion after sacrifice of SAs critical to spinal cord blood supply do reimplant SAs, trading prolonged intraoperative spinal cord ischaemia for the achievement of arguably superior postoperative perfusion [10, 69, 91–96]. Others are convinced that the blood supply to the spinal cord depends on a highly variable collateral system capable of perpetuating sufficient spinal cord perfusion even after radical sacrifice of (almost all) SAs under stable haemodynamic conditions; this encourages them to omit reimplantation, shortening intraoperative spinal cord ischaemia by cutting down aortic cross-clamp time [3, 97].

Reimplantation remains the most widespread strategy for preserving spinal cord function. In 2000, Jacobs *et al.* [98] reported a significant reduction in neurological complications—to 2.3%—with the monitoring of MEPs in a series of 170 patients with TAAA, using a reimplantation approach with LHB and CSF drainage. van Dongen *et al.* [91] reported a 4.2% rate of postoperative paraplegia in a series of 118 patients, using hypothermia, LHB and a reimplantation strategy guided by MEP and SSEP monitoring. In 2002,

Dong *et al.* reported a 5.4% SCI rate in a series of 56 TAA/A operations utilizing MEP and SSEP monitoring with a reimplantation approach. The majority of studies that sought to prevent ischaemia by reimplanting SAs with particular focus on the area between T7 and L2 anticipated that SCI is the consequence of hypoperfusion after sacrifice [10, 69]. Several studies have attempted to demonstrate the arguable superiority of this approach. In contrast, in 1994 and 1996, SCI rates as low as 3% in DTA/TAAA repair without SA reimplantation were described both in a series of 110 by Acher *et al.* [97], and in 95 consecutive patients by Griep *et al.* [99].

In 2004, Ohtsubo *et al.* proposed the selective perfusion of the Artery of Adamkiewicz to prevent intraoperative spinal cord ischaemia [100]. Furukawa *et al.* in their most recent contribution proposed a sophisticated, integrated intraoperative approach: selective intraoperative perfusion of the identified artery to prevent ischaemia during aortic cross-clamping, temporary clamping of SAs during aortic cross-clamping to prevent steal once the aneurysm sac is opened (along with neuroprotective adjuncts like CSF drainage and high MAP) and reconstruction of those SAs deemed relevant for the supply of the Artery of Adamkiewicz to restore native spinal cord perfusion [100]. Although only a very small series, 44% of the reconstructed SAs were occluded in the postoperative follow-up, and the only case of SCI occurred in the group with SA reconstruction [101]. Acher, a former proponent of SA sacrifice who had switched to a very sophisticated reimplantation strategy in 2005 using preoperative magnetic resonance angiographic localization to identify the Artery of Adamkiewicz, has stated recently (in December 2010) that 'it remains unclear whether intercostal reimplantation reduces paraplegia risk, as we had initially proposed' [43, 97].

SCI remains a multifactorial problem with several aetiologies, contributing factors and underlying aortic pathologies and may vary considerably among different patient cohorts. No single spinal cord protecting method is currently able to provide absolute safety. Included is SCI as a consequence of the underlying pathology, ischaemic injuries from loss of distal aortic perfusion, ischaemic injuries from loss of critical intercostal and lumbar SAs during the procedure, and other perioperative factors such as hypotension resulting in delayed SCI. Advanced contemporary surgical and anaesthetic methods include reduction of aortic cross-clamp times, retrograde perfusion via partial LHB, hypothermia, reattachment of SAs, CSF drainage, MAP augmentation and IOM, and have improved the safety of thoracic and TAAA repair and TEVAR.

The objective is to rapidly identify the ischaemic condition and restore spinal cord perfusion with an attempt to minimize the duration of spinal cord ischaemia. However, even the combination of these various techniques does not entirely abolish the problem. The practice of coverage of the thoracic aorta by TEVAR and the exclusion of potentially relevant SAs with relatively low rates of SCI suggest that an exclusively anatomical basis concerning spinal cord ischaemia is not a realistic scenario, and that the actual individual functionality of the patient's collateral network, anaesthetic stability and duration of ischaemia seem to play a major role. Despite all these advances and an improved understanding of spinal cord perfusion, spinal cord ischaemia and infarction causing postoperative SCI remains an important and debilitating complication of all thoracic and thoracoabdominal aortic procedures, be it open or endovascular. Associated morbidity and mortality justify the routine clinical application of techniques to prevent and treat SCI. It would be more than welcome to gain evidence by randomized controlled trials to eventually develop widely acceptable algorithms to prevent this

most devastating individual tragedy and significant healthcare issue.

Clinical experience supports the efficacy of MAP augmentation and CSF drainage for the treatment of delayed-onset SCI caused by spinal cord ischaemia when applied immediately after appearance of neurological symptoms in patients undergoing open TAAA repair or TEVAR. With regard to intraoperative monitoring: is EP monitoring mandatory in thoracic and TAAA surgery? The answer is probably 'no' because SCI is multifactorial. EP answers to a variety of physiological factors that alter neuronal function and viability. To rely only on EP will not solve the problem. MEPs recorded from the muscles seem to offer the quickest response to spinal cord ischaemia and the best prognostic information. Therefore, clinical experience has chosen them to be the best adjunct to decision-making to improve spinal cord perfusion and to determine the effectiveness of these manoeuvres.

We support the recommendations for formulating and issuing Guidelines and Expert Consensus Documents, which can be found on the European Society of Cardiology website (<http://www.escardio.org/> and search for recommendations for guidelines production).

Based on the current literature, we aimed at formulating the following recommendations to prevent, diagnose and treat SCI.

Recommendations for prevention

- (i) CSF drainage should be considered in patients undergoing TEVAR at high risk for SCI. IIaC (this panel of experts)
- (ii) CSF drainage is recommended in patients undergoing open thoracic or thoracoabdominal repair. IB [5]
- (iii) Primary subclavian artery revascularization should be considered in patients undergoing TEVAR. IIaC [84, 85]
- (iv) CSF drainage should be continued for at least 48 h after TEVAR or open thoracic/thoracoabdominal repair. IIaC (this panel of experts)
- (v) In case of feasibility, staging of segmental artery occlusion may be considered (secondary distal extension after frozen elephant trunk repair, MISACE). IIbC (this panel of experts)

Recommendations for diagnosis

- (i) MEP/SSEP may be considered as an intraoperative tool for detecting spinal cord ischaemia in patients undergoing open thoracic or thoracoabdominal repair. IIbC [90, 98]
- (ii) MEP/SSEP may be considered as an intraoperative diagnostic tool for detecting spinal cord ischaemia in patients undergoing TEVAR at high risk for SCI. IIbC [89]

Recommendations for treatment

- (i) In patients sustaining SCI after TEVAR or open thoracic/thoracoabdominal repair, blood pressure elevation—ideally above the individual preoperative mean arterial blood pressure—to at least 80 mmHg should be aimed for. IIaC (this panel of experts)
- (ii) CSF drainage (if not already present), aiming for adequate haemoglobin levels (>10 mg/dl) as well as aiming for haemodynamic stability (correction of postoperative atrial fibrillation), should be considered in patients with SCI. IIaC (this panel of experts)
- (iii) Administration of glucocorticoids to reduce spinal cord oedema may be considered as an adjunctive therapy in patients with SCI. IIbC (this panel of experts)

Summarizing, our knowledge on the aetiology of SCI has improved and differences between open surgery and TEVAR have been

realized and formulated. Future research will further provide us with knowledge on the aetiology, prevention, detection and treatment of SCI.

Conflict of interest: none declared.

REFERENCES

- [1] Conrad MF, Crawford RS, Davison JK, Cambria RP. Thoracoabdominal aneurysm repair: a 20-year perspective. *Ann Thorac Surg* 2007;83:S856–61; discussion S90–2.
- [2] Jacobs MJ, Mess W, Mochtar B, Nijenhuis RJ, Status van Eps RG, Schurink GW. The value of motor evoked potentials in reducing paraplegia during thoracoabdominal aneurysm repair. *J Vasc Surg* 2006;43:239–46.
- [3] Etz CD, Halstead JC, Spielvogel D, Shahani R, Lazala R, Homann TM *et al.* Thoracic and thoracoabdominal aneurysm repair: is reimplantation of spinal cord arteries a waste of time? *Ann Thorac Surg* 2006;82:1670–7.
- [4] Safi HJ, Miller CC III, Huynh TT, Estrera AL, Porat EE, Winnerkvist AN *et al.* Distal aortic perfusion and cerebrospinal fluid drainage for thoracoabdominal and descending thoracic aortic repair: ten years of organ protection. *Ann Surg* 2003;238:372–80; discussion 80–1.
- [5] Coselli JS, Lemaire SA, Koksoy C, Schmittling ZC, Curling PE. Cerebrospinal fluid drainage reduces paraplegia after thoracoabdominal aortic aneurysm repair: results of a randomized clinical trial. *J Vasc Surg* 2002;35:631–9.
- [6] Estrera AL, Rubenstein FS, Miller CC III, Huynh TT, Letsou GV, Safi HJ. Descending thoracic aortic aneurysm: surgical approach and treatment using the adjuncts cerebrospinal fluid drainage and distal aortic perfusion. *Ann Thorac Surg* 2001;72:481–6.
- [7] Coselli JS, LeMaire SA, Schmittling ZC, Koksoy C. Cerebrospinal fluid drainage in thoracoabdominal aortic surgery. *Semin Vasc Surg* 2000;13:308–14.
- [8] de Haan P, Kalkman CJ, Jacobs MJ. Spinal cord monitoring with myogenic motor evoked potentials: early detection of spinal cord ischemia as an integral part of spinal cord protective strategies during thoracoabdominal aneurysm surgery. *Semin Thorac Cardiovasc Surg* 1998;10:19–24.
- [9] Schepens MA, Boezeman EH, Hamerlijnc RP, ter Beek H, Vermeulen FE. Somatosensory evoked potentials during exclusion and reperfusion of critical aortic segments in thoracoabdominal aortic aneurysm surgery. *J Card Surg* 1994;9:692–702.
- [10] Cambria RP, Clouse WD, Davison JK, Dunn PF, Corey M, Dorer D. Thoracoabdominal aneurysm repair: results with 337 operations performed over a 15-year interval. *Ann Surg* 2002;236:471–9; discussion 9.
- [11] Coselli JS, Bozinovski J, LeMaire SA. Open surgical repair of 2286 thoracoabdominal aortic aneurysms. *Ann Thorac Surg* 2007;83:S862–4; discussion S90–2.
- [12] Svensson LG. Paralysis after aortic surgery: in search of lost cord function. *Surgeon* 2005;3:396–405.
- [13] Schepens M, Dossche K, Morshuis W, Heijmen R, van Dongen E, Ter Beek H *et al.* Introduction of adjuncts and their influence on changing results in 402 consecutive thoracoabdominal aortic aneurysm repairs. *Eur J Cardiothorac Surg* 2004;25:701–7.
- [14] Shiiya N, Kunihara T, Matsuzaki K, Yasuda K. Evolving strategy and results of spinal cord protection in type I and II thoracoabdominal aortic aneurysm repair. *Ann Thorac Cardiovasc Surg* 2005;11:178–85.
- [15] Coselli JS. The use of left heart bypass in the repair of thoracoabdominal aortic aneurysms: current techniques and results. *Semin Thorac Cardiovasc Surg* 2003;15:326–32.
- [16] Bicknell CD, Riga CV, Wolfe JH. Prevention of paraplegia during thoracoabdominal aortic aneurysm repair. *Eur J Vasc Endovasc Surg* 2009;37:654–60.
- [17] Huynh TT, Miller CC III, Estrera AL, Sheinbaum R, Allen SJ, Safi HJ. Determinants of hospital length of stay after thoracoabdominal aortic aneurysm repair. *J Vasc Surg* 2002;35:648–53.
- [18] Conrad MF, Ye JY, Chung TK, Davison JK, Cambria RP. Spinal cord complications after thoracic aortic surgery: long-term survival and functional status varies with deficit severity. *J Vasc Surg* 2008;48:47–53.
- [19] Svensson LG, Hess KR, D'Agostino RS, Entrup MH, Hreib K, Kimmel WA *et al.* Reduction of neurologic injury after high-risk thoracoabdominal aortic operation. *Ann Thorac Surg* 1998;66:132–8.
- [20] Biglioli P, Spirito R, Porqueddu M, Agrifoglio M, Pompilio G, Parolari A *et al.* Quick, simple clamping technique in descending thoracic aortic aneurysm repair. *Ann Thorac Surg* 1999;67:1038–43; discussion 43–4.

- [21] Safi HJ, Campbell MP, Ferreira ML, Azizzadeh A, Miller CC. Spinal cord protection in descending thoracic and thoracoabdominal aortic aneurysm repair. *Semin Thorac Cardiovasc Surg* 1998;10:41–4.
- [22] Fehrenbacher JW, Siderys H, Terry C, Kuhn J, Corvera JS. Early and late results of descending thoracic and thoracoabdominal aortic aneurysm open repair with deep hypothermia and circulatory arrest. *J Thorac Cardiovasc Surg* 2010;140:S154–60; discussion S85–S90.
- [23] Etz CD, Zoli S, Kari FA, Mueller CS, Bodian CA, Di Luozzo G *et al.* Redo lateral thoracotomy for reoperative descending and thoracoabdominal aortic repair: a consecutive series of 60 patients. *Ann Thorac Surg* 2009;88:758–66; discussion 67.
- [24] Coselli JS, Bozinovski J, Cheung C. Hypothermic circulatory arrest: safety and efficacy in the operative treatment of descending and thoracoabdominal aortic aneurysms. *Ann Thorac Surg* 2008;85:956–63; discussion 64.
- [25] Kouchoukos NT, Masetti P, Rokkas CK, Murphy SF. Hypothermic cardiopulmonary bypass and circulatory arrest for operations on the descending thoracic and thoracoabdominal aorta. *Ann Thorac Surg* 2002;74:S1885–7; discussion S92–8.
- [26] Kouchoukos NT, Masetti P, Rokkas CK, Murphy SF, Blackstone EH. Safety and efficacy of hypothermic cardiopulmonary bypass and circulatory arrest for operations on the descending thoracic and thoracoabdominal aorta. *Ann Thorac Surg* 2001;72:699–707; discussion 8.
- [27] Okita Y, Takamoto S, Ando M, Morota T, Yamaki F, Matsukawa R *et al.* Repair for aneurysms of the entire descending thoracic aorta or thoracoabdominal aorta using a deep hypothermia. *Eur J Cardiothorac Surg* 1997;12:120–6.
- [28] Kawanishi Y, Okada K, Matsumori M, Tanaka H, Yamashita T, Nakagiri K *et al.* Influence of perioperative hemodynamics on spinal cord ischemia in thoracoabdominal aortic repair. *Ann Thorac Surg* 2007;84:488–92.
- [29] Etz CD, Luehr M, Kari FA, Bodian CA, Smego D, Plestis KA *et al.* Paraplegia after extensive thoracic and thoracoabdominal aortic aneurysm repair: does critical spinal cord ischemia occur postoperatively? *J Thorac Cardiovasc Surg* 2008;135:324–30.
- [30] Sundt TM, Flemming MD, Oderich GS, Torres NE, Li Z, Lenocho J *et al.* Spinal cord protection during open repair of thoracic and thoracoabdominal aortic aneurysms using profound hypothermia and circulatory arrest. *J Am Coll Surg* 2011;212:678–83; discussion 84–5.
- [31] Maniar HS, Sundt TM III, Prasad SM, Chu CM, Camillo CJ, Moon MR *et al.* Delayed paraplegia after thoracic and thoracoabdominal aneurysm repair: a continuing risk. *Ann Thorac Surg* 2003;75:113–9; discussions 9–20.
- [32] Greenberg RK, Lu Q, Roselli EE, Svensson LG, Moon MC, Hernandez AV *et al.* Contemporary analysis of descending thoracic and thoracoabdominal aneurysm repair: a comparison of endovascular and open techniques. *Circulation* 2008;118:808–17.
- [33] Wong DR, Coselli JS, Amerman K, Bozinovski J, Carter SA, Vaughn WK *et al.* Delayed spinal cord deficits after thoracoabdominal aortic aneurysm repair. *Ann Thorac Surg* 2007;83:1345–55; discussion 55.
- [34] Chiesa R, Melissano G, Marrocco-Trischitta MM, Civilini E, Setacci F. Spinal cord ischemia after elective stent-graft repair of the thoracic aorta. *J Vasc Surg* 2005;42:11–7.
- [35] Cambria RP, Giglia JS. Prevention of spinal cord ischaemic complications after thoracoabdominal aortic surgery. *Eur J Vasc Endovasc Surg* 1998;15:96–109.
- [36] Kahn RA, Moskowitz DM, Marin M, Hollier L. Anesthetic considerations for endovascular aortic repair. *Mt Sinai J Med* 2002;69:57–67.
- [37] Etz CD, Kari FA, Mueller CS, Silovitz D, Brenner RM, Lin HM *et al.* The collateral network concept: a reassessment of the anatomy of spinal cord perfusion. *J Thorac Cardiovasc Surg* 2011;141:1020–8.
- [38] Etz CD, Kari FA, Mueller CS, Brenner RM, Lin HM, Griep RB. The collateral network concept: remodeling of the arterial collateral network after experimental segmental artery sacrifice. *J Thorac Cardiovasc Surg* 2011;141:1029–36.
- [39] Safi HJ, Estrera AL, Miller CC, Huynh TT, Porat EE, Azizzadeh A *et al.* Evolution of risk for neurologic deficit after descending and thoracoabdominal aortic repair. *Ann Thorac Surg* 2005;80:2173–9; discussion 9.
- [40] Kron IL. On 'onlay patch for complete intercostals artery preservation during thoracic and thoracoabdominal aortic aneurysm repair'. *J Card Surg* 2005;20:582.
- [41] Coselli JS, Conklin LD, LeMaire SA. Thoracoabdominal aortic aneurysm repair: review and update of current strategies. *Ann Thorac Surg* 2002;74:S1881–4; discussion S92–8.
- [42] Acher CW, Heisey DM. Regarding 'Importance of intercostal artery reattachment during thoracoabdominal aortic aneurysm repair'. *J Vasc Surg* 1998;28:570–1.
- [43] Acher C. It is not just assisted circulation, hypothermic arrest, or clamp and sew. *J Thorac Cardiovasc Surg* 2010;140:S136–41; discussion S42–6.
- [44] Svensson LG, Kouchoukos NT, Miller DC, Bavaria JE, Coselli JS, Curi MA *et al.* Expert consensus document on the treatment of descending thoracic aortic disease using endovascular stent-grafts. *Ann Thorac Surg* 2008;85:S1–41.
- [45] Bickerstaff LK, Pairolero PC, Hollier LH, Melton LJ, Van Peenen HJ, Cherry KJ *et al.* Thoracic aortic aneurysms: a population-based study. *Surgery* 1982;92:1103–8.
- [46] Griep RB, Ergin MA, Galla JD, Lansman SL, McCullough JN, Nguyen KH *et al.* Natural history of descending thoracic and thoracoabdominal aneurysms. *Ann Thorac Surg* 1999;67:1927–30; discussion 53–8.
- [47] Elefteriades JA. Natural history of thoracic aortic aneurysms: indications for surgery, and surgical versus nonsurgical risks. *Ann Thorac Surg* 2002;74:S1877–80; discussion S92–8.
- [48] Svensson LG. Natural history of aneurysms of the descending and thoracoabdominal aorta. *J Card Surg* 1997;12:279–84.
- [49] Gravereaux EC, Faries PL, Burks JA, Latessa V, Spielvogel D, Hollier LH *et al.* Risk of spinal cord ischemia after endograft repair of thoracic aortic aneurysms. *J Vasc Surg* 2001;34:997–1003.
- [50] Bavaria JE, Appoo JJ, Makaroun MS, Verter J, Yu ZF, Mitchell RS. Endovascular stent grafting versus open surgical repair of descending thoracic aortic aneurysms in low-risk patients: a multicenter comparative trial. *J Thorac Cardiovasc Surg* 2007;133:369–77.
- [51] Feezor RJ, Martin TD, Hess PJ Jr, Daniels MJ, Beaver TM, Klodell CT *et al.* Extent of aortic coverage and incidence of spinal cord ischemia after thoracic endovascular aneurysm repair. *Ann Thorac Surg* 2008;86:1809–14; discussion 14.
- [52] Stone DH, Brewster DC, Kwolek CJ, Lamuraglia GM, Conrad MF, Chung TK *et al.* Stent-graft versus open-surgical repair of the thoracic aorta: mid-term results. *J Vasc Surg* 2006;44:1188–97.
- [53] Zoli S, Roder F, Etz CD, Brenner RM, Bodian CA, Lin HM *et al.* Predicting the risk of paraplegia after thoracic an thoracoabdominal aneurysm repair. *Ann Thorac Surg* 2010;90:1237–44; discussion 45.
- [54] Schepens MA, Heijmen RH, Ranschaert W, Sonker U, Morshuis WJ. Thoracoabdominal aortic aneurysm repair: results of conventional open surgery. *Eur J Vasc Endovasc Surg* 2009;37:640–5.
- [55] Bischoff MS, Scheumann J, Brenner RM, Ladage D, Bodian CA, Kleinman G *et al.* Staged approach prevents spinal cord injury in hybrid surgical-endovascular thoracoabdominal aortic aneurysm repair: an experimental model. *Ann Thorac Surg* 2011;92:138–46.
- [56] Etz CD, Zoli S, Mueller CS, Bodian CA, Di Luozzo G, Lazala R *et al.* Staged repair significantly reduces paraplegia rate after extensive thoracoabdominal aortic aneurysm repair. *J Thorac Cardiovasc Surg* 2010;139:1464–72.
- [57] Zoli S, Etz CD, Roder F, Brenner RM, Bodian CA, Kleinman G *et al.* Experimental two-stage simulated repair of extensive thoracoabdominal aneurysms reduces paraplegia risk. *Ann Thorac Surg* 2010;90:722–9.
- [58] Strauch JT, Lauten A, Zhang N, Wahlers T, Griep RB. Anatomy of spinal cord blood supply in the pig. *Ann Thorac Surg* 2007;83:2130–4.
- [59] Adamkiewicz A. Die Blutgefäße des menschlichen Rückenmarks. *S B Heidelberg Akad Wiss* 1882;Theil I + II:101–30.
- [60] Lazorthes G, Gouaze A, Zadeh JO, Santini JJ, Lazorthes Y, Burdin P. Arterial vascularization of the spinal cord. *J Neurosurg* 1971;35:253–62.
- [61] Lazorthes G, Poulhes J, Bastide G, Roulleau J, Chancholle AR. [Arterial vascularization of the spine; anatomic research and applications in pathology of the spinal cord and aorta]. *Neurochirurgie* 1958;4:3–19.
- [62] Lazorthes G, Poulhes J, Bastide G, Roulleau J, Chancholle AR. [Research on the arterial vascularization of the medulla; applications to medullary pathology]. *Bull Acad Natl Med* 1957;141:464–77.
- [63] Heinemann MK, Brassel F, Herzog T, Dresler C, Becker H, Borst HG. The role of spinal angiography in operations on the thoracic aorta: myth or reality? *Ann Thorac Surg* 1998;65:346–51.
- [64] Kieffer E, Richard T, Chiras J, Godet G, Cormier E. Preoperative spinal cord arteriography in aneurysmal disease of the descending thoracic and thoracoabdominal aorta: preliminary results in 45 patients. *Ann Vasc Surg* 1989;3:34–46.
- [65] Williams GM, Roseborough GS, Webb TH, Perler BA, Krosnick T. Preoperative selective intercostal angiography in patients undergoing thoracoabdominal aneurysm repair. *J Vasc Surg* 2004;39:314–21.
- [66] Adams HD, Van Geertruyden HH. Neurologic complications of aortic surgery. *Ann Surg* 1956;144:574–610.
- [67] Svensson LG, Hess KR, Coselli JS, Safi HJ. Influence of segmental arteries, extent, and aortofemoral bypass on postoperative paraplegia after thoracoabdominal aortic operations. *J Vasc Surg* 1994;20:255–62.
- [68] Acher CW, Wynn MM, Mell MW, Tefera G, Hoch JR. A quantitative assessment of the impact of intercostal artery reimplantation on paralysis risk in thoracoabdominal aortic aneurysm repair. *Ann Surg* 2008;248:529–40.

- [69] Safi HJ, Miller CC III, Carr C, Iliopoulos DC, Dorsay DA, Baldwin JC. Importance of intercostal artery reattachment during thoracoabdominal aortic aneurysm repair. *J Vasc Surg* 1998;27:58–66; discussion 8.
- [70] Cambria RP, Davison JK, Carter C, Brewster DC, Chang Y, Clark KA *et al.* Epidural cooling for spinal cord protection during thoracoabdominal aneurysm repair: a five-year experience. *J Vasc Surg* 2000;31:1093–102.
- [71] Nojiri J, Matsumoto K, Kato A, Miho T, Furukawa K, Ohtsubo S *et al.* The Adamkiewicz artery: demonstration by intra-arterial computed tomographic angiography. *Eur J Cardiothorac Surg* 2007;31:249–55.
- [72] Bley TA, Duffek CC, Francois CJ, Schiebler ML, Acher CW, Mell M *et al.* Presurgical localization of the artery of Adamkiewicz with time-resolved 3.0-T MR angiography. *Radiology* 2010;255:873–81.
- [73] Nijenhuis RJ, Mull M, Wilmink JT, Thron AK, Backes WH. MR angiography of the great anterior radiculomedullary artery (Adamkiewicz artery) validated by digital subtraction angiography. *AJNR Am J Neuroradiol* 2006;27:1565–72.
- [74] Kawaharada N, Morishita K, Fukada J, Yamada A, Muraki S, Hyodoh H *et al.* Thoracoabdominal or descending aortic aneurysm repair after preoperative demonstration of the Adamkiewicz artery by magnetic resonance angiography. *Eur J Cardiothorac Surg* 2002;21:970–4.
- [75] Nijenhuis RJ, Leiner T, Cornips EM, Wilmink JT, Jacobs MJ, van Engelshoven JM *et al.* Spinal cord feeding arteries at MR angiography for thoracoscopic spinal surgery: feasibility study and implications for surgical approach. *Radiology* 2004;233:541–7.
- [76] Etz CD, Zoli S, Bischoff MS, Bodian C, Di Luozzo G, Griep RB. Measuring the collateral network pressure to minimize paraplegia risk in thoracoabdominal aneurysm resection. *J Thorac Cardiovasc Surg* 2010;140: S125–30; discussion S42–6.
- [77] Etz CD, Di Luozzo G, Zoli S, Lazala R, Plestis KA, Bodian CA *et al.* Direct spinal cord perfusion pressure monitoring in extensive distal aortic aneurysm repair. *Ann Thorac Surg* 2009;87:1764–73; discussion 73–4.
- [78] Etz CD, Di Luozzo G, Bello R, Luehr M, Khan MZ, Bodian CA *et al.* Pulmonary complications after descending thoracic and thoracoabdominal aortic aneurysm repair: predictors, prevention, and treatment. *Ann Thorac Surg* 2007;83:S870–6; discussion S90–2.
- [79] Kamiya H, Hagl C, Kropivnitskaya I, Böthig D, Kallenbach K, Khaladj N *et al.* The safety of moderate hypothermic lower body circulatory arrest with selective cerebral perfusion: a propensity score analysis. *J Thorac Cardiovasc Surg* 2007;133:501–9.
- [80] Etz CD, Luehr M, Kari FA, Lin HM, Kleinman G, Zoli S *et al.* Selective cerebral perfusion at 28 degrees C—is the spinal cord safe? *Eur J Cardiothorac Surg* 2009;36:946–55.
- [81] Kouchoukos NT, Rokkas CK. Hypothermic cardiopulmonary bypass for spinal cord protection: rationale and clinical results. *Ann Thorac Surg* 1999;67:1940–2; discussion 53–8.
- [82] Rokkas CK, Kouchoukos NT. Profound hypothermia for spinal cord protection in operations on the descending thoracic and thoracoabdominal aorta. *Semin Thorac Cardiovasc Surg* 1998;10:57–60.
- [83] Kouchoukos NT, Wareing TH, Izumoto H, Klausling W, Abboud N. Elective hypothermic cardiopulmonary bypass and circulatory arrest for spinal cord protection during operations on the thoracoabdominal aorta. *J Thorac Cardiovasc Surg* 1990;99:659–64.
- [84] Weigang E, Parker JATC, Czerny M, Lonn L, Bonser RS, Carrel TP *et al.* Should intentional endovascular stent graft coverage of the left subclavian artery be preceded by prophylactic revascularisation? *Eur J Cardiothorac Surg* 2011;40:858–68.
- [85] Patterson BO, Holt PJ, Nienaber C, Fairman RM, Heijmen RH, Thompson MM. Management of the left subclavian artery and neurologic complications after thoracic endovascular aortic repair. *J Vasc Surg* 2014;60: 1491–8.
- [86] Etz CD, Luehr M, von Aspern KV, Gudehus S, Luehr M, Girrbach FF *et al.* Near-infrared spectroscopy monitoring of the collateral network prior to, during, and after thoracoabdominal aortic repair: a pilot study. *Eur J Vasc Endovasc Surg* 2013;46:651–6.
- [87] Greiner A, Mess WH, Schmidli J, Debus ES, Grommes J, Dick F *et al.* Cyber medicine enables remote neuromonitoring during aortic surgery. *J Vasc Surg* 2012;55:1227–32.
- [88] Czerny M, Eggebrecht H, Sodeck G, Verzini F, Cao P, Maritati G *et al.* Mechanisms of symptomatic spinal cord ischemia after TEVAR: insights from the European Registry of Endovascular Aortic Repair Complications (EuREC). *J Endovasc Ther* 2012;19:37–43.
- [89] Weigang E, Hartert M, Sircar R, von Samson P, Siegenthaler M, Luehr M *et al.* Neurophysiological monitoring during thoracoabdominal endovascular stent graft implantation. *Eur J Cardiothorac Surg* 2006;29:392–6.
- [90] Luehr M, Salameh A, Haunschmid J, Hoyer A, Girnach FF, von Aspern K *et al.* Minimally invasive segmental artery coil embolization for preconditioning of the spinal cord collateral network before one-stage descending and thoracoabdominal aneurysm repair. *Innovations (Phila)* 2014;9: 60–5.
- [91] van Dongen EP, Schepens MA, Morshuis WJ, ter Beek HT, Aarts LP, de Boer A *et al.* Thoracic and thoracoabdominal aortic aneurysm repair: use of evoked potential monitoring in 118 patients. *J Vasc Surg* 2001;34: 1035–40.
- [92] Coselli JS, LeMaire SA, Miller CC III, Schmittling ZC, Köksoy C, Pagan J *et al.* Mortality and paraplegia after thoracoabdominal aortic aneurysm repair: a risk factor analysis. *Ann Thorac Surg* 2000;69:409–14.
- [93] Ross SD, Kron IL, Parrino PE, Shockey KS, Kern JA, Tribble CG. Preservation of intercostal arteries during thoracoabdominal aortic aneurysm surgery: a retrospective study. *J Thorac Cardiovasc Surg* 1999; 118:17–25.
- [94] Mell MW, Wynn MM, Reeder SB, Tefera G, Hoch JR, Acher CW. A new intercostal artery management strategy for thoracoabdominal aortic aneurysm repair. *J Surg Res* 2009;154:99–104.
- [95] Quinones-Baldrich WJ. Descending thoracic and thoracoabdominal aortic aneurysm repair: 15-year results using a uniform approach. *Ann Vasc Surg* 2004;18:335–42.
- [96] Woo EY, McGarvey M, Jackson BM, Bavaria JE, Fairman RM, Pochettino A. Spinal cord ischemia may be reduced via a novel technique of intercostal artery revascularization during open thoracoabdominal aneurysm repair. *J Vasc Surg* 2007;46:421–6.
- [97] Acher CW, Wynn MM, Hoch JR, Popic P, Archibald J, Turnipseed WD. Combined use of cerebral spinal fluid drainage and naloxone reduces the risk of paraplegia in thoracoabdominal aneurysm repair. *J Vasc Surg* 1994;19:236–46; discussion 47–8.
- [98] Jacobs MJ, Meylaerts SA, de Haan P, de Mol BA, Kalkman CJ. Assessment of spinal cord ischemia by means of evoked potential monitoring during thoracoabdominal aortic surgery. *Semin Vasc Surg* 2000;13:299–307.
- [99] Griep RB, Ergin MA, Galla JD, Lansman S, Khan N, Quintana C *et al.* Looking for the artery of Adamkiewicz: a quest to minimize paraplegia after operations for aneurysms of the descending thoracic and thoracoabdominal aorta. *J Thorac Cardiovasc Surg* 1996;112:1202–13; discussion 13–5.
- [100] Ohtsubo S, Itoh T, Okazaki Y, Matsumoto K, Kato A. Selective perfusion of preoperatively identified artery of Adamkiewicz during repair of thoracoabdominal aortic aneurysm. *J Thorac Cardiovasc Surg* 2004;127: 272–4.
- [101] Furukawa K, Kamohara K, Nojiri J, Egashira Y, Okazaki Y, Kudo S *et al.* Operative strategy for descending and thoracoabdominal aneurysm repair with preoperative demonstration of the Adamkiewicz artery. *Ann Thorac Surg* 2010;90:1840–6.